



โรงพยาบาลสมเด็จพระยุพราชนครไทย

เลขที่ 111 หมู่ 7 ถนนอุดรดำริห์ ตำบลนครไทย อำเภอ นครไทย
จังหวัดพิษณุโลก รหัสไปรษณีย์ 65120

HN : 52004548

Name : น.ส.เม็ก บุญกิจ

Gender : หญิง

Age : 45 ปี

Operation Date : 03-05-2568 (13:34:47)

โครงการคัดกรองมะเร็งลำไส้ (Colonoscopy Screening)

Screening Report (Colonoscopy)

ENDOSCOPIST

นพ.กานต์ เรืองวิรุณ

ASSISTANTS

N/A

ATTENDENT

PATIENT IN: 13:34:47

OPERATION TIME : 13:34:47 - 13:52:27 (17
Minutes)

WITHDRAWAL TIME :

INSERTION TIME :

PLACE : Station 1

ENDOSCOPE USED : medica SN 00000 [medica]

BRIEF HISTORY : fit test positive

INDICATION : CRC screening

Fit Positive

ANESTHESIA : IV sedation

MEDICATION : Dormicum
Fentanyl

PRE-DIAGNOSTIC : LGIH

BOWEL PREPARATION : Good

TECHNIQUE : None

FINDINGS:

Anal canal:	Normal
Rectum:	Normal
Sigmoid Colon:	Normal
Descending Colon:	Normal
Splenic flexure:	Normal
Transverse Colon:	Normal
Hepatic flexure:	Normal
Ascending Colon:	Normal
Appendiceal Orifice:	Normal
Cecum:	Normal
Terminal ileum:	N/A

POST-DIAGNOSTIC

Normal Colonoscopy

PROCEDURE

4523 Colonoscopy

COMPLICATION : No Immediate Complication

ESTIMATED BLOOD LOSS : N/A

BLOOD TRANSFUSION : N/A

PLAN : N/A



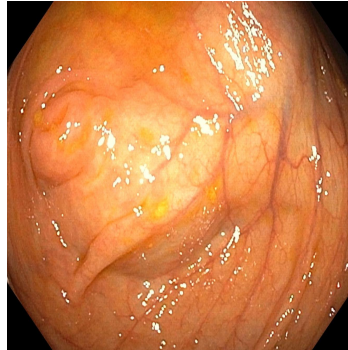

[1]Appendiceal Orifice



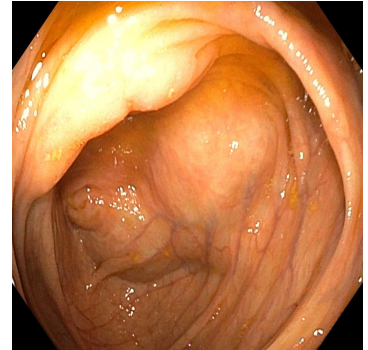

[2]Cecum



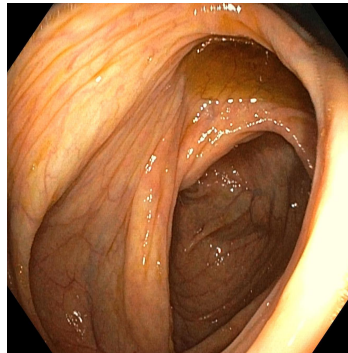

[3]Ascending Colon



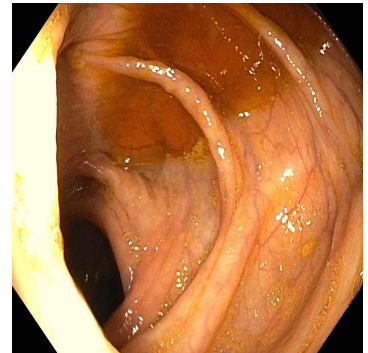

[4]Ascending Colon



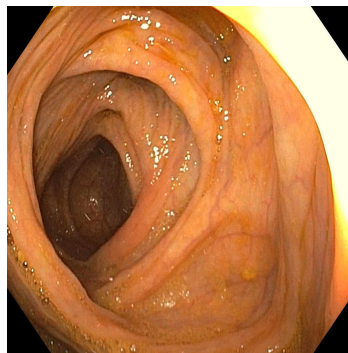

[5]Ascending Colon



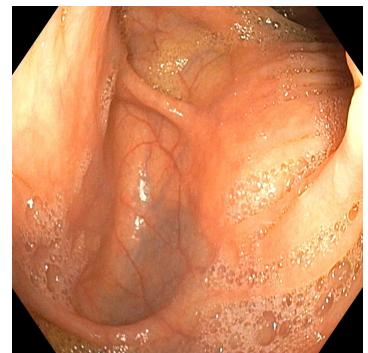

[6]Hepatic flexure



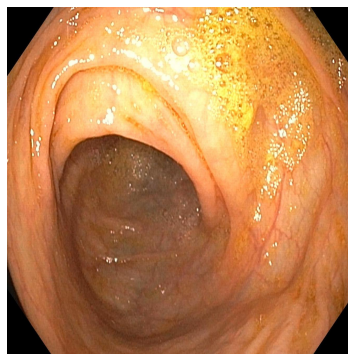

[7]Hepatic flexure



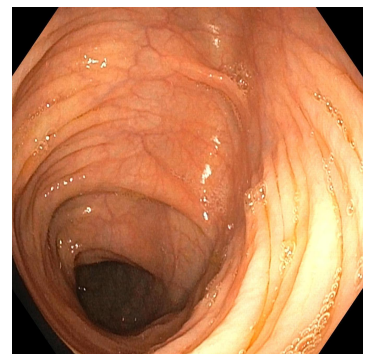

[8]Transverse Colon

Signature

นพ.กานต์ เรืองวิรุณ

Reported by EndoCAPTURE



โรงพยาบาลสมเด็จพระยุพราชนครไทย

เลขที่ 111 หมู่ 7 ถนนอุดรดำริห์ ตำบลนครไทย อำเภอ นครไทย
จังหวัดพิษณุโลก รหัสไปรษณีย์ 65120

HN : 52004548

Name : น.ส.แม็ก บุญกิจ

Gender : หญิง

Age : 45 ปี

Operation Date : 03-05-2568 (13:34:47)

โครงการคัดกรองมะเร็งลำไส้ (Colonoscopy Screening)
Screening Report (Colonoscopy)



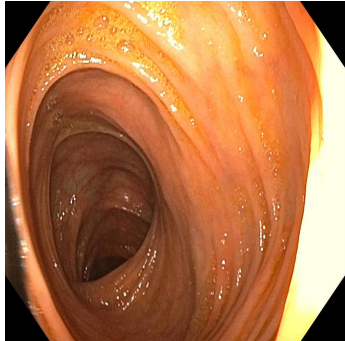

[9] Transverse Colon



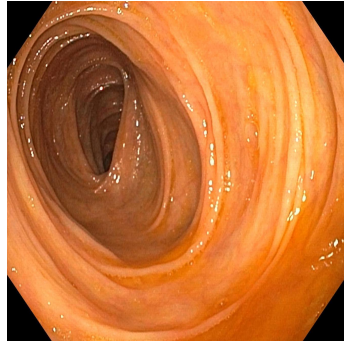

[10] Transverse Colon



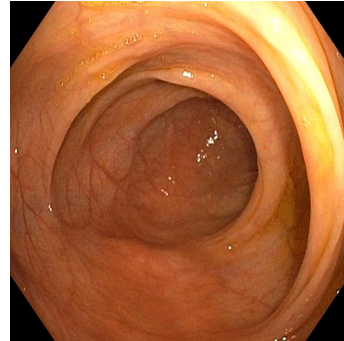

[11] Transverse Colon



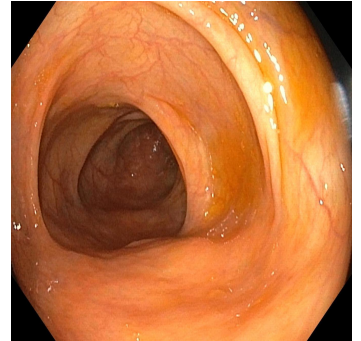

[12] Transverse Colon



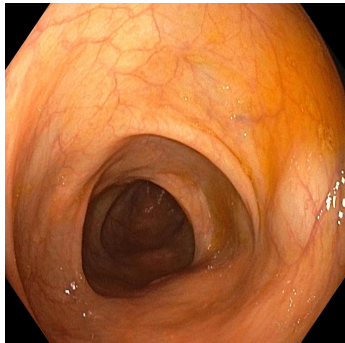

[13] Transverse Colon



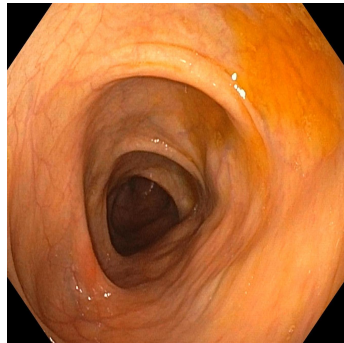

[14]



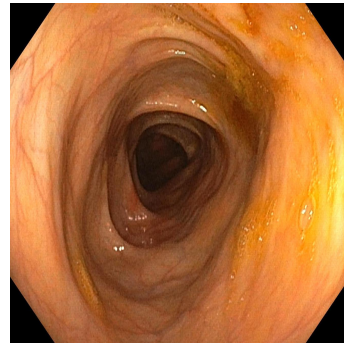

[15] Transverse Colon



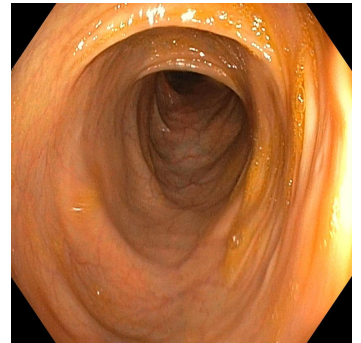

[16]



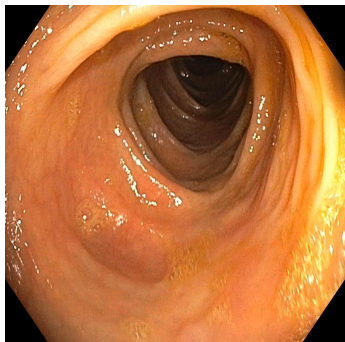

[17] Transverse Colon



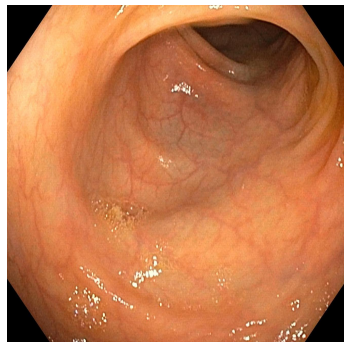

[18] Splenic flexure



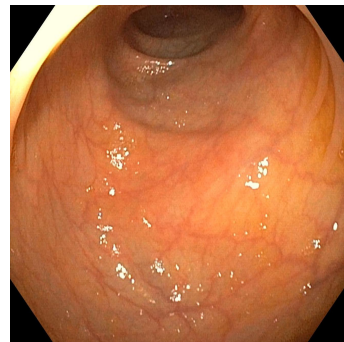

[19] Splenic flexure



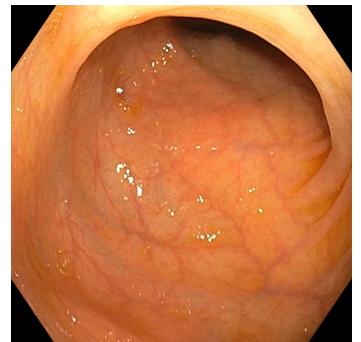

[20] Descending Colon



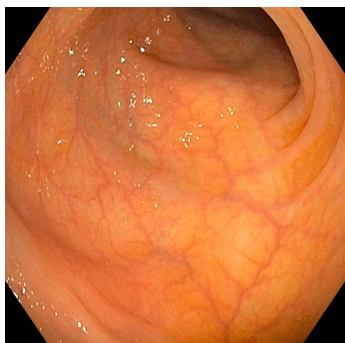

[21] Descending Colon



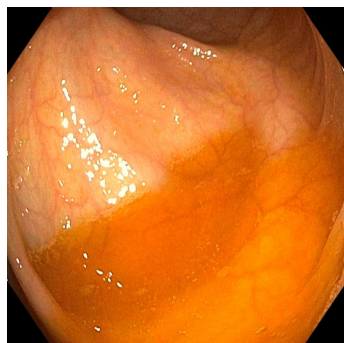

[22] Descending Colon



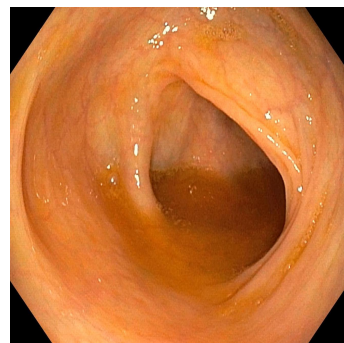

[23] Descending Colon



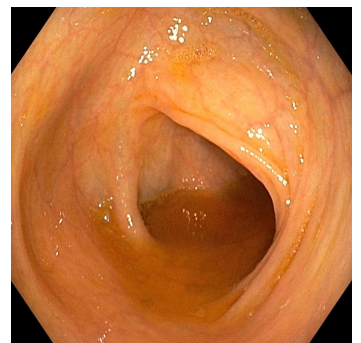

[24] Descending Colon

Signature

พ.ว.กานต์ เรืองวิรุณ

Reported by EndoCAPTURE



โรงพยาบาลสมเด็จพระยุพราชนครไทย

เลขที่ 111 หมู่ 7 ถนนอุดรดำริห์ ตำบลนครไทย อำเภอ นครไทย
จังหวัดพิษณุโลก รหัสไปรษณีย์ 65120

HN : 52004548

Name : น.ส.แม็ก บุญกิจ

Gender : หญิง

Age : 45 ปี

Operation Date : 03-05-2568 (13:34:47)

โครงการคัดกรองมะเร็งลำไส้ (Colonoscopy Screening)
Screening Report (Colonoscopy)



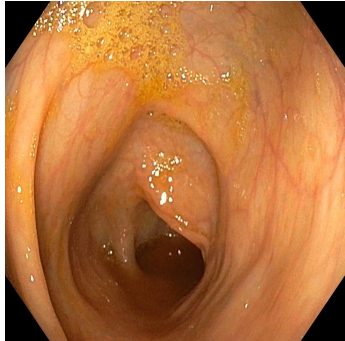

[25] Descending Colon



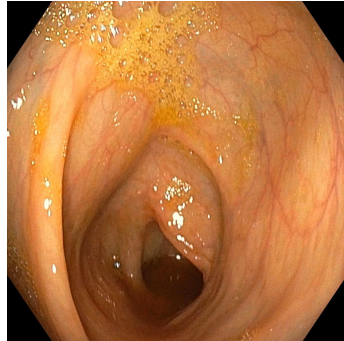

[26] Descending Colon



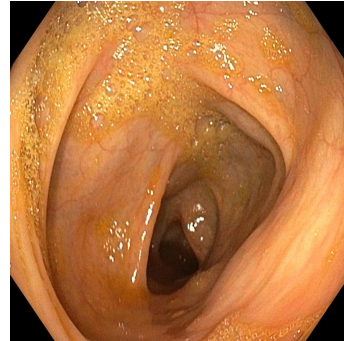

[27] Descending Colon



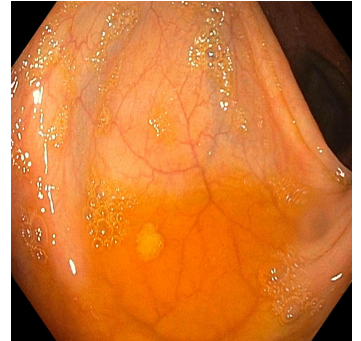

[28] Sigmoid Colon



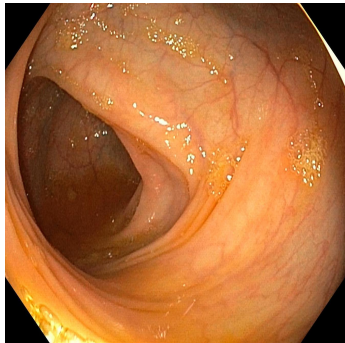

[29] Sigmoid Colon



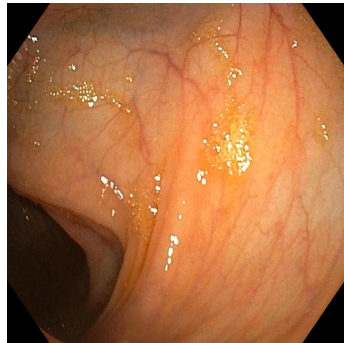

[30] Sigmoid Colon



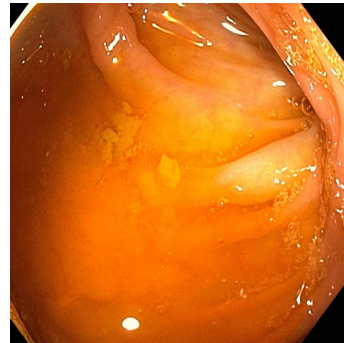

[31] Sigmoid Colon



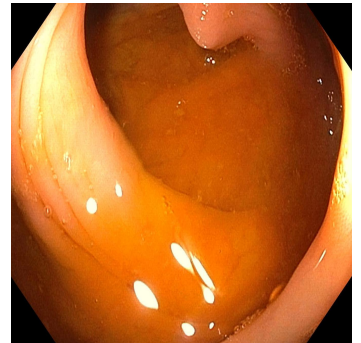

[32] Sigmoid Colon



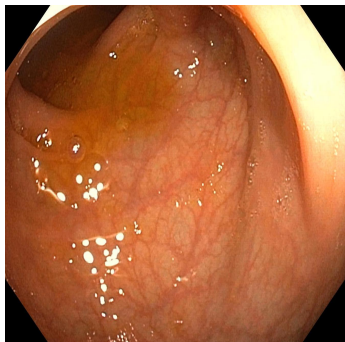

[33] Rectum



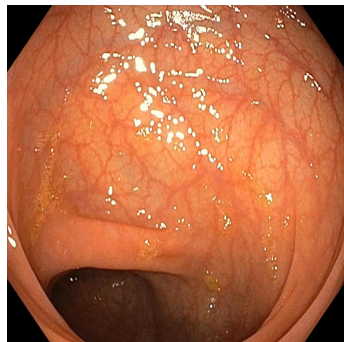

[34] Rectum



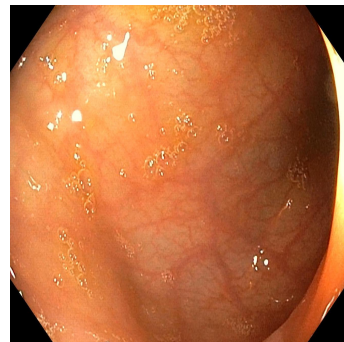

[35] Rectum



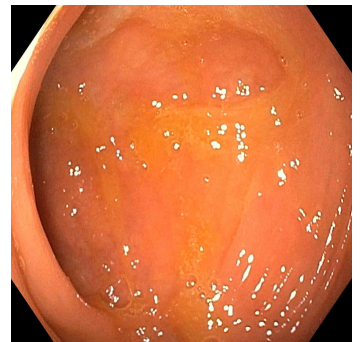

[36] Rectum



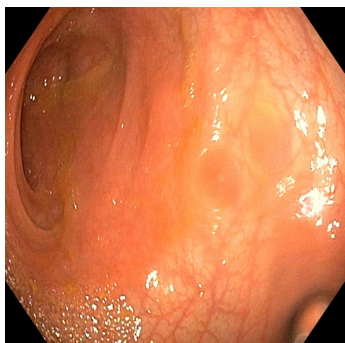

[37] Rectum



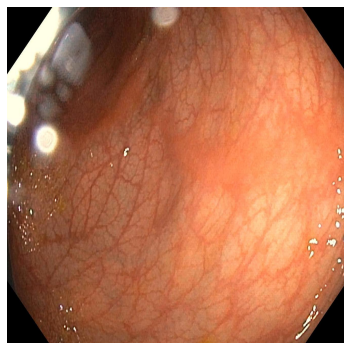

[38] Rectum



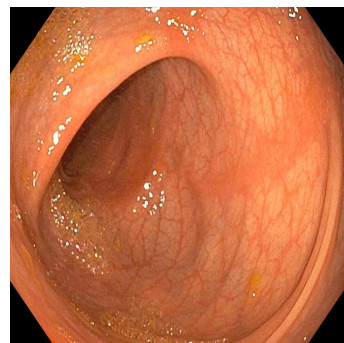

[39] Anal canal



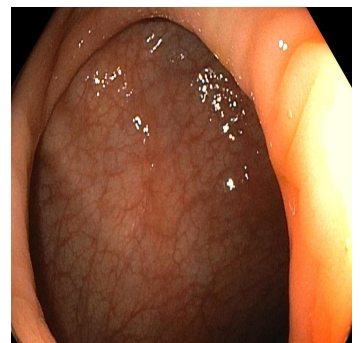

[40] Anal canal

Signature

พ.ว.กานต์ เรืองวงศ์กร

Reported by EndoCAPTURE