



โรงพยาบาลสมเด็จพระยุพราชนครไทย

เลขที่ 111 หมู่ 7 ถนนอุดรดำริห์ ตำบลนครไทย อำเภอ นครไทย
จังหวัดพิษณุโลก รหัสไปรษณีย์ 65120

HN : 55007017

Name : นายสุรัตน์ บุญประสพ

Gender : ชาย

Age : 60 ปี

Operation Date : 03-05-2568 (14:55:52)

โครงการคัดกรองมะเร็งลำไส้ (Colonoscopy Screening)

Screening Report (Colonoscopy)

ENDOSCOPIST

น.พ.ภูวพิศ พิศฤกษ์กุล

ASSISTANTS

N/A

ATTENDENT

PATIENT IN: 14:55:52

OPERATION TIME : 14:55:52 - 15:17:53 (22
Minutes)

WITHDRAWAL TIME :

INSERTION TIME :

PLACE : screening

ENDOSCOPE USED : medica SN 00000 [medica]

BRIEF HISTORY : Positive FIT

INDICATION : Fit Positive

ANESTHESIA : IV sedation

MEDICATION : N/A

PRE-DIAGNOSTIC :

BOWEL PREPARATION : Fair

TECHNIQUE : None

FINDINGS:

Anal canal:

Internal hemorrhoids

Rectum:

Normal

Sigmoid Colon:

There was a 15mm
pedunculated polyp.

Descending Colon:

Normal

Splenic flexure:

Normal

Transverse Colon:

Normal

Hepatic flexure:

Normal

Ascending Colon:

Normal

Appendiceal Orifice:

Normal

Cecum:

Few diverticuli without
sign of inflammation.

Terminal ileum:

Normal

POST-DIAGNOSTIC

K635 Colonic polyp

K573 Diverticulitis/Diverticulosis/Diverticulum

I842 Internal hemorrhoids without
complication

PROCEDURE

4523 Colonoscopy

4542 Polypectomy

Hemoclip 2 pcs. Two hemoclips were applied to
the stalk of the polyp and hot snare
polypectomy was performed.

COMPLICATION : None Complication

ESTIMATED BLOOD LOSS : N/A

BLOOD TRANSFUSION : N/A

PLAN : N/A



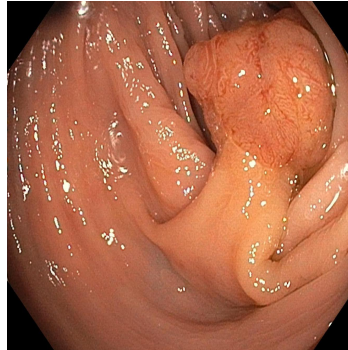

[1]



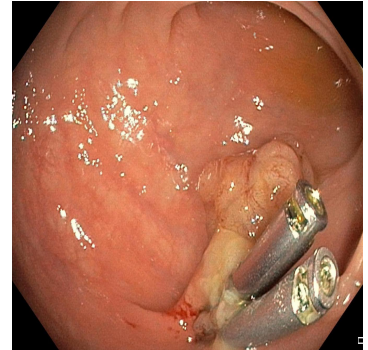

[2]



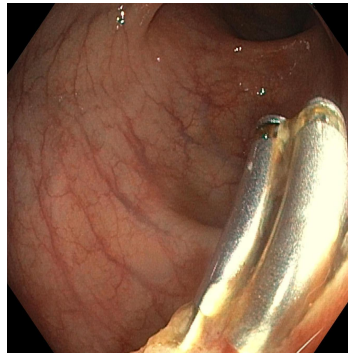

[3]



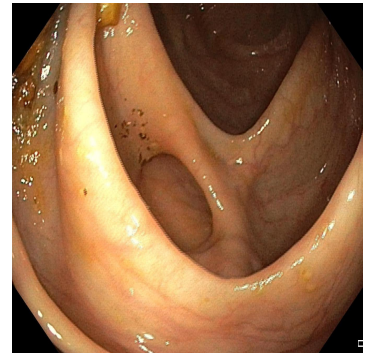

[4]



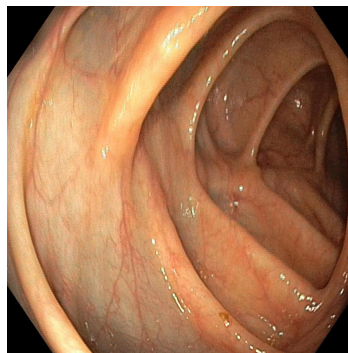

[5]



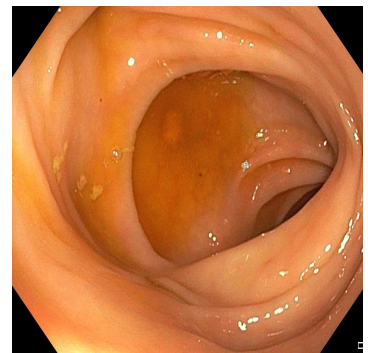

[6]



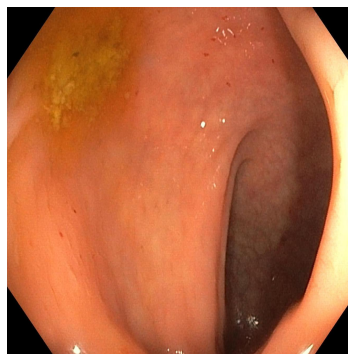

[7]



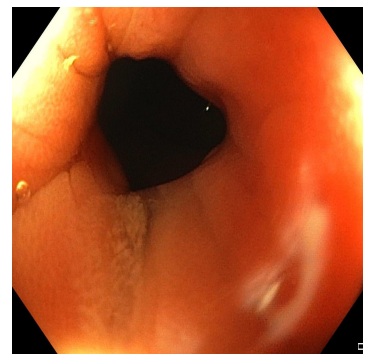

[8]

Signature

น.พ.ภูวพิศ พิศฤกษ์กุล

Reported by EndoCAPTURE