



โรงพยาบาลสมเด็จพระยุพราชนครไทย

เลขที่ 111 หมู่ 7 ถนนอุดรดำริห์ ตำบลนครไทย อำเภอ นครไทย
จังหวัดพิษณุโลก รหัสไปรษณีย์ 65120

HN : 56003261

Name : นายสมพงษ์ พองอุไร

Gender : ชาย

Age : 65 ปี

Operation Date : 03-05-2568 (07:55:59)

โครงการคัดกรองมะเร็งลำไส้ (Colonoscopy Screening)

Screening Report (Colonoscopy)

ENDOSCOPIST

น.พ.ภูวพิศ พิศุกรฤา

ASSISTANTS

N/A

ATTENDENT

PATIENT IN: 07:55:59

OPERATION TIME : 07:55:59 - 08:22:00 (26
Minutes)

WITHDRAWAL TIME : 08:05:00 - 08:22:00 (17
Minutes)

INSERTION TIME : 07:55:59 - 08:05:00 (9 Minutes
)

PLACE :

ENDOSCOPE USED : medica SN 00000 [medica]

BRIEF HISTORY : CRC screening

INDICATION : CRC screening
Fit Positive

ANESTHESIA : IV sedation

MEDICATION : N/A

PRE-DIAGNOSTIC : Poitive FOT

BOWEL PREPARATION : Good

TECHNIQUE : None

FINDINGS:

Anal canal:	Normal
Rectum:	Normal
Sigmoid Colon:	Normal
Descending Colon:	Normal
Splenic flexure:	Normal
Transverse Colon:	Normal
Hepatic flexure:	Normal
Ascending Colon:	Normal
Appendiceal Orifice:	Normal
Cecum:	Normal
Terminal ileum:	Normal

POST-DIAGNOSTIC

Normal Colonoscopy

PROCEDURE

4523 Colonoscopy

COMPLICATION : None Complication

ESTIMATED BLOOD LOSS : N/A

BLOOD TRANSFUSION : N/A

PLAN : N/A



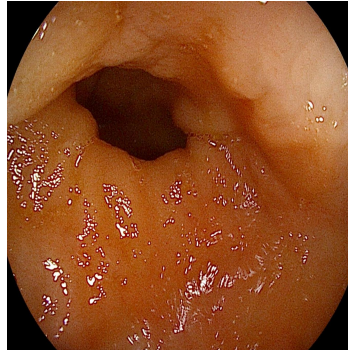

[1]Cecum



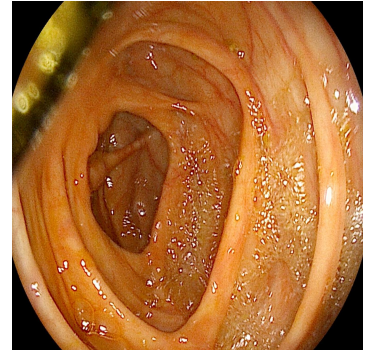

[2]Ascending Colon



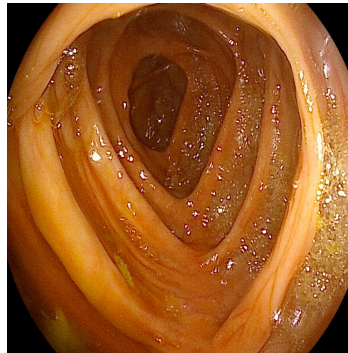

[3]Ascending Colon



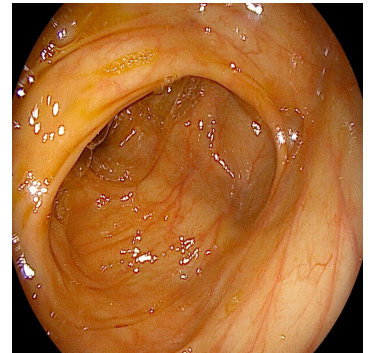

[4]



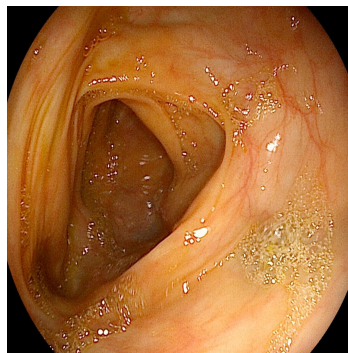

[5]



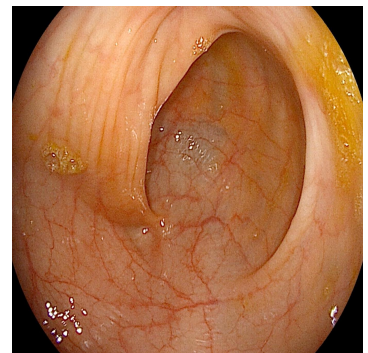

[6]



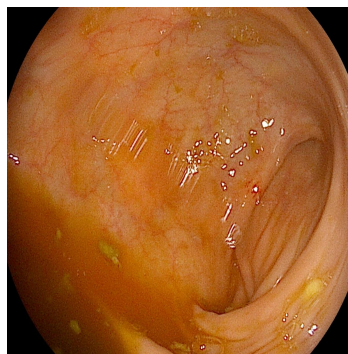

[7]



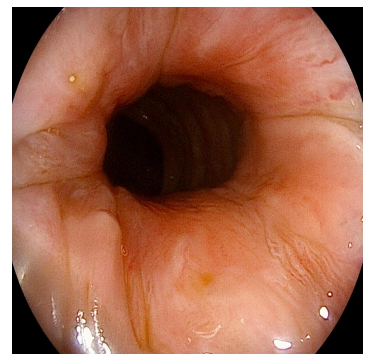

[8]

Signature

น.พ.ภูวพิศ พิศุกรฤา

Reported by EndoCAPTURE