



โรงพยาบาลสมเด็จพระยุพราชนครไทย

เลขที่ 111 หมู่ 7 ถนนอุดรดำริห์ ตำบลนครไทย อำเภอนครไทย จังหวัดพิษณุโลก รหัสไปรษณีย์ 65120

HN : 57004406

Name : นายอำนาจ ต่ายรอด

Gender : ชาย

Age : 56 ปี

Operation Date : 03-05-2568 (14:15:11)

โครงการคัดกรองมะเร็งลำไส้ (Colonoscopy Screening)

Screening Report (Colonoscopy)

ENDOSCOPIST

น.พ.ภูวพิศ พิศุกรกุล

ASSISTANTS

N/A

ATTENDENT

PATIENT IN: 14:15:11

OPERATION TIME : 14:15:11 - 14:29:43 (14 Minutes)

WITHDRAWAL TIME :

INSERTION TIME :

PLACE : screening

ENDOSCOPE USED : medica SN 00000 [medica]

BRIEF HISTORY : Positive FIT

INDICATION : Fit Positive

ANESTHESIA : N/A

MEDICATION : N/A

PRE-DIAGNOSTIC :

BOWEL PREPARATION : Good

TECHNIQUE : None

FINDINGS:

Anal canal: Normal

Rectum: Normal

Sigmoid Colon: Normal

Descending Colon: There was a 3mm sessile polyp.

Splenic flexure: Normal

Transverse Colon: Normal

Hepatic flexure: Normal

Ascending Colon: Normal

Appendiceal Orifice: Normal

Cecum: Normal

Terminal ileum: Normal

POST-DIAGNOSTIC

K635 Colonic polyp

PROCEDURE

4523 Colonoscopy

4542 Polypectomy

Polypectomy by biopsy forceps

COMPLICATION : None Complication

ESTIMATED BLOOD LOSS : N/A

BLOOD TRANSFUSION : N/A

PLAN : N/A

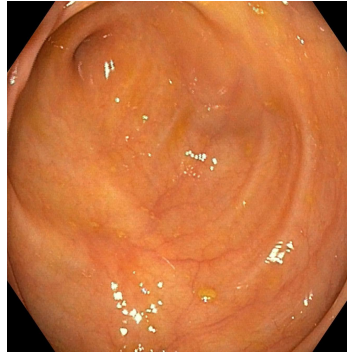

[1]Cecum

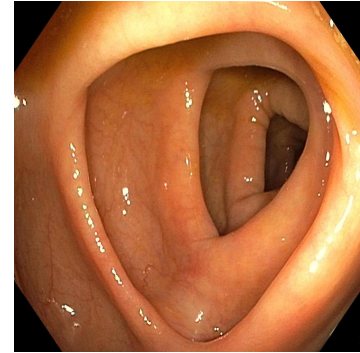

[2]Ascending Colon

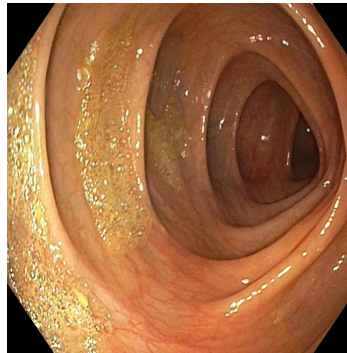

[3]Transverse Colon

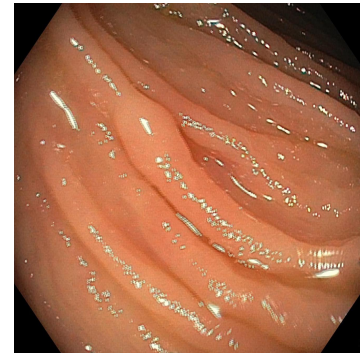

[4]Polyp at descending colon

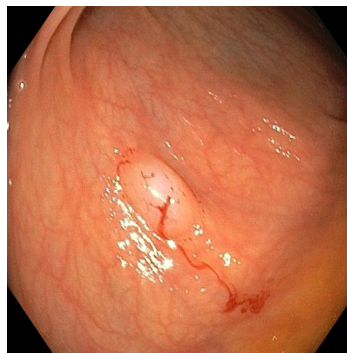

[5]Descending colon S/P polypectomy

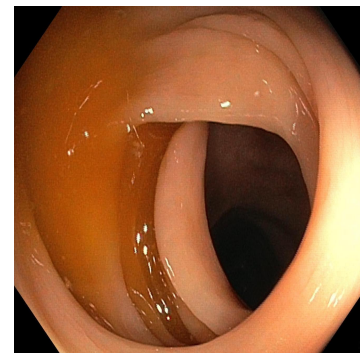

[6]Sigmoid Colon

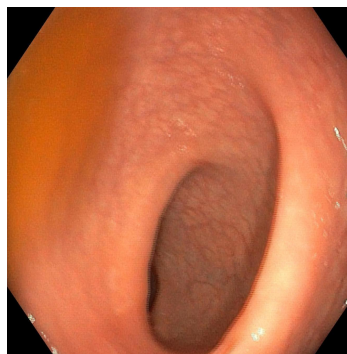

[7]Rectum

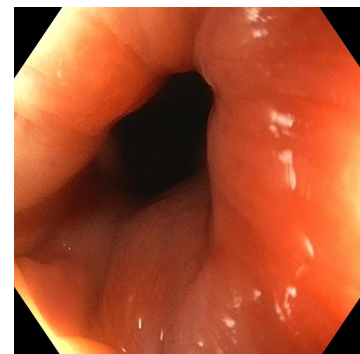

[8]Anal canal

Signature

น.พ.ภูวพิศ พิศุกรกุล

Reported by EndoCAPTURE