



โรงพยาบาลสมเด็จพระยุพราชนครไทย

เลขที่ 111 หมู่ 7 ถนนอุดรดำริห์ ตำบลนครไทย อำเภอ นครไทย
จังหวัดพิษณุโลก รหัสไปรษณีย์ 65120

HN : 64007085

Name : นายบุญทอง มาฉิม

Gender : ชาย

Age : 66 ปี

Operation Date : 03-05-2568 (14:31:39)

โครงการคัดกรองมะเร็งลำไส้ (Colonoscopy Screening)

Screening Report (Colonoscopy)

ENDOSCOPIST

ASSISTANTS

ATTENDENT

นพ.พิเชษฐ วัฒนไพโรจน์รัตน์ N/A

PATIENT IN: 14:31:39

OPERATION TIME : 14:31:39 - 15:22:23 (50
Minutes)

WITHDRAWAL TIME :

INSERTION TIME :

PLACE : Station02

ENDOSCOPE USED : medica SN 00000 [medica]

BRIEF HISTORY :

INDICATION : Fit Positive

ANESTHESIA : N/A

MEDICATION : N/A

BOWEL PREPARATION : Excellent Polyethylene
glycol

TECHNIQUE : None

FINDINGS:

Anal canal: Normal

Rectum: Normal

Sigmoid Colon: Normal

Descending Colon: Normal

Splenic flexure: Normal

Transverse Colon: Normal

Hepatic flexure: Normal

Ascending Colon: 4 pedunculated polyps at
ascending colon, largest
size 2cm

Appendiceal Orifice: Normal

Cecum: Normal

Terminal ileum: -

POST-DIAGNOSTIC

K635 Colonic polyp

PROCEDURE

4523 Colonoscopy

4542 Polypectomy

Hemoclip 2 pcs. Banding ligation 1 pcs. After
polypectomy of the largest lesion, Active
pulsatile bleeding was observe, 2 hemoclips
were applied, but still continuous bleeding,
then Endoloop was applied beneath hemoclips

COMPLICATION : Bleeding

ESTIMATED BLOOD LOSS : N/A

BLOOD TRANSFUSION : N/A

PLAN : N/A



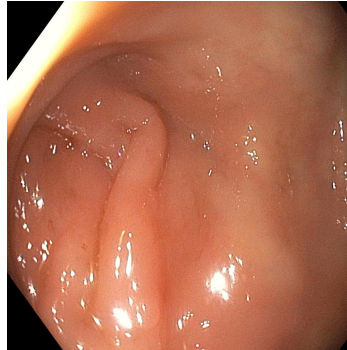

[1]Cecum



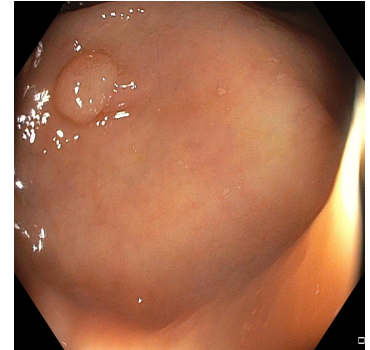

[2]Ascending Colon



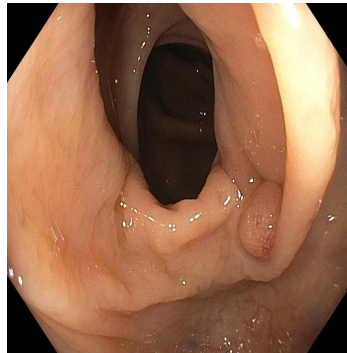

[3]Ascending Colon



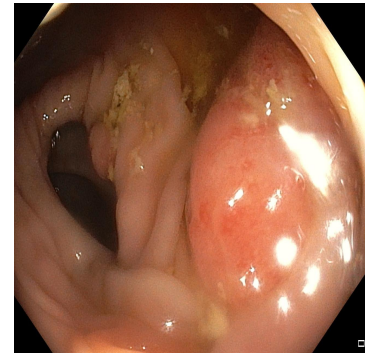

[4]Ascending Colon



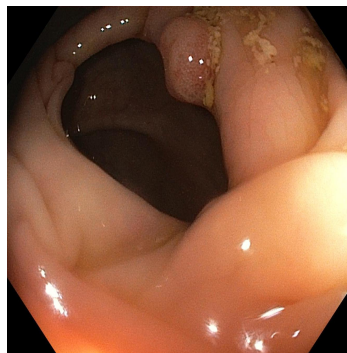

[5]Ascending Colon



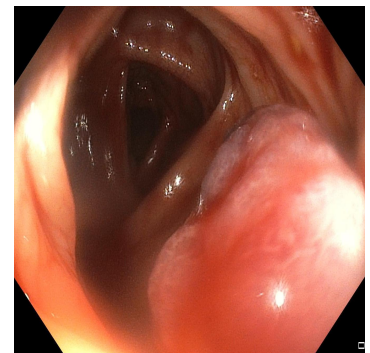

[6]Transverse Colon



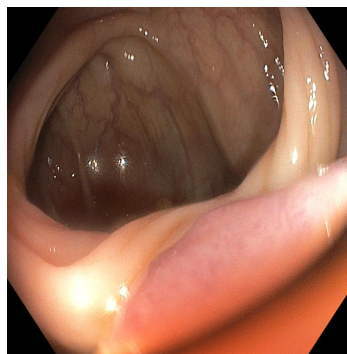

[7]Descending Colon



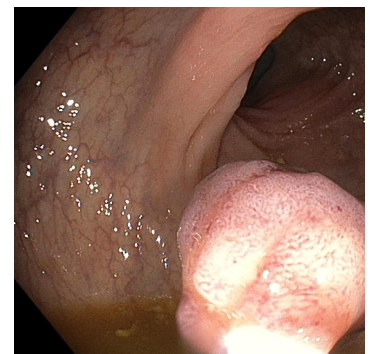

[8]Rectum

Signature

นพ.พิเชษฐ วัฒนไพโรจน์รัตน์

Reported by EndoCAPTURE