



โรงพยาบาลสมเด็จพระยุพราชนครไทย

เลขที่ 111 หมู่ 7 ถนนอุดรดำริห์ ตำบลนครไทย อำเภอ นครไทย
จังหวัดพิษณุโลก รหัสไปรษณีย์ 65120

HN : 65001399

Name : นายมานะ บุญครอง

Gender : ชาย

Age : 50 ปี

Operation Date : 03-05-2568 (11:51:58)

โครงการคัดกรองมะเร็งลำไส้ (Colonoscopy Screening)

Screening Report (Colonoscopy)

ENDOSCOPIST

พญ.ณิชา ธีราทร

ASSISTANTS

คุณขวัญฤทัย

ATTENDENT

PATIENT IN: 11:51:58

OPERATION TIME : 11:51:58 - 12:03:08 (11 Minutes)

WITHDRAWAL TIME : 11:53:28 - 12:03:08 (9 Minutes)

INSERTION TIME : 11:51:58 - 11:53:28 (1 Minutes)

PLACE : Station 1

ENDOSCOPE USED : medica SN 00000 [medica]

BRIEF HISTORY : Positive FIT

INDICATION : Fit Positive

ANESTHESIA : IV sedation
by anesthesiologist

MEDICATION : N/A

PRE-DIAGNOSTIC : Positive FIT

BOWEL PREPARATION : Good PEG

TECHNIQUE : None

FINDINGS:

Anal canal:

Small internal and external hemorrhoids without bleeding were seen.

Rectum:

Normal

Sigmoid Colon:

A few diverticula without bleeding were seen.

Descending Colon:

Normal

Splenic flexure:

Normal

Transverse Colon:

Normal

Hepatic flexure:

Normal

Ascending Colon:

Normal

Appendiceal Orifice:

Normal

Cecum:

Normal

Terminal ileum:

Normal

POST-DIAGNOSTIC

Sigmoid diverticulosis

I842 Internal hemorrhoids without complication

I841 External hemorrhoids without complication

PROCEDURE

4523 Colonoscopy

COMPLICATION : No Immediate Complication

ESTIMATED BLOOD LOSS : N/A

BLOOD TRANSFUSION : N/A

PLAN : N/A



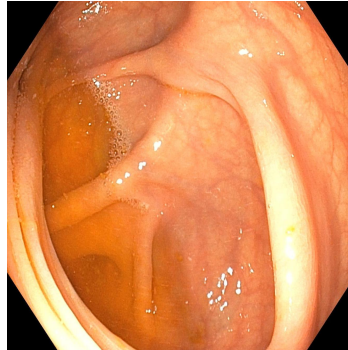

[1]



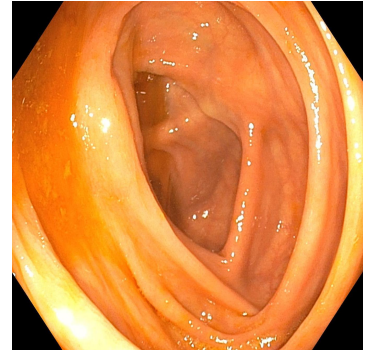

[2]



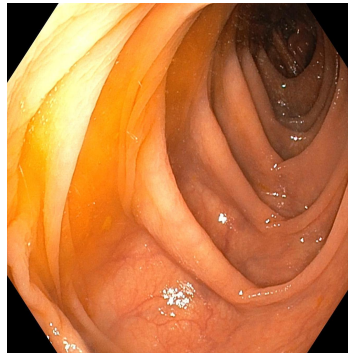

[3]



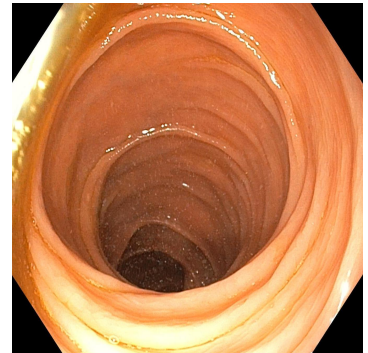

[4]



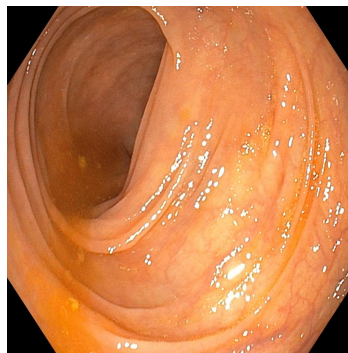

[5]



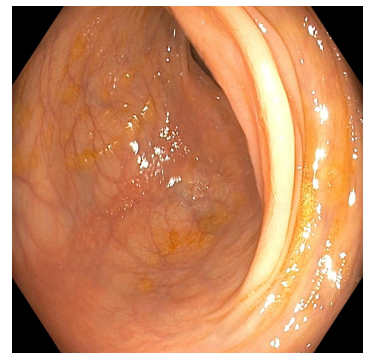

[6]



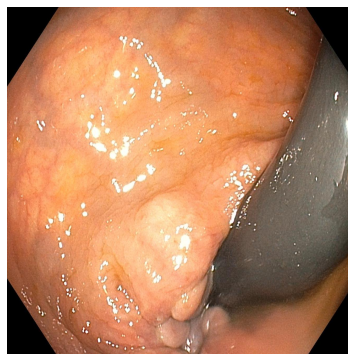

[7]



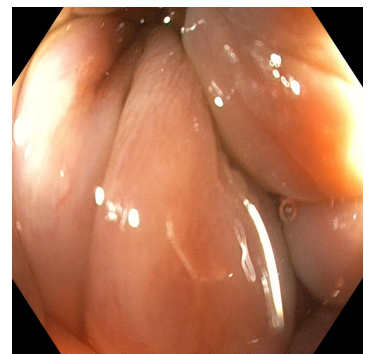

[8]

Signature _____ พญ.ณิชา ธีราทร

Reported by EndoCAPTURE