



โรงพยาบาลสมเด็จพระยุพราชนครไทย

เลขที่ 111 หมู่ 7 ถนนอุดรดำริห์ ตำบลนครไทย อำเภอ นครไทย
จังหวัดพิษณุโลก รหัสไปรษณีย์ 65120

HN : 65005058

Name : นางอภิลักษณ์ คณะสุต

Gender : หญิง

Age : 58 ปี

Operation Date : 03-05-2568 (10:29:22)

โครงการคัดกรองมะเร็งลำไส้ (Colonoscopy Screening)

Screening Report (Colonoscopy)

ENDOSCOPIST

นพ.วิริยะ ภัลลพฤกษ์

ASSISTANTS

N/A

ATTENDENT

PATIENT IN: 10:28:08

OPERATION TIME : 10:29:22 - 10:43:35 (14 Minutes)

WITHDRAWAL TIME : 10:38:54 - 10:43:35 (4 Minutes)

INSERTION TIME : 10:29:22 - 10:38:54 (9 Minutes)

PLACE :

ENDOSCOPE USED : medica SN 00000 [medica]

BRIEF HISTORY : FIT test positive

INDICATION : CRC screening

ANESTHESIA : IV sedation

MEDICATION : N/A

PRE-DIAGNOSTIC : FIT test positive

BOWEL PREPARATION : Good PEG

TECHNIQUE : None

FINDINGS:

Anal canal: Internal hemorrhoid was seen

Rectum: Normal

Sigmoid Colon: Normal

Descending Colon: Normal

Splenic flexure: Normal

Transverse Colon: Normal

Hepatic flexure: Normal

Ascending Colon: Normal

Appendiceal Orifice: Normal

Cecum: Normal

Terminal ileum: N/A

POST-DIAGNOSTIC

I842 Internal hemorrhoids without complication

PROCEDURE

4523 Colonoscopy

COMPLICATION : None Complication

ESTIMATED BLOOD LOSS : N/A

BLOOD TRANSFUSION : N/A

PLAN : N/A



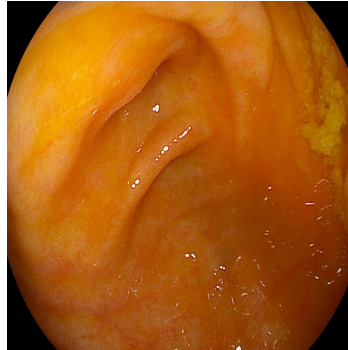

[1]Cecum



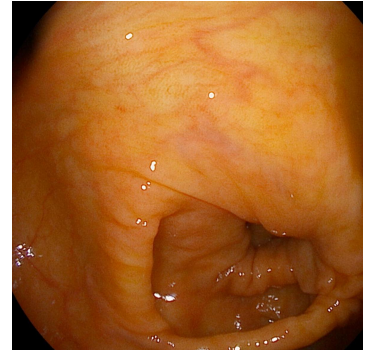

[2]Transverse Colon



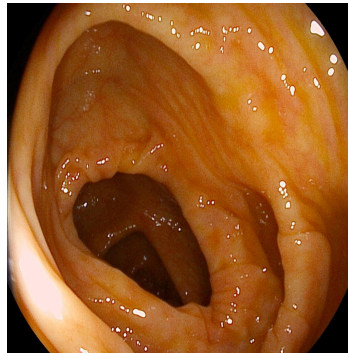

[3]Transverse Colon



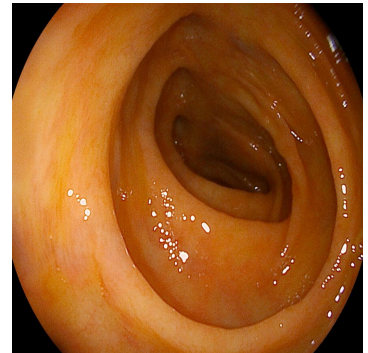

[4]Descending Colon



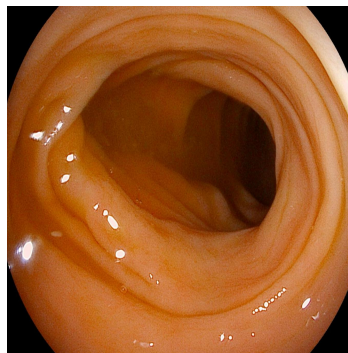

[5]Sigmoid Colon



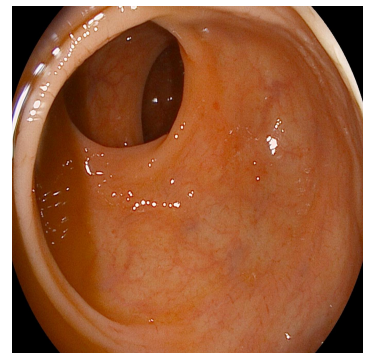

[6]Rectum



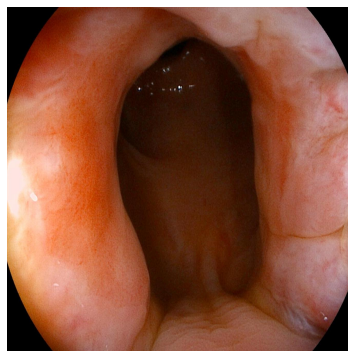

[7]Anal canal

Signature _____ นพ.วิริยะ ภัลลพฤกษ์

Reported by EndoCAPTURE