



โรงพยาบาลสมเด็จพระยุพราชนครไทย

เลขที่ 111 หมู่ 7 ถนนอุดรดำริห์ ตำบลนครไทย อำเภอ นครไทย
จังหวัดพิษณุโลก รหัสไปรษณีย์ 65120

HN : 68001634

Name : นางนกแก้ว หมีนยศ

Gender : ชาย

Age : 58 ปี

Operation Date : 03-05-2568 (12:22:00)

โครงการคัดกรองมะเร็งลำไส้ (Colonoscopy Screening)

Screening Report (Colonoscopy)

ENDOSCOPIST

นพ.ระวิน หาญมนตรี

ASSISTANTS

N/A

ATTENDENT

PATIENT IN: 12:19:24

OPERATION TIME : 12:22:00 - 12:50:43 (28
Minutes)

WITHDRAWAL TIME : 12:50:42 - 12:50:43 (0
Minutes)

INSERTION TIME : 12:22:00 - 12:50:42 (28
Minutes)

PLACE :

ENDOSCOPE USED : medica SN 00000 [medica]

BRIEF HISTORY : FIT test positive

INDICATION : Fit Positive

ANESTHESIA : IV sedation

MEDICATION : N/A

PRE-DIAGNOSTIC : FIT test positive

BOWEL PREPARATION : Good PEG

TECHNIQUE : None

FINDINGS:

Anal canal:

Normal

Rectum:

Normal

Sigmoid Colon:

Pedunculated polyp 15
mm at 20 cm from AV -->
HSP with metallic clip x 1
was done

Descending Colon:

Normal

Splenic flexure:

Normal

Transverse Colon:

Normal

Hepatic flexure:

Normal

Ascending Colon:

Normal

Appendiceal Orifice:

Normal

Cecum:

Normal

Terminal ileum:

Normal

POST-DIAGNOSTIC

K635 Colonic polyp

PROCEDURE

4523 Colonoscopy

4542 Polypectomy

Hemoclip 1 pcs.

COMPLICATION : None Complication

ESTIMATED BLOOD LOSS : N/A

BLOOD TRANSFUSION : N/A

PLAN : Film abdomen supine
F/U OPD Sx 2wks พัง patho



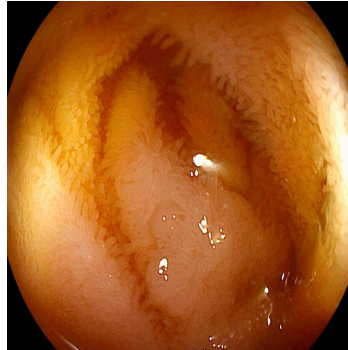

[1]Terminal ileum



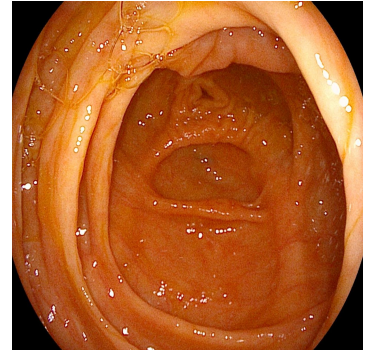

[2]Cecum



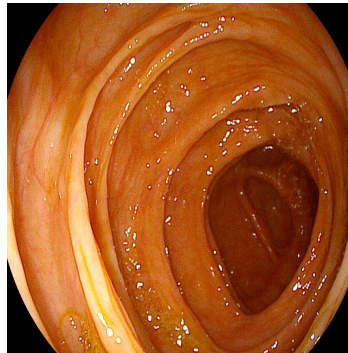

[3]Transverse Colon



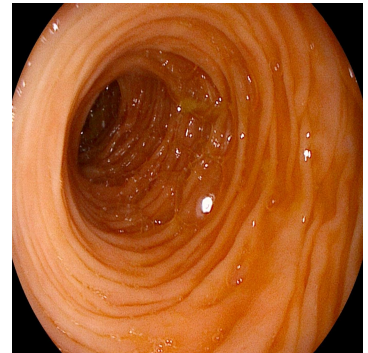

[4]Descending Colon



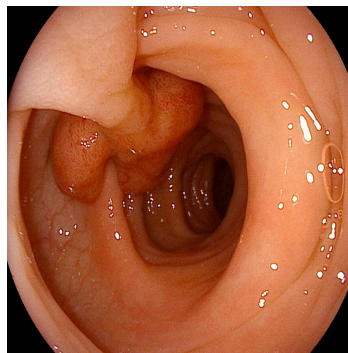

[5]Sigmoid Colon



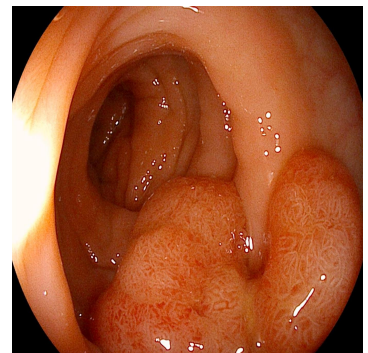

[6]Sigmoid Colon



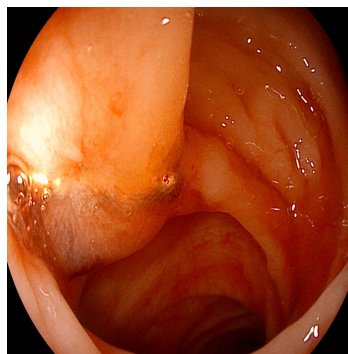

[7]Sigmoid Colon



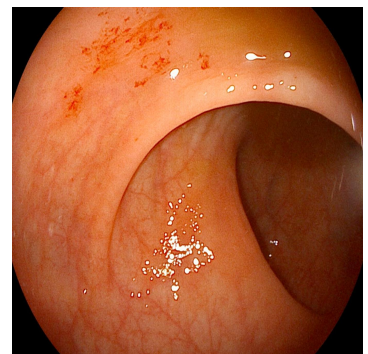

[8]Rectum

Signature

นพ.ระวิน หาญมนตรี

Reported by EndoCAPTURE