



โรงพยาบาลสมเด็จพระยุพราชนครไทย

เลขที่ 111 หมู่ 7 ถนนอุดรดำริห์ ตำบลนครไทย อำเภอ นครไทย
จังหวัดพิษณุโลก รหัสไปรษณีย์ 65120

HN : 68001638

Name : นางรำพรรณ เขตตา

Gender : หญิง

Age : 58 ปี

Operation Date : 03-05-2568 (12:28:01)

โครงการคัดกรองมะเร็งลำไส้ (Colonoscopy Screening)

Screening Report (Colonoscopy)

ENDOSCOPIST

ASSISTANTS

ATTENDENT

นพ.พิเชษฐ วัฒนไพโรจน์รัตน์ N/A

PATIENT IN: 12:27:01

OPERATION TIME : 12:28:01 - 12:42:48 (14
Minutes)

WITHDRAWAL TIME :

INSERTION TIME :

PLACE : screening

ENDOSCOPE USED : medica SN 00000 [medica]

BRIEF HISTORY :

INDICATION : Fit Positive

ANESTHESIA : IV sedation

MEDICATION : N/A

BOWEL PREPARATION : Excellent Polyethylene
glycol

TECHNIQUE : None

FINDINGS:

Anal canal:	Normal
Rectum:	Normal
Sigmoid Colon:	Normal
Descending Colon:	Normal
Splenic flexure:	Normal
Transverse Colon:	Few diverticuli
Hepatic flexure:	Normal
Ascending Colon:	Few diverticuli
Appendiceal Orifice:	Normal
Cecum:	Normal
Terminal ileum:	Normal

POST-DIAGNOSTIC

K573 Diverticulitis/Diverticulosis/Diverticulum

PROCEDURE

4523 Colonoscopy

COMPLICATION : None Complication

ESTIMATED BLOOD LOSS : N/A

BLOOD TRANSFUSION : N/A

PLAN : N/A



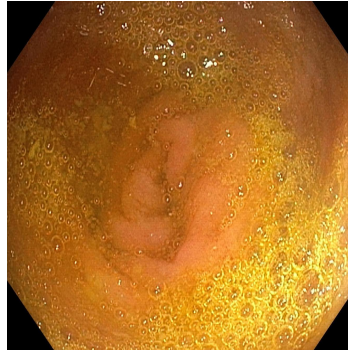

[1]Terminal ileum



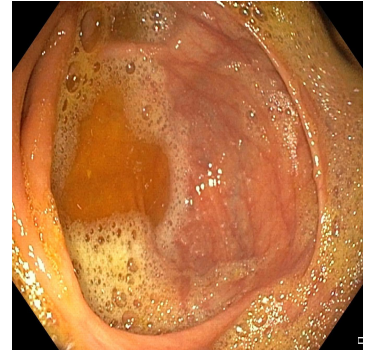

[2]Cecum



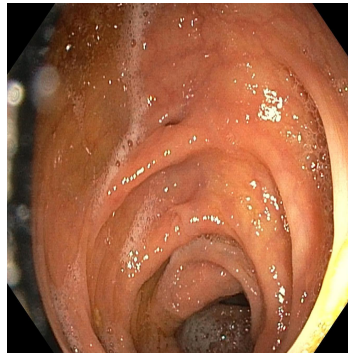

[3]Ascending Colon
Few diverticuli



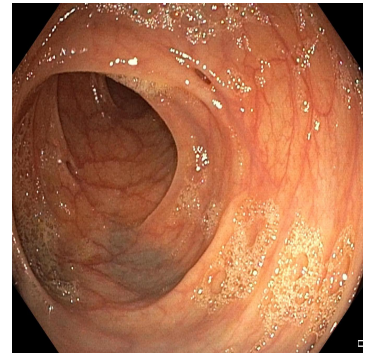

[4]Transverse Colon
Few diverticuli



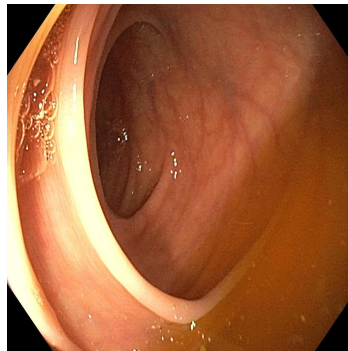

[5]Descending Colon



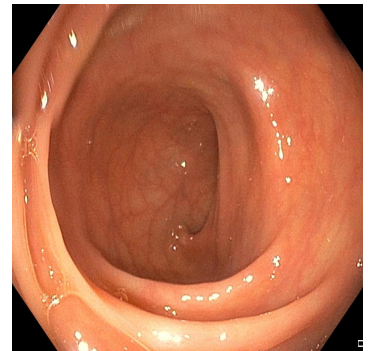

[6]Sigmoid Colon



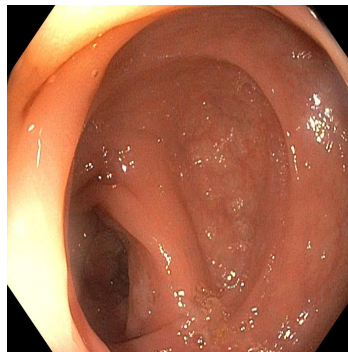

[7]Rectum

Signature _____ นพ.พิเชษฐ วัฒนไพโรจน์รัตน์

Reported by EndoCAPTURE