โรงพยาบาลสมเด็จพระยุพราชนครไทย
เลขที 111 หมู่ 7 ถนนอุดรดำริห์ ตำบลนครไทย อำเภอนครไทย
จังหวัดพิษณุโลก รหัสไปรษณีย์ 65120

HN : 68001641
Name : นางทอง น้อยอินทร์
Gender : หญิง
Age : 65 ปี
Operation Date : 03-05-2568 (10:17:23)

โครงการคัดกรองมะเร็งลำไส้ (Colonoscopy Screening)
Screening Report (Colonoscopy)

ENDOSCOPIST
นพ.รณชัย พูลล้น

ASSISTANTS
N/A

ATTENDENT

PATIENT IN: 10:17:23
OPERATION TIME : 10:17:23 - 10:47:21 (29 Minutes)
WITHDRAWAL TIME :
INSERTION TIME :
PLACE : Station02
ENDOSCOPE USED : medica SN 00000 [medica]
BRIEF HISTORY : FIT test positive, no symptom
INDICATION : Fit Positive
ANESTHESIA : IV sedation
MEDICATION : Propofol 50 mg.
Dormicum 2 mg.
Fentanyl 100 mcg.
PRE-DIAGNOSTIC : FIT test positive
BOWEL PREPARATION : Fair
TECHNIQUE : None
FINDINGS:

Anal canal:	Normal
Rectum:	Normal
Sigmoid Colon:	Small sessile polyp at rectosigmoid colon 20 cm from AV
Descending Colon:	Normal
Splenic flexure:	Normal
Transverse Colon:	Polypoid mass with long stalk, suspected tumor invade to stalk, NICE III
Hepatic flexure:	Normal
Ascending Colon:	Normal
Appendiceal Orifice:	Normal
Cecum:	Normal
Terminal ileum:	N/A

POST-DIAGNOSTIC
Transverse colon polypoid mass
Small sessile polyp at rectosigmoid colon
PROCEDURE
4525 Biopsy
4542 Polypectomy
SPECIMEN : 1 Biopsy mass at transverse colon 2 polyp at rectosigmoid 2 Bottle
COMPLICATION : No Immediate Complication
ESTIMATED BLOOD LOSS : 1 ml.
BLOOD TRANSFUSION : N/A
PLAN : Await for pathology result, then counseling for surgery

[1]Appendiceal Orifice

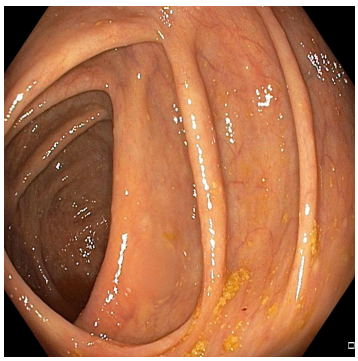
[2]Cecum

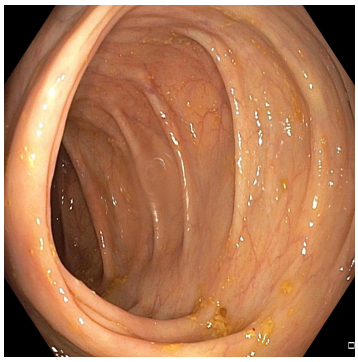
[3]Ascending Colon

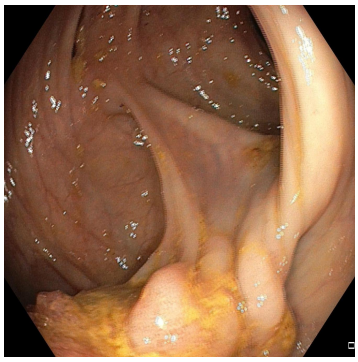
[4]Transverse Colon
Polypoid mass at proximal transverse colon

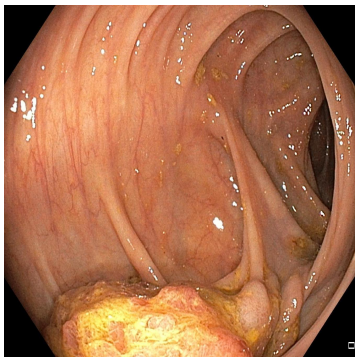
[5]Transverse Colon
It's stalk

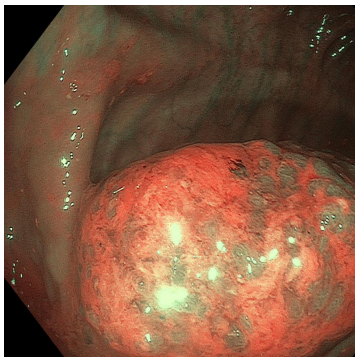
[6]NICE II lesion

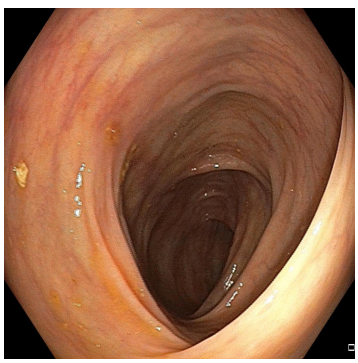
[7]Descending Colon

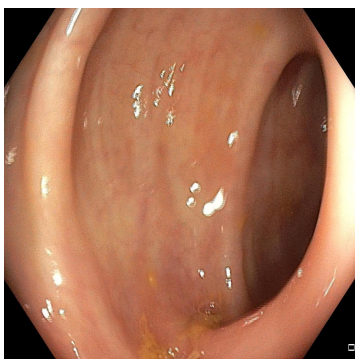
[8]Sigmoid Colon

Signature นพ.รณชัย พูลล้น **Reported by EndoCAPTURE**

โรงพยาบาลสมเด็จพระยุพราชนครไทย

เลขที 111 หมู่ 7 ถนนอุดรดำริห์ ตำบลนครไทย อำเภอนครไทย
จังหวัดพิษณุโลก รหัสไปรษณีย์ 65120

HN : 68001641

Name : นางทอง น้อยอินทร์
Gender : หญิง
Age : 65 ปี
Operation Date : 03-05-2568 (10:17:23)

โครงการคัดกรองมะเร็งลำไส้ (Colonoscopy Screening)
Screening Report (Colonoscopy)

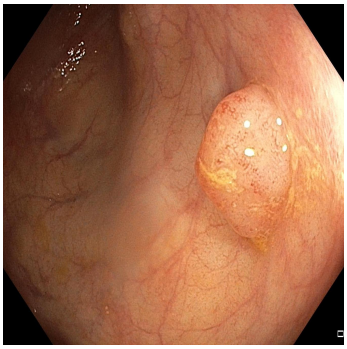

[9] Rectosigmoid colon polyp

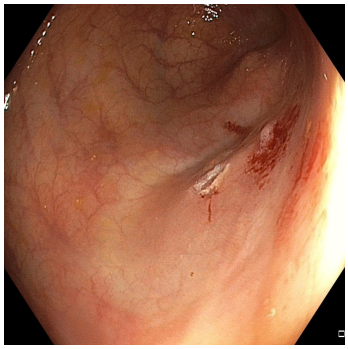

[10] S/P polypectomy

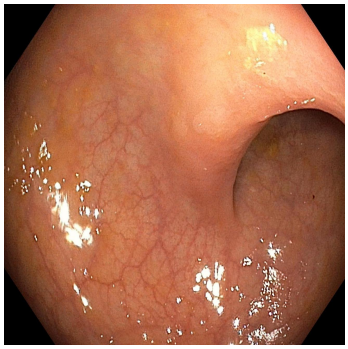

[11] Sigmoid colon

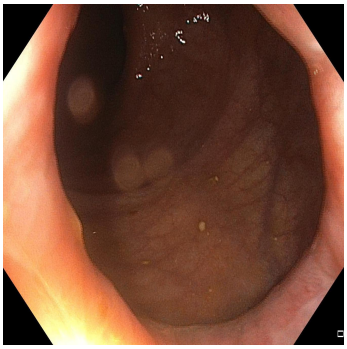

[12] Anal canal

Signature นพ.รณชัย พูลล้น Reported by EndoCAPTURE