



โรงพยาบาลสมเด็จพระยุพราชนครไทย

เลขที่ 111 หมู่ 7 ถนนอุดรดำริห์ ตำบลนครไทย อำเภอ นครไทย
จังหวัดพิษณุโลก รหัสไปรษณีย์ 65120

HN : 68001648

Name : นางวราพร ศิริ

Gender : หญิง

Age : 64 ปี

Operation Date : 03-05-2568 (13:17:17)

โครงการคัดกรองมะเร็งลำไส้ (Colonoscopy Screening)

Screening Report (Colonoscopy)

ENDOSCOPIST

นพ.ระวี นาคมนตรี

ASSISTANTS

N/A

ATTENDENT

PATIENT IN: 13:17:17

OPERATION TIME : 13:17:17 - 13:51:44 (34
Minutes)

WITHDRAWAL TIME : 13:24:56 - 13:51:44 (26
Minutes)

INSERTION TIME : 13:17:17 - 13:24:56 (7 Minutes
)

PLACE :

ENDOSCOPE USED : medica SN 00000 [medica]

BRIEF HISTORY : FIT test positive

INDICATION : Fit Positive

ANESTHESIA : IV sedation

MEDICATION : Propofol 20 mg.

Dormicum 1 mg.

Fentanyl 50 mcg.

PRE-DIAGNOSTIC : FIT test positive

BOWEL PREPARATION : Good PEG

TECHNIQUE : None

FINDINGS:

Anal canal:

Normal

Rectum:

Normal

Sigmoid Colon:

Multiple sessile polyp
upto 7mm --> HSP with
NSS lifting was done,
Diverticulum was seen

Descending Colon:

Pedunculated polyp 10
mm --> HSP was done

Splenic flexure:

Normal

Transverse Colon:

Normal

Hepatic flexure:

Normal

Ascending Colon:

Normal

Appendiceal Orifice:

Normal

Cecum:

Diverticulum was seen

Terminal ileum:

N/A

POST-DIAGNOSTIC

K635 Colonic polyp

K573 Diverticulitis/Diverticulosis/Diverticulum

PROCEDURE

4523 Colonoscopy

4542 Polypectomy

COMPLICATION : None Complication

ESTIMATED BLOOD LOSS : N/A

BLOOD TRANSFUSION : N/A

PLAN : F/U OPD Sx 2wks พัง patho



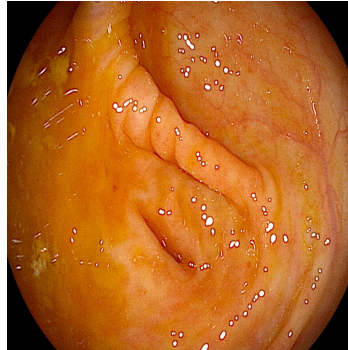

[1]Cecum



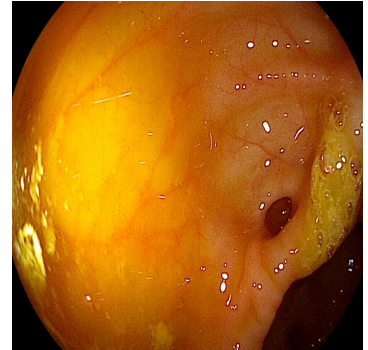

[2]Cecum



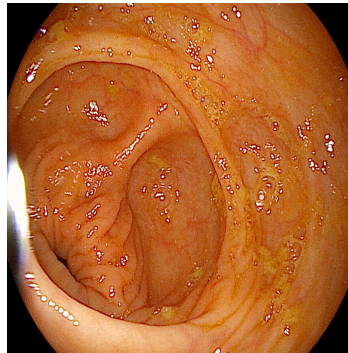

[3]Transverse Colon



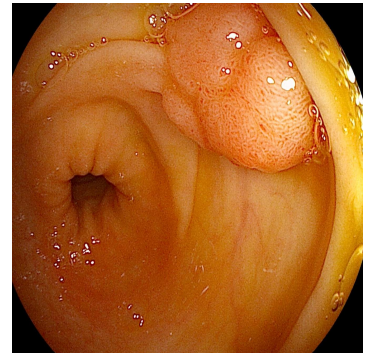

[4]Descending Colon



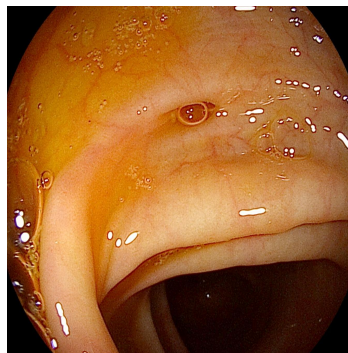

[5]Sigmoid Colon



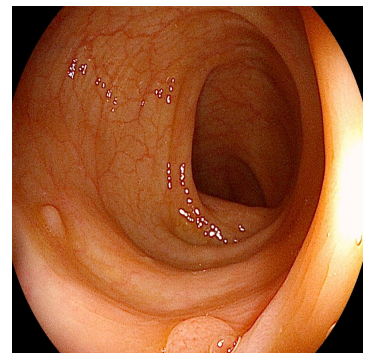

[6]Sigmoid Colon



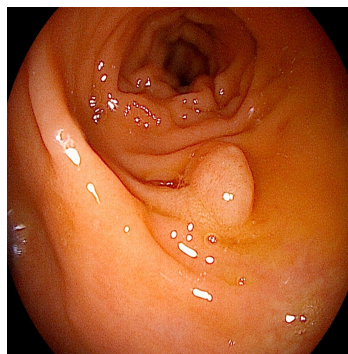

[7]Sigmoid Colon



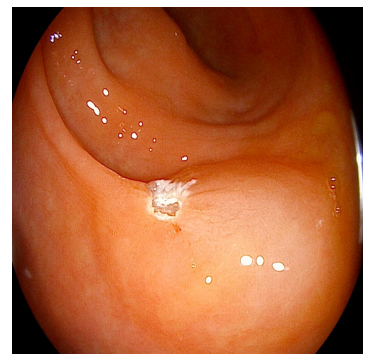

[8]Sigmoid Colon

Signature _____ นพ.ระวี นาคมนตรี

Reported by EndoCAPTURE