



โรงพยาบาลสมเด็จพระยุพราชนครไทย

เลขที่ 111 หมู่ 7 ถนนอุดรดำริห์ ตำบลนครไทย อำเภอ นครไทย
จังหวัดพิษณุโลก รหัสไปรษณีย์ 65120

HN : 68001652

Name : น.ส.สมคิด นุ่มเวย

Gender : หญิง

Age : 52 ปี

Operation Date : 03-05-2568 (09:05:10)

โครงการคัดกรองมะเร็งลำไส้ (Colonoscopy Screening)

Screening Report (Colonoscopy)

ENDOSCOPIST

นพ.วิริยะ กัลปพฤกษ์

ASSISTANTS

N/A

ATTENDENT

PATIENT IN: 09:01:15

OPERATION TIME : 09:05:10 - 09:13:03 (7 Minutes)

WITHDRAWAL TIME : 09:09:12 - 09:13:03 (3 Minutes)

INSERTION TIME : 09:05:10 - 09:09:12 (4 Minutes)

PLACE :

ENDOSCOPE USED : medica SN 00000 [medica]

BRIEF HISTORY :

INDICATION : CRC screening

ANESTHESIA : IV sedation

MEDICATION : Dormicum 2 mg.
Fentanyl 50 mcg.

BOWEL PREPARATION : None

TECHNIQUE : None

FINDINGS:

Anal canal: Normal

Rectum: Normal

Sigmoid Colon: multiple diverticulum

Descending Colon: multiple diverticulum

Splenic flexure: Normal

Transverse Colon: multiple diverticulum

Hepatic flexure: Normal

Ascending Colon: multiple diverticulum

Appendiceal Orifice: Normal

Cecum: Normal

Terminal ileum: N/A

POST-DIAGNOSTIC

K573 Diverticulitis/Diverticulosis/Diverticulum

PROCEDURE

None Other Procedure

COMPLICATION : None Complication

ESTIMATED BLOOD LOSS : N/A

BLOOD TRANSFUSION : N/A

PLAN : N/A



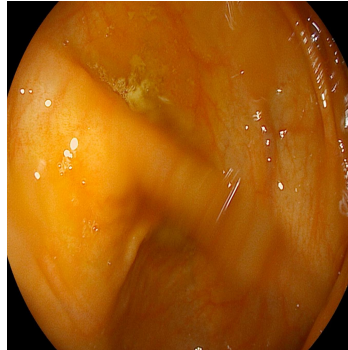

[1]



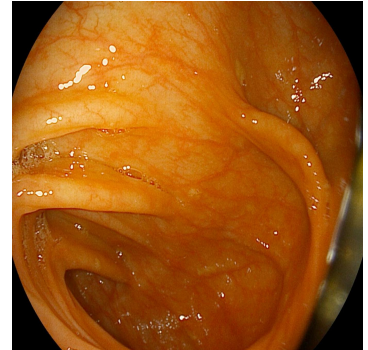

[2]



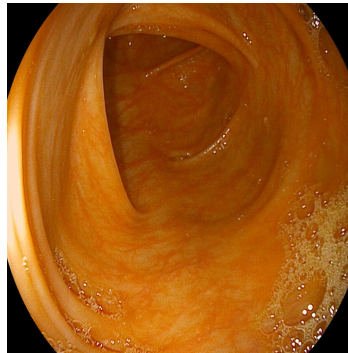

[3]



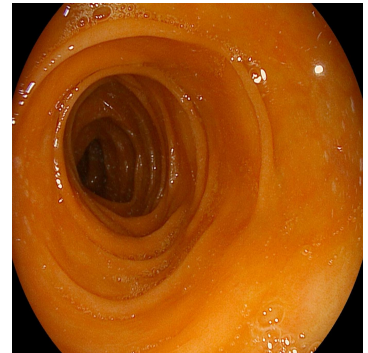

[4]



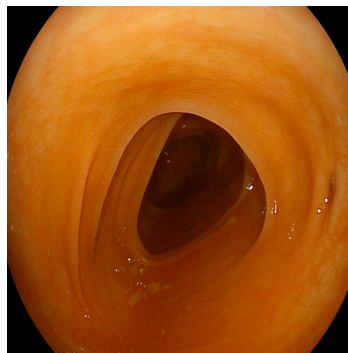

[5]



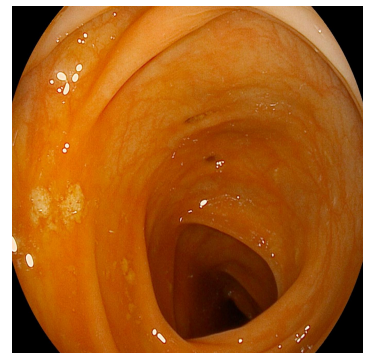

[6]



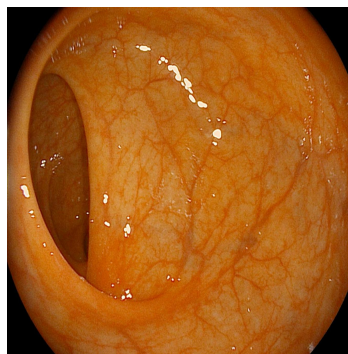

[7]

Signature

นพ.วิริยะ กัลปพฤกษ์

Reported by EndoCAPTURE