



โรงพยาบาลสมเด็จพระยุพราชนครไทย

เลขที่ 111 หมู่ 7 ถนนอุดรดำริห์ ตำบลนครไทย อำเภอ นครไทย
จังหวัดพิษณุโลก รหัสไปรษณีย์ 65120

HN : 68001662

Name : นางเพ็ญ ราชเพี้ยแก้ว

Gender : หญิง

Age : 70 ปี

Operation Date : 03-05-2568 (09:42:56)

โครงการคัดกรองมะเร็งลำไส้ (Colonoscopy Screening)

Screening Report (Colonoscopy)

ENDOSCOPIST

นพ.กานต์ เรืองวิริยุทธ

ASSISTANTS

N/A

ATTENDENT

PATIENT IN: 09:42:56

OPERATION TIME : 09:42:56 - 10:13:58 (31 Minutes)

WITHDRAWAL TIME :

INSERTION TIME :

PLACE : Station 1

ENDOSCOPE USED : medica SN 00000 [medica]

BRIEF HISTORY : FIT test positive

INDICATION : CRC screening

Fit Positive

ANESTHESIA : IV sedation

MEDICATION : N/A

PRE-DIAGNOSTIC : LGIH

BOWEL PREPARATION : Fair

TECHNIQUE : None

FINDINGS:

Anal canal: Normal

Rectum: Normal

Sigmoid Colon: Normal

Descending Colon: Normal

Splenic flexure: Normal

Transverse Colon: Normal

Hepatic flexure: Normal

Ascending Colon: Normal

Appendiceal Orifice: Normal

Cecum: Normal

Terminal ileum: Normal, the orifice is slightly swelling with whitish mucosa

look normal with fair bowel prep

POST-DIAGNOSTIC

Normal Colonoscopy

PROCEDURE

COMPLICATION : No Immediate Complication

ESTIMATED BLOOD LOSS : N/A

BLOOD TRANSFUSION : N/A

PLAN : N/A



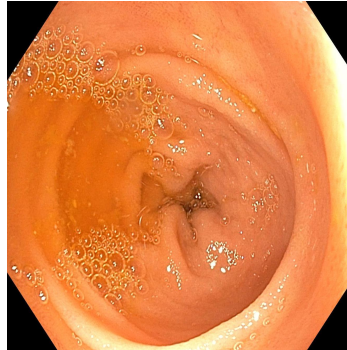

[1]Terminal ileum



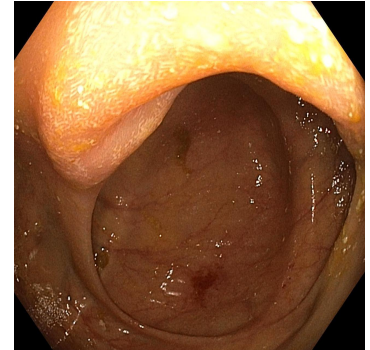

[2]Cecum



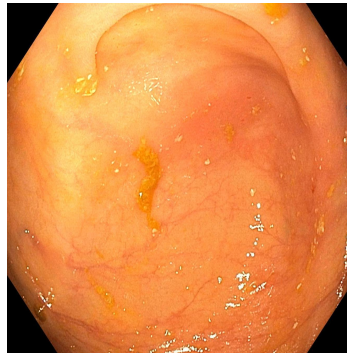

[3]Cecum



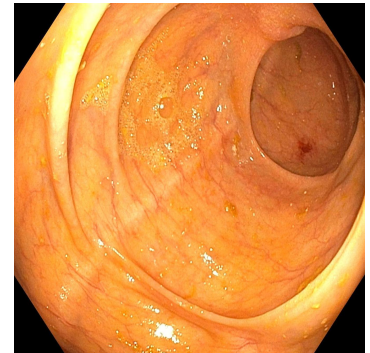

[4]Ascending Colon



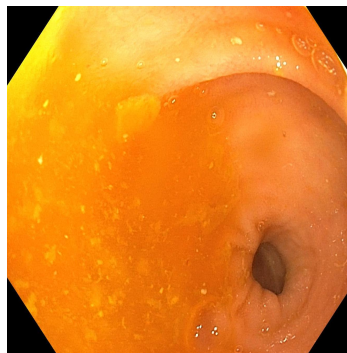

[5]Ascending Colon



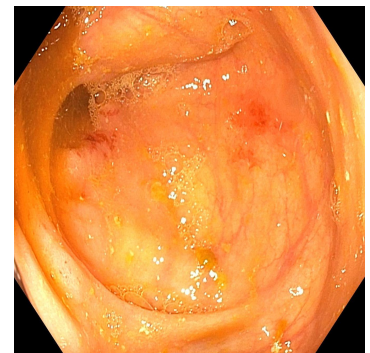

[6]Hepatic flexure



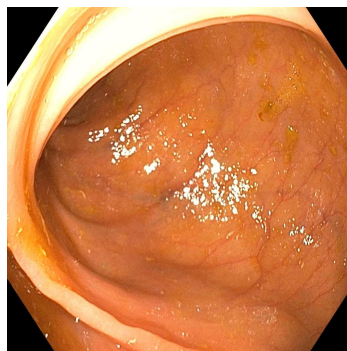

[7]Hepatic flexure



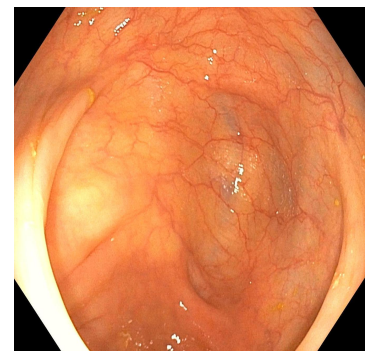

[8]Hepatic flexure

Signature _____ นพ.กานต์ เรืองวิริยุทธ

Reported by EndoCAPTURE



โรงพยาบาลสมเด็จพระยุพราชนครไทย

เลขที่ 111 หมู่ 7 ถนนอุดรดำริห์ ตำบลนครไทย อำเภอ นครไทย
จังหวัดพิษณุโลก รหัสไปรษณีย์ 65120

HN : 68001662

Name : นางเพ็ญ ราชเพี้ยแก้ว

Gender : หญิง

Age : 70 ปี

Operation Date : 03-05-2568 (09:42:56)

โครงการคัดกรองมะเร็งลำไส้ (Colonoscopy Screening)

Screening Report (Colonoscopy)



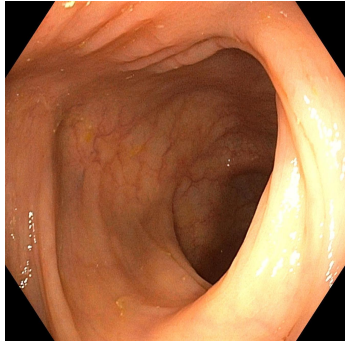

[9] Transverse Colon



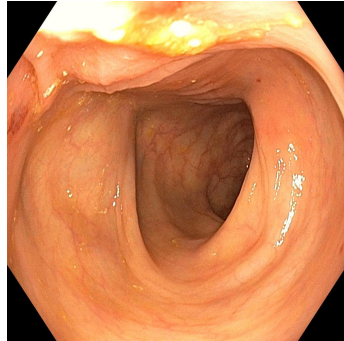

[10] Transverse Colon



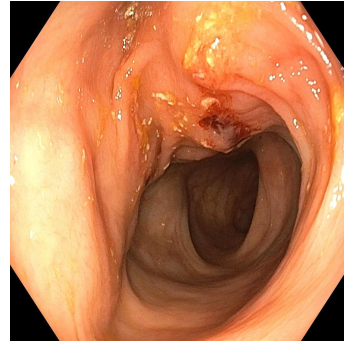

[11] Transverse Colon



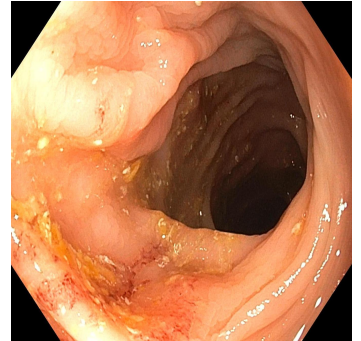

[12] Transverse Colon



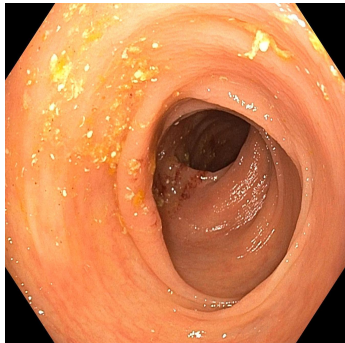

[13] Splenic flexure



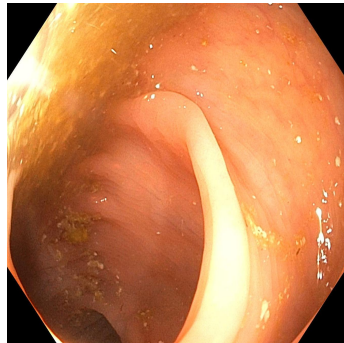

[14] Splenic flexure



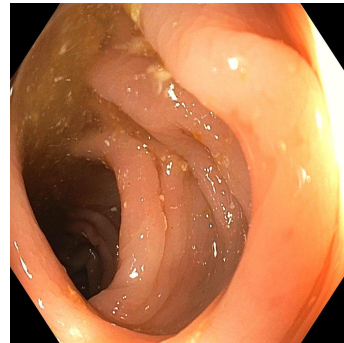

[15] Descending Colon



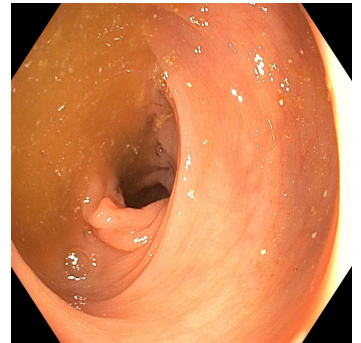

[16] Descending Colon



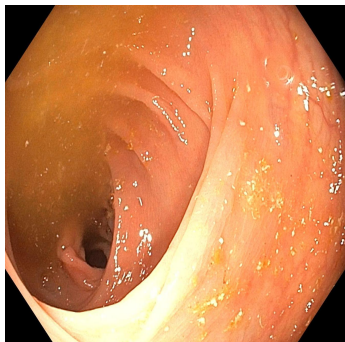

[17] Descending Colon



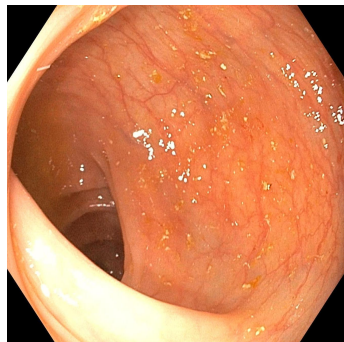

[18] Descending Colon



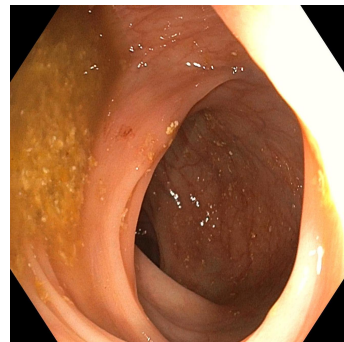

[19] Descending Colon



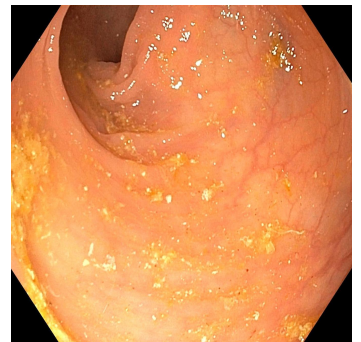

[20]



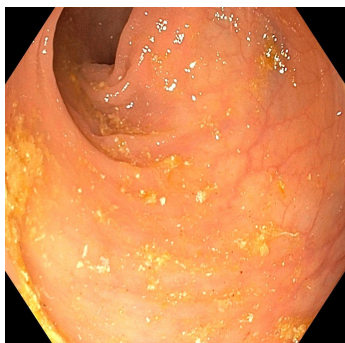

[21] Sigmoid Colon



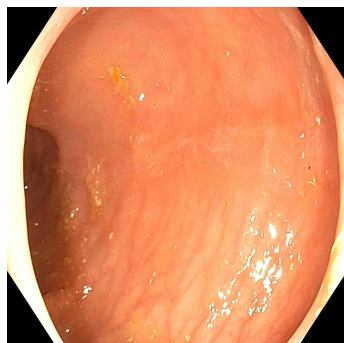

[22] Sigmoid Colon



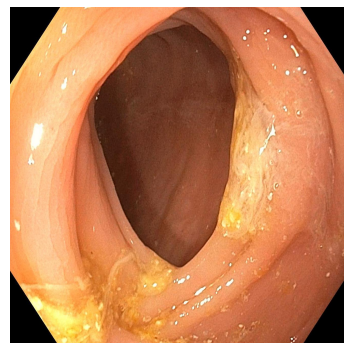

[23] Sigmoid Colon



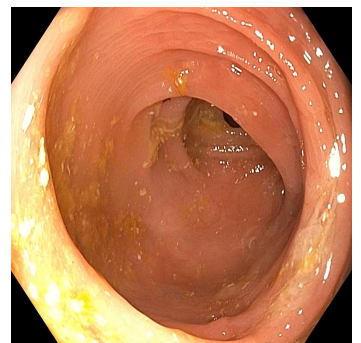

[24] Sigmoid Colon

Signature _____ นพ.กานต์ เรืองวิธยุทธ

Reported by EndoCAPTURE



โรงพยาบาลสมเด็จพระยุพราชนครไทย

เลขที่ 111 หมู่ 7 ถนนอุดรดำริห์ ตำบลนครไทย อำเภอ นครไทย
จังหวัดพิษณุโลก รหัสไปรษณีย์ 65120

HN : 68001662

Name : นางเพ็ญ ราชเพี้ยแก้ว

Gender : หญิง

Age : 70 ปี

Operation Date : 03-05-2568 (09:42:56)

โครงการคัดกรองมะเร็งลำไส้ (Colonoscopy Screening)

Screening Report (Colonoscopy)



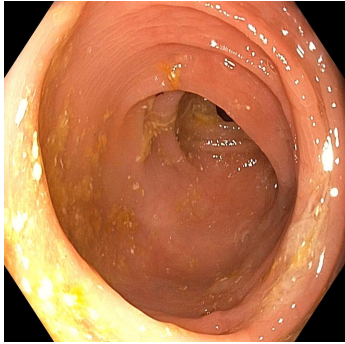

[25] Rectum



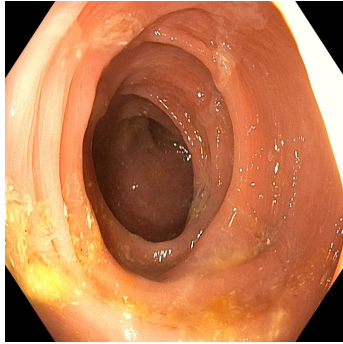

[26] Rectum



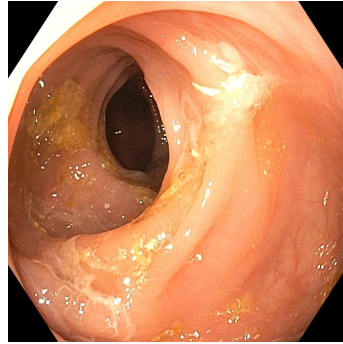

[27] Rectum



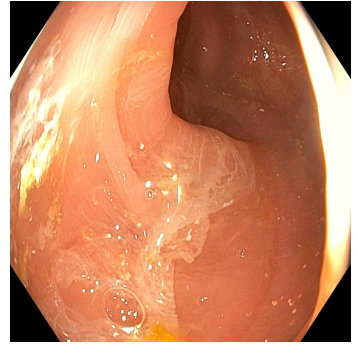

[28] Rectum



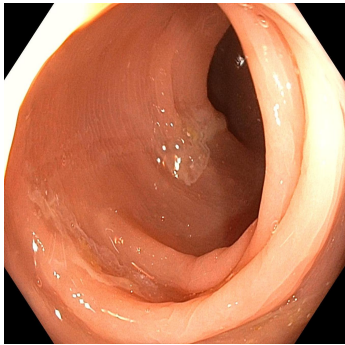

[29] Rectum



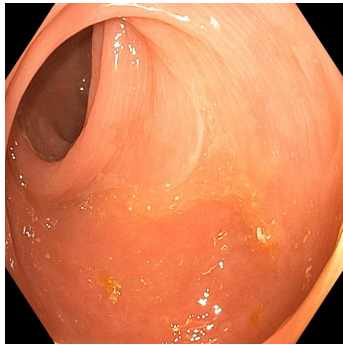

[30] Rectum



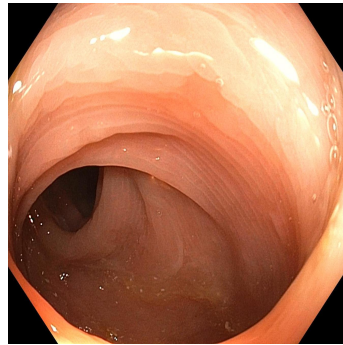

[31] Anal canal



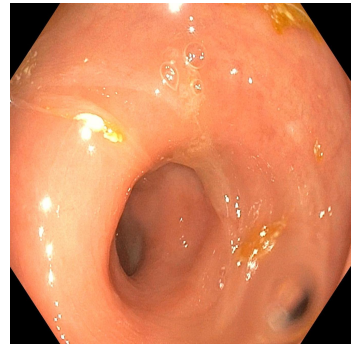

[32] Anal canal