



โรงพยาบาลสมเด็จพระยุพราชนครไทย

เลขที่ 111 หมู่ 7 ถนนอุดรดำริห์ ตำบลนครไทย อำเภอ นครไทย
จังหวัดพิษณุโลก รหัสไปรษณีย์ 65120

HN : 68001669

Name : นางคล้าย สีบุ

Gender : หญิง

Age : 67 ปี

Operation Date : 03-05-2568 (13:59:38)

โครงการคัดกรองมะเร็งลำไส้ (Colonoscopy Screening)

Screening Report (Colonoscopy)

ENDOSCOPIST

น.พ.ภูวพิศ พิศุกรฤา

ASSISTANTS

N/A

ATTENDENT

PATIENT IN: 13:59:38

OPERATION TIME : 13:59:38 - 14:12:28 (12
Minutes)

WITHDRAWAL TIME :

INSERTION TIME :

PLACE : screening

ENDOSCOPE USED : medica SN 00000 [medica]

BRIEF HISTORY : Positive FIT

INDICATION : Fit Positive

ANESTHESIA : IV sedation

MEDICATION : N/A

PRE-DIAGNOSTIC :

BOWEL PREPARATION : Good

TECHNIQUE : None

FINDINGS:

Anal canal:	Small internal hemorrhoids
Rectum:	Normal
Sigmoid Colon:	Normal
Descending Colon:	Normal
Splenic flexure:	Normal
Transverse Colon:	Normal
Hepatic flexure:	Normal
Ascending Colon:	Normal
Appendiceal Orifice:	Normal
Cecum:	Normal
Terminal ileum:	Normal

POST-DIAGNOSTIC

I842 Internal hemorrhoids without
complication

PROCEDURE

4523 Colonoscopy

COMPLICATION : None Complication

ESTIMATED BLOOD LOSS : N/A

BLOOD TRANSFUSION : N/A

PLAN : N/A



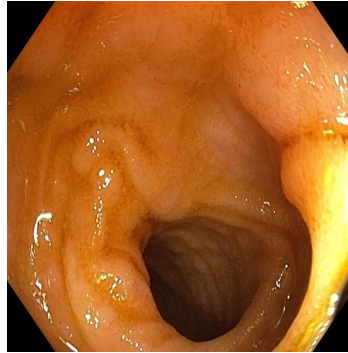

[1]Terminal ileum



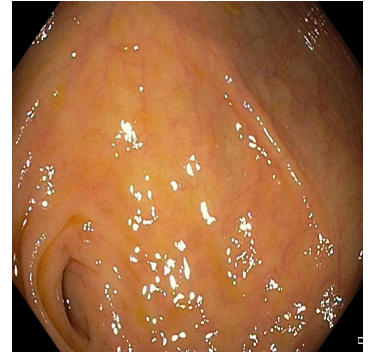

[2]Cecum



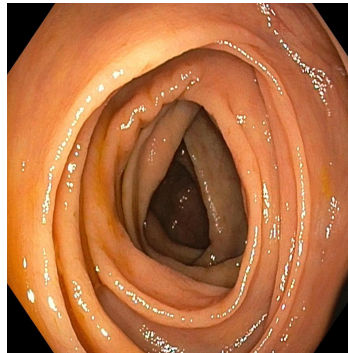

[3]Ascending Colon



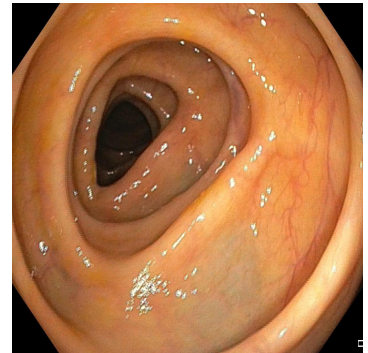

[4]Transverse Colon



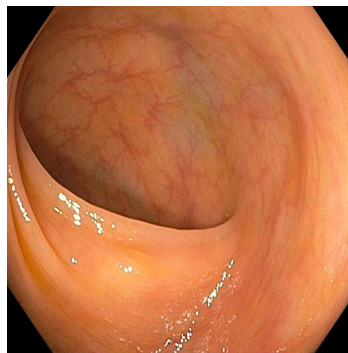

[5]Descending Colon



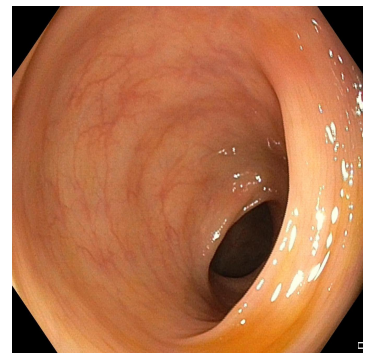

[6]Sigmoid Colon



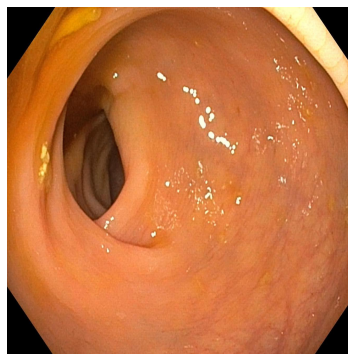

[7]Rectum



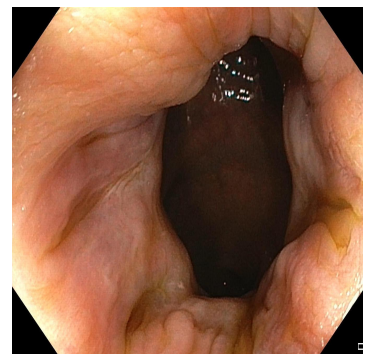

[8]Anal canal

Signature

น.พ.ภูวพิศ พิศุกรฤา

Reported by EndoCAPTURE