



โรงพยาบาลสมเด็จพระยุพราชนครไทย

เลขที่ 111 หมู่ 7 ถนนอุดรดำริห์ ตำบลนครไทย อำเภอ นครไทย
จังหวัดพิษณุโลก รหัสไปรษณีย์ 65120

HN : 68001675

Name : นายเวียง นามวงษา

Gender : ชาย

Age : 65 ปี

Operation Date : 03-05-2568 (12:57:22)

โครงการคัดกรองมะเร็งลำไส้ (Colonoscopy Screening)

Screening Report (Colonoscopy)

ENDOSCOPIST

พญ.ณิชา ธีราน

ASSISTANTS

คุณขวัญฤทัย, คุณสุนันทา

ATTENDENT

PATIENT IN: 12:57:22

OPERATION TIME : 12:57:22 - 13:12:53 (15 Minutes)

WITHDRAWAL TIME : 13:03:49 - 13:12:53 (9 Minutes)

INSERTION TIME : 12:57:22 - 13:03:49 (6 Minutes)

PLACE : Station 1

ENDOSCOPE USED : medica SN 00000 [medica]

BRIEF HISTORY : Positive FIT

INDICATION : Fit Positive

ANESTHESIA : IV sedation
by anesthesiologist

MEDICATION : N/A

PRE-DIAGNOSTIC : Positive FIT

BOWEL PREPARATION : Fair PEG

TECHNIQUE : None

FINDINGS:

Anal canal: Few small internal hemorrhoids without bleeding were seen.

Rectum: Normal

Sigmoid Colon: Normal

Descending Colon: Normal

Splenic flexure: Normal

Transverse Colon: Normal

Hepatic flexure: Normal

Ascending Colon: Normal

Appendiceal Orifice: A 3-mm NICE II sessile polyp was seen.

Cecum: Normal

Terminal ileum: Normal IC valve

POST-DIAGNOSTIC

K635 Colonic polyp

I842 Internal hemorrhoids without complication

PROCEDURE

4523 Colonoscopy

Polypectomy (biopsy forceps)

SPECIMEN : Ascending colon, polyp 1 Bottle

COMPLICATION : No Immediate Complication

ESTIMATED BLOOD LOSS : 0.1 ml.

BLOOD TRANSFUSION : N/A

PLAN : Await for histopathology



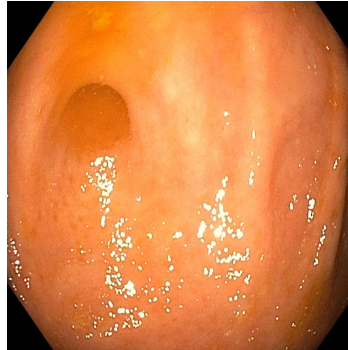

[1]



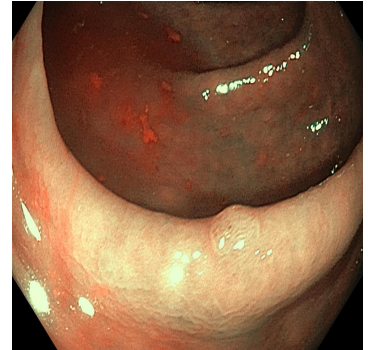

[2]



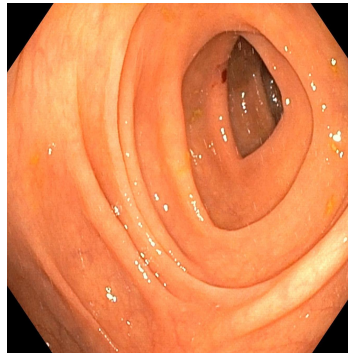

[3]



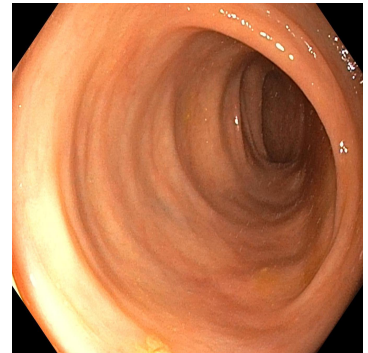

[4]



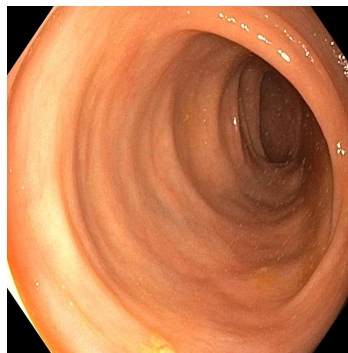

[5]



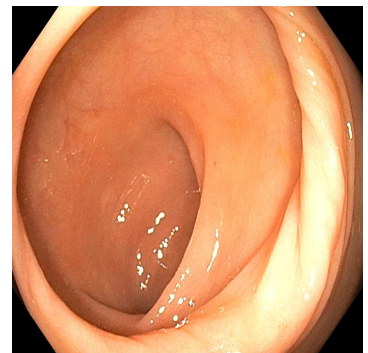

[6]



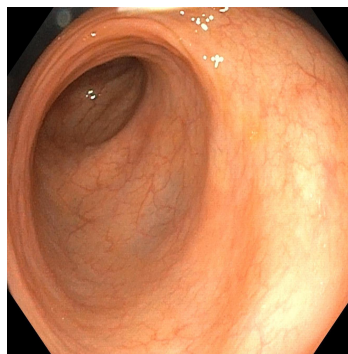

[7]



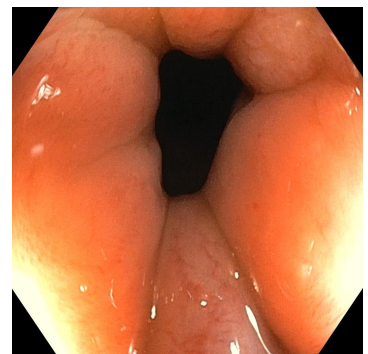

[8]

Signature

ณิชา ธีราน

พญ.ณิชา ธีราน

Reported by EndoCAPTURE