



โรงพยาบาลสมเด็จพระยุพราชนครไทย

เลขที่ 111 หมู่ 7 ถนนอุดรดำริห์ ตำบลนครไทย อำเภอ นครไทย
จังหวัดพิษณุโลก รหัสไปรษณีย์ 65120

HN : 68001687

Name : นางกุสุมา ทองมา

Gender : หญิง

Age : 62 ปี

Operation Date : 03-05-2568 (09:40:14)

โครงการคัดกรองมะเร็งลำไส้ (Colonoscopy Screening)

Screening Report (Colonoscopy)

ENDOSCOPIST

นพ.ณัฐดนัย มณีไพโรจน์

ASSISTANTS

N/A

ATTENDENT

PATIENT IN: 09:40:14

OPERATION TIME : 09:40:14 - 09:42:18 (2 Minutes)

WITHDRAWAL TIME :

INSERTION TIME :

PLACE : Station02

ENDOSCOPE USED : medica SN 00000 [medica]

BRIEF HISTORY : FIT test positive

INDICATION : Fit Positive

ANESTHESIA : IV sedation

MEDICATION : N/A

PRE-DIAGNOSTIC : FIT test positive

BOWEL PREPARATION : Poor

TECHNIQUE : None

FINDINGS:

Anal canal:

Normal

Rectum:

Normal

Sigmoid Colon:

A 0.5 cm Sessile polyp
(Paris Classification 0-Is,
NICE 2, JNET 2a) >
polypectomy was done,
loss specimen

Descending Colon:

Normal

Splenic flexure:

Normal

Transverse Colon:

Normal

Hepatic flexure:

Normal

Ascending Colon:

Normal

Appendiceal Orifice:

Normal

Cecum:

A 0.3 cm Sessile polyp
(Paris Classification 0-Is,
NICE 2, JNET 2a) > Cold
snare polypectomy was
done

Terminal ileum:

Normal

POST-DIAGNOSTIC

K635 Colonic polyp

PROCEDURE

4523 Colonoscopy

4542 Polypectomy

SPECIMEN : Polyp at cecum 1 Bottle

COMPLICATION : None Complication

ESTIMATED BLOOD LOSS : N/A

BLOOD TRANSFUSION : N/A

PLAN : N/A



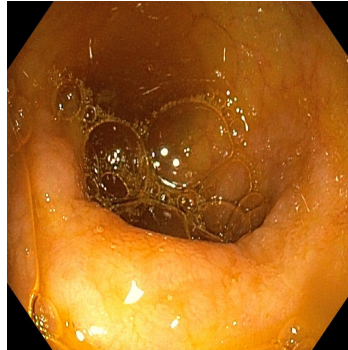

[1]Terminal ileum



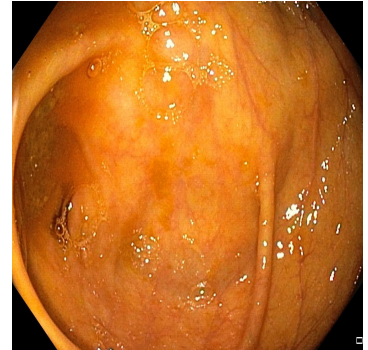

[2]Appendiceal Orifice



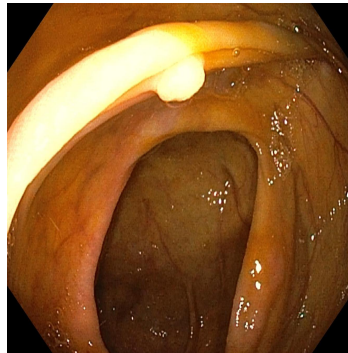

[3]Cecum



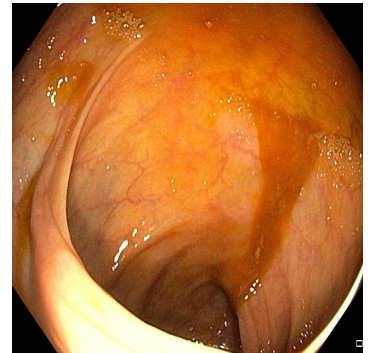

[4]Transverse Colon



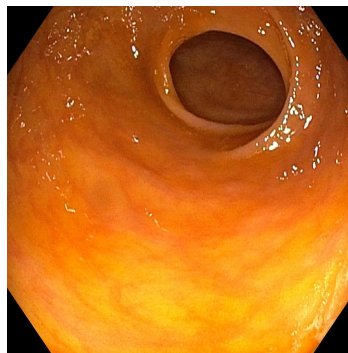

[5]Descending Colon



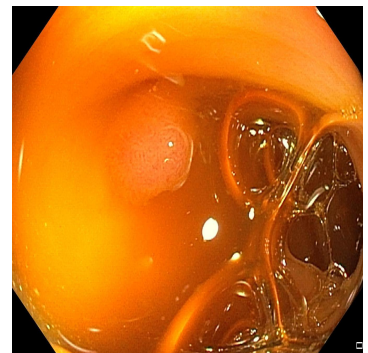

[6]Sigmoid Colon



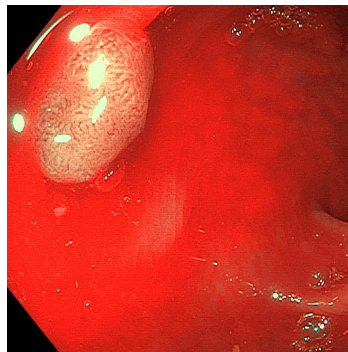

[7]Sigmoid Colon



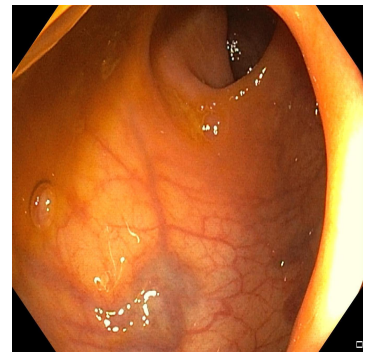

[8]Rectum

Signature _____ นพ.ณัฐดนัย มณีไพโรจน์

Reported by EndoCAPTURE