



โรงพยาบาลสมเด็จพระยุพราชนครไทย

เลขที่ 111 หมู่ 7 ถนนอุดรดำริห์ ตำบลนครไทย อำเภอ นครไทย
จังหวัดพิษณุโลก รหัสไปรษณีย์ 65120

HN : 68001692

Name : นายสืบ พ่องอาจวง

Gender : ชาย

Age : 65 ปี

Operation Date : 03-05-2568 (12:52:10)

โครงการคัดกรองมะเร็งลำไส้ (Colonoscopy Screening)

Screening Report (Colonoscopy)

ENDOSCOPIST

ASSISTANTS

ATTENDENT

นพ.พิเชษฐ วัฒนไพโรจน์รัตน์ N/A

PATIENT IN: 12:50:10

OPERATION TIME : 12:52:10 - 13:25:42 (33
Minutes)

WITHDRAWAL TIME :

INSERTION TIME :

PLACE : screening

ENDOSCOPE USED : medica SN 00000 [medica]

BRIEF HISTORY :

INDICATION : Fit Positive

ANESTHESIA : IV sedation

MEDICATION : N/A

BOWEL PREPARATION : Poor Polyethylene
glycol

TECHNIQUE : None

FINDINGS:

Anal canal:	Prolapsed hemorrhoids
Rectum:	Normal
Sigmoid Colon:	Small sessile polyp, likely benign
Descending Colon:	Normal
Splenic flexure:	Normal
Transverse Colon:	Normal
Hepatic flexure:	Normal
Ascending Colon:	Normal
Appendiceal Orifice:	Normal
Cecum:	Normal

POST-DIAGNOSTIC

K635 Colonic polyp

I842 Internal hemorrhoids without
complication

PROCEDURE

4523 Colonoscopy

COMPLICATION : No Immediate Complication

ESTIMATED BLOOD LOSS : N/A

BLOOD TRANSFUSION : N/A

PLAN : N/A



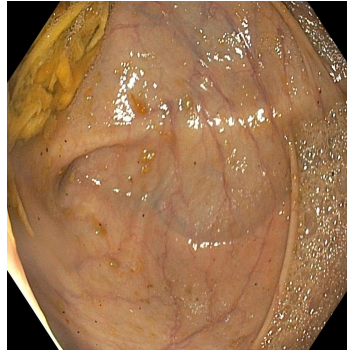

[1]Cecum



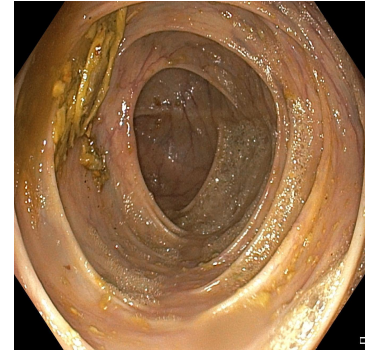

[2]Ascending Colon



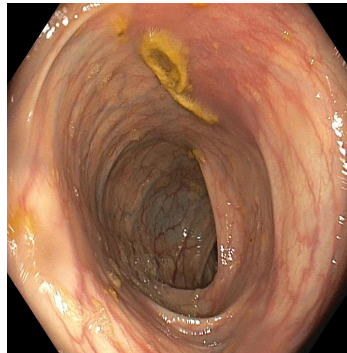

[3]Transverse Colon



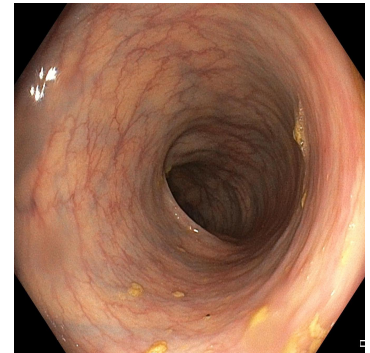

[4]Descending Colon



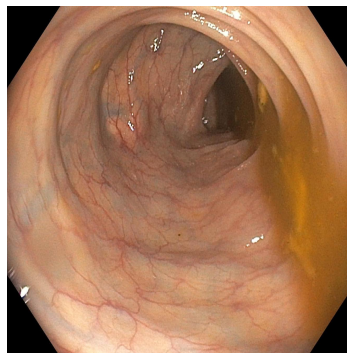

[5]Sigmoid Colon



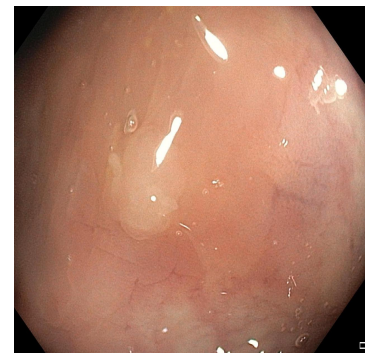

[6]Sigmoid Colon
Small sessile polyp, likely benign



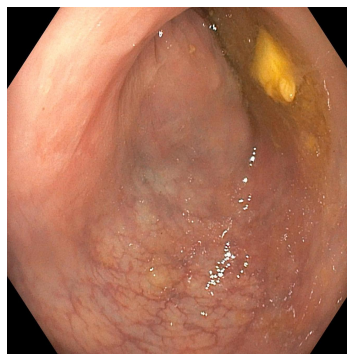

[7]Rectum



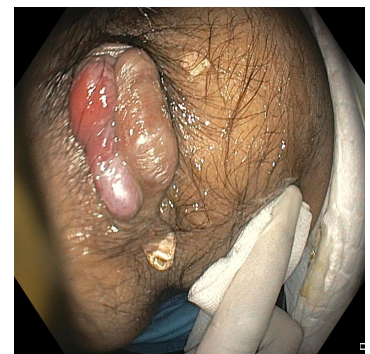

[8]Anal canal
Prolapsed hemorrhoids

Signature

นพ.พิเชษฐ วัฒนไพโรจน์รัตน์

Reported by EndoCAPTURE