



โรงพยาบาลสมเด็จพระยุพราชนครไทย

เลขที่ 111 หมู่ 7 ถนนอุดรดำริห์ ตำบลนครไทย อำเภอ นครไทย  
จังหวัดพิษณุโลก รหัสไปรษณีย์ 65120

HN : 68001695

Name : นายริด บัวลา

Gender : ชาย

Age : 61 ปี

Operation Date : 03-05-2568 (08:58:33)

## โครงการคัดกรองมะเร็งลำไส้ (Colonoscopy Screening)

### Screening Report (Colonoscopy)

#### ENDOSCOPIST

พญ.ณิชา ธีราน

#### ASSISTANTS

คุณขวัญฤทัย

#### ATTENDENT

PATIENT IN: 08:58:33

OPERATION TIME : 08:58:33 - 09:15:07 ( 16  
Minutes )

WITHDRAWAL TIME :

INSERTION TIME :

PLACE : Station 1

ENDOSCOPE USED : medica SN 00000 [medica]

BRIEF HISTORY : Positive FIT

INDICATION : Fit Positive

ANESTHESIA : IV sedation  
by anesthesiologist

MEDICATION : N/A

PRE-DIAGNOSTIC : Positive FIT

BOWEL PREPARATION : Fair PEG

TECHNIQUE : None

#### FINDINGS:

##### Anal canal:

Two small external  
hemorrhoids without  
bleeding were seen.

##### Rectum:

Normal

##### Sigmoid Colon:

Normal

##### Descending Colon:

Normal

##### Splenic flexure:

Normal

##### Transverse Colon:

Normal

##### Hepatic flexure:

Normal

##### Ascending Colon:

Normal

##### Appendiceal Orifice:

Normal

##### Cecum:

Normal

##### Terminal ileum:

Normal IC valve and  
terminal ileum

#### POST-DIAGNOSTIC

I841 External hemorrhoids without  
complication

#### PROCEDURE

4523 Colonoscopy

COMPLICATION : No Immediate Complication

ESTIMATED BLOOD LOSS : N/A

BLOOD TRANSFUSION : N/A

PLAN : N/A



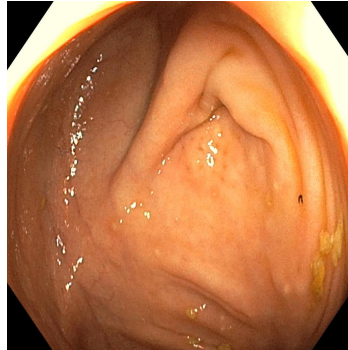

[1]



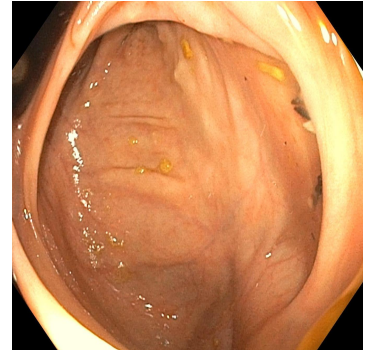

[2]



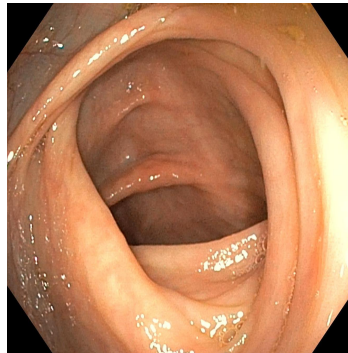

[3]



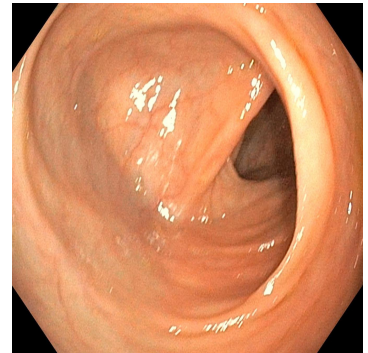

[4]



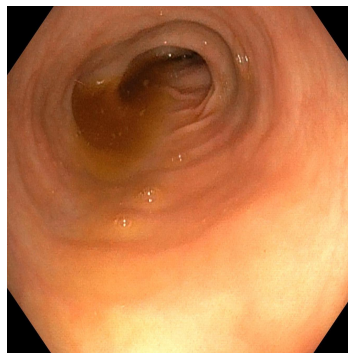

[5]



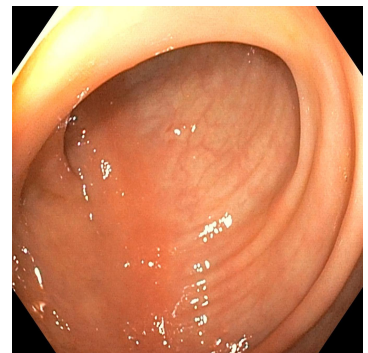

[6]



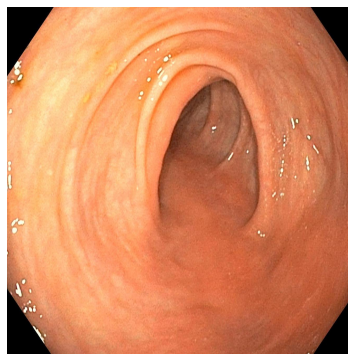

[7]



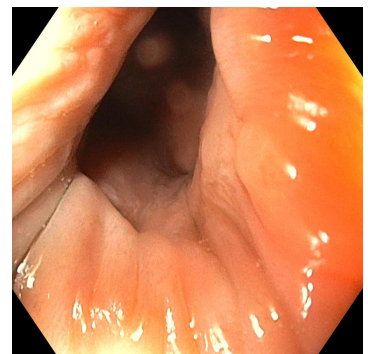

[8]

Signature

ณิชา ธีราน

พญ.ณิชา ธีราน

Reported by EndoCAPTURE