



โรงพยาบาลสมเด็จพระยุพราชนครไทย

เลขที่ 111 หมู่ 7 ถนนอุดรดำริห์ ตำบลนครไทย อำเภอ นครไทย
จังหวัดพิษณุโลก รหัสไปรษณีย์ 65120

HN : 68001698

Name : นางรติมา จันทะวงศ์

Gender : หญิง

Age : 56 ปี

Operation Date : 03-05-2568 (09:12:00)

โครงการคัดกรองมะเร็งลำไส้ (Colonoscopy Screening)

Screening Report (Colonoscopy)

ENDOSCOPIST

น.พ.ภูวพิศ พิศุกรฤา

ASSISTANTS

N/A

ATTENDENT

PATIENT IN: 09:11:56

OPERATION TIME : 09:12:00 - 09:34:51 (22
Minutes)

WITHDRAWAL TIME :

INSERTION TIME :

PLACE :

ENDOSCOPE USED : medica SN 00000 [medica]

BRIEF HISTORY : Positive FIT

INDICATION : Fit Positive

ANESTHESIA : IV sedation

MEDICATION : N/A

PRE-DIAGNOSTIC : Positive FIT

BOWEL PREPARATION : None

TECHNIQUE : None

FINDINGS:

Anal canal:	Internal hemorrhoids.
Rectum:	Normal
Sigmoid Colon:	Normal
Descending Colon:	Normal
Splenic flexure:	Normal
Transverse Colon:	There was a sessile polyp 2.5cm ion size, NICE type 2
Hepatic flexure:	Normal
Ascending Colon:	Normal
Appendiceal Orifice:	Normal
Cecum:	Normal
Terminal ileum:	Normal

POST-DIAGNOSTIC

K635 Colonic polyp

PROCEDURE

4542 Polypectomy

4836 EMR

4523 Colonoscopy

Hemoclip 3 pcs. EMR polypectomy at
transverse colon and 3 hemoclips were applied
post polypectomy

COMPLICATION : None Complication

ESTIMATED BLOOD LOSS : N/A

BLOOD TRANSFUSION : N/A

PLAN : N/A



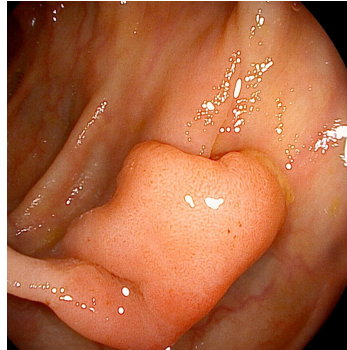

[1]Polyp at transverse colon



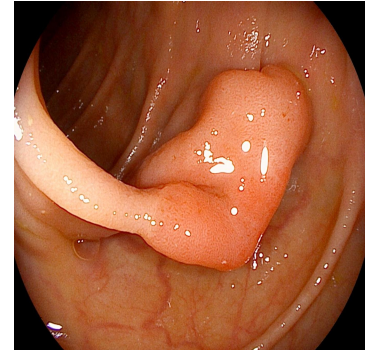

[2]Polyp at transverse colon



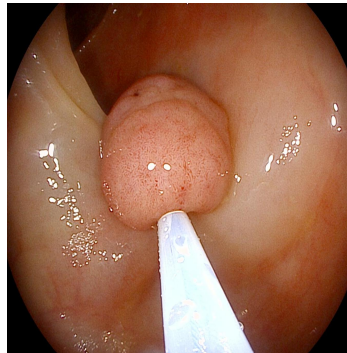

[3]Polyp at transverse colon



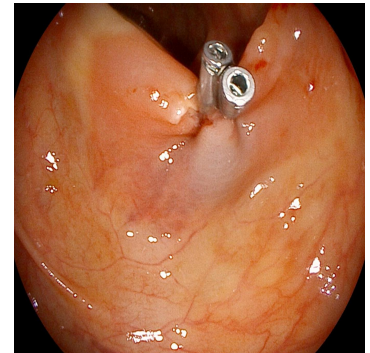

[4]Transverse colon S/P
polypectomy



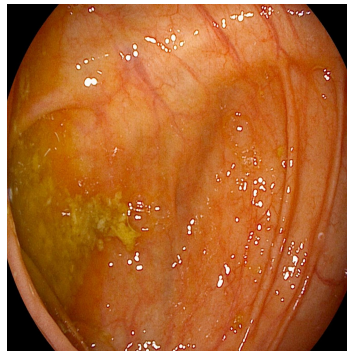

[5]Cecum



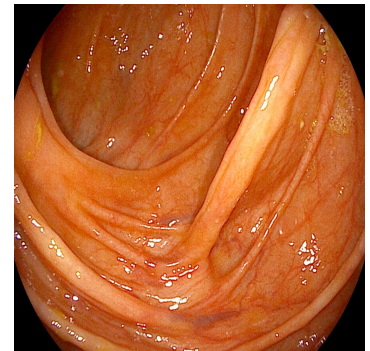

[6]Ascending Colon



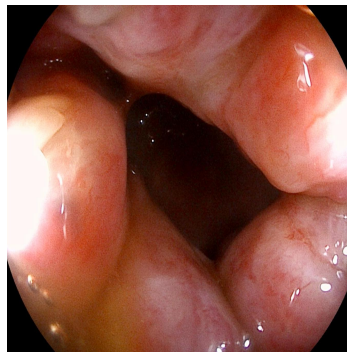

[7]Anal canal



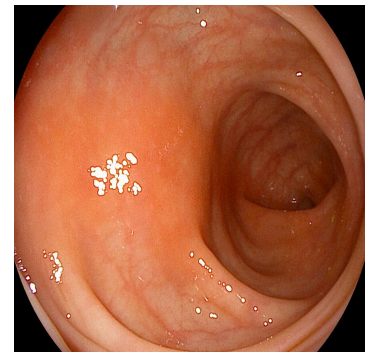

[8]Sigmoid Colon

Signature

น.พ.ภูวพิศ พิศุกรฤา

Reported by EndoCAPTURE