



โรงพยาบาลเฉลิมพระเกียรติสมเด็จพระเจ้า 100 ปี เมืองยาง  
222 ตำบล เมืองยาง อำเภอ เมืองยาง นครราชสีมา 30270

HN :

Name :

Gender : ไม่ระบุ

Operation Date : 30-05-2568 (09:41:23)

## โครงการคัดกรองมะเร็งลำไส้ (Colonoscopy Screening) Screening Report (Colonoscopy)

### ENDOSCOPIST

นพ.พัชร สอหรินทร์

### ASSISTANTS

N/A

### ATTENDENT

PATIENT IN: 09:41:23

OPERATION TIME : 09:41:23 - 09:50:18 ( 8 Minutes )

WITHDRAWAL TIME :

INSERTION TIME :

PLACE : Station 1

ENDOSCOPE USED : medica SN 00000 [medica]

BRIEF HISTORY :

INDICATION : Fit Positive

ANESTHESIA : N/A

MEDICATION : N/A

BOWEL PREPARATION : None

TECHNIQUE : None

### FINDINGS:

Anal canal:

Normal

Rectum:

Normal

Sigmoid Colon:

Normal

Descending Colon:

Normal

Splenic flexure:

Normal

Transverse Colon:

Normal

Hepatic flexure:

Normal

Ascending Colon:

polyp 0.5 cm

Appendiceal Orifice:

Normal

Cecum:

Normal

Terminal ileum:

N/A

### POST-DIAGNOSTIC

K635 Colonic polyp

### PROCEDURE

4523 Colonoscopy

4542 Polypectomy

COMPLICATION : None Complication

ESTIMATED BLOOD LOSS : N/A

BLOOD TRANSFUSION : N/A

PLAN : N/A



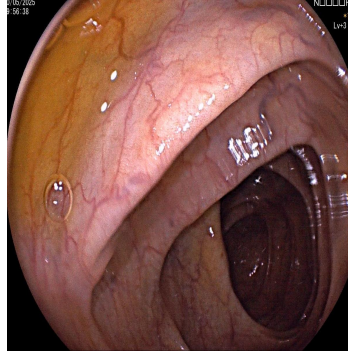

[1]



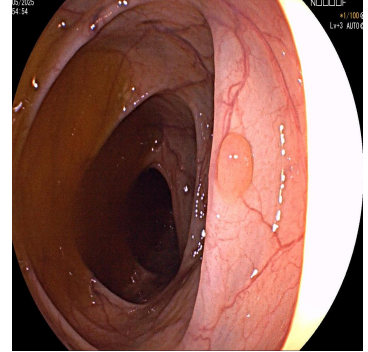

[2]



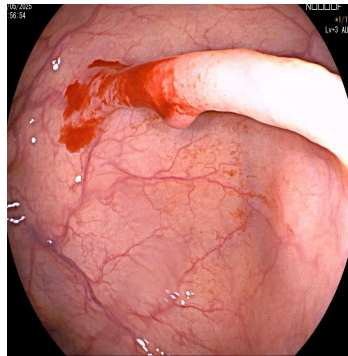

[3]



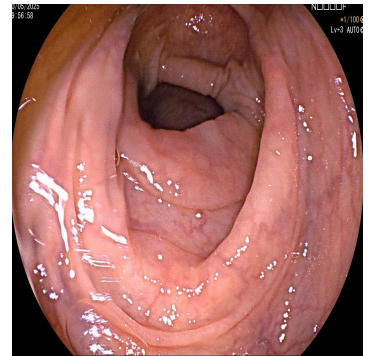

[4]



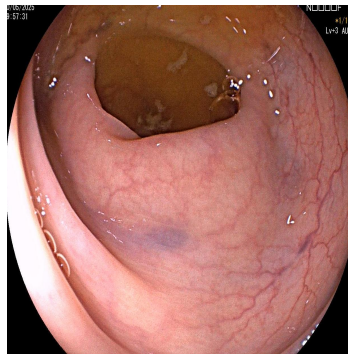

[5]



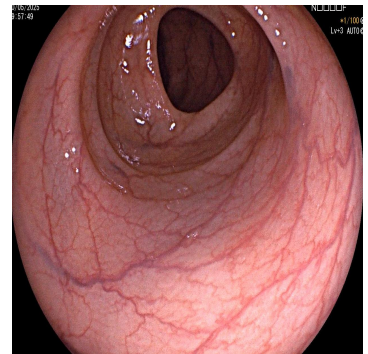

[6]



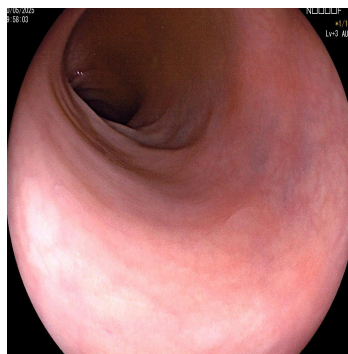

[7]



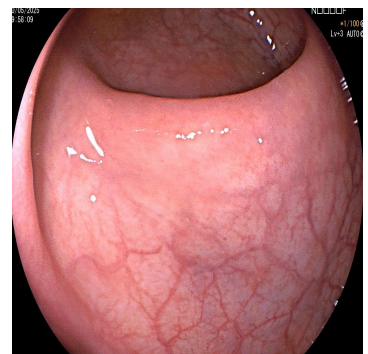

[8]

Signature

นพ.พัชร สอหรินทร์

Reported by EndoCAPTURE