



โรงพยาบาลเฉลิมพระเกียรติสมเด็จพระเจ้า 100 ปี เมืองยาง
222 ตำบล เมืองยาง อำเภอ เมืองยาง นครราชสีมา 30270

HN : 000003896

Name : นางแว่นใจ จันทรน็อก

Gender : หญิง

Operation Date : 30-05-2568 (11:27:45)

โครงการคัดกรองมะเร็งลำไส้ (Colonoscopy Screening) Screening Report (Colonoscopy)

ENDOSCOPIST

นพ.วัชรพงษ์ พิมพ์

ASSISTANTS

N/A

ATTENDENT

PATIENT IN: 11:27:45

OPERATION TIME : 11:27:45 - 11:37:53 (10
Minutes)

WITHDRAWAL TIME :

INSERTION TIME :

PLACE :

ENDOSCOPE USED : medica SN 00000 [medica]

BRIEF HISTORY :

INDICATION : CRC screening

ANESTHESIA : N/A

MEDICATION : N/A

BOWEL PREPARATION : Excellent

TECHNIQUE : None

FINDINGS:

Anal canal:	Normal
Rectum:	Normal
Sigmoid Colon:	Normal
Descending Colon:	Normal
Splenic flexure:	Normal
Transverse Colon:	Normal
Hepatic flexure:	Normal
Ascending Colon:	Normal
Appendiceal Orifice:	Normal
Cecum:	Normal
Terminal ileum:	Normal

POST-DIAGNOSTIC

Normal Colonoscopy

PROCEDURE

4523 Colonoscopy

COMPLICATION : No Immediate Complication

ESTIMATED BLOOD LOSS : N/A

BLOOD TRANSFUSION : N/A

PLAN : N/A



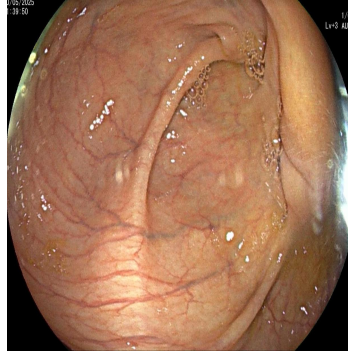

[1]



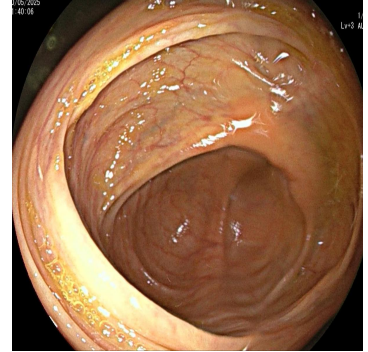

[2]



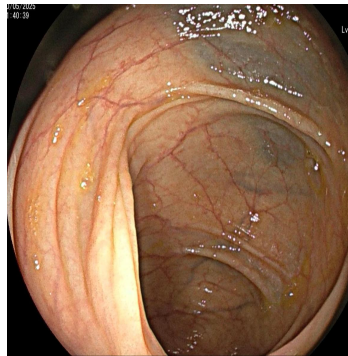

[3]



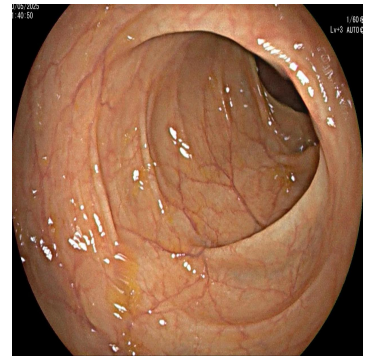

[4]



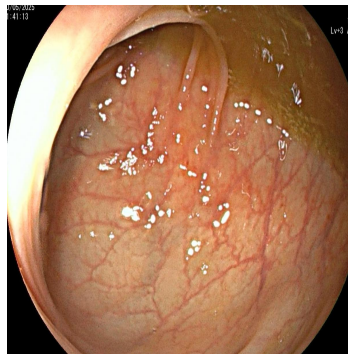

[5]



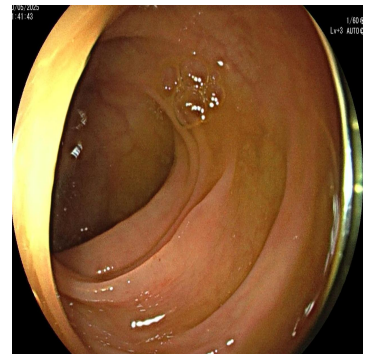

[6]



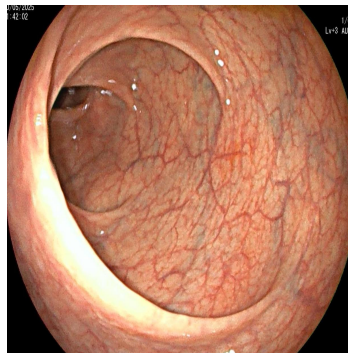

[7]



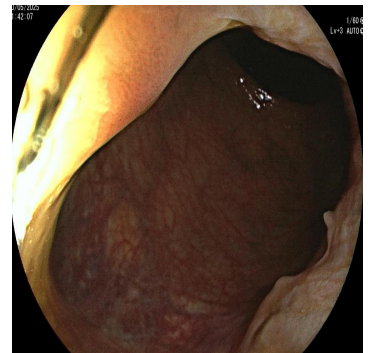

[8]

Signature

นพ.วัชรพงษ์ พิมพ์

Reported by EndoCAPTURE