



โรงพยาบาลเฉลิมพระเกียรติสมเด็จพระเจ้า 100 ปี เมืองยาง  
222 ตำบล เมืองยาง อำเภอ เมืองยาง นครราชสีมา 30270

HN : 000011136

Name : นางแฉะ แสนประสิทธิ์

Gender : หญิง

Age : 61 ปี

Operation Date : 29-05-2568 (10:10:50)

## โครงการคัดกรองมะเร็งลำไส้ (Colonoscopy Screening) Screening Report (Colonoscopy)

### ENDOSCOPIST

นพ.พัฒนา เป้าสาร

### ASSISTANTS

N/A

### ATTENDENT

PATIENT IN: 10:10:50

OPERATION TIME : 10:10:50 - 10:27:34 ( 16  
Minutes )

WITHDRAWAL TIME :

INSERTION TIME :

PLACE : Station02

ENDOSCOPE USED : medica SN 00000 [medica]

BRIEF HISTORY :

INDICATION : Fit Positive

ANESTHESIA : IV sedation

MEDICATION : N/A

BOWEL PREPARATION : Excellent

TECHNIQUE : None

FINDINGS:

|                      |        |
|----------------------|--------|
| Anal canal:          | Normal |
| Rectum:              | Normal |
| Sigmoid Colon:       | Normal |
| Descending Colon:    | Normal |
| Splenic flexure:     | Normal |
| Transverse Colon:    | Normal |
| Hepatic flexure:     | Normal |
| Ascending Colon:     | Normal |
| Appendiceal Orifice: | Normal |
| Cecum:               | Normal |
| Terminal ileum:      | Normal |

POST-DIAGNOSTIC

Normal Colonoscopy

PROCEDURE

COMPLICATION : None Complication

ESTIMATED BLOOD LOSS : N/A

BLOOD TRANSFUSION : N/A

PLAN : N/A



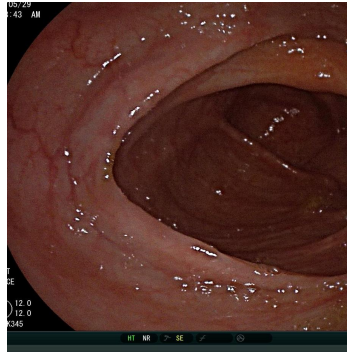

[1]



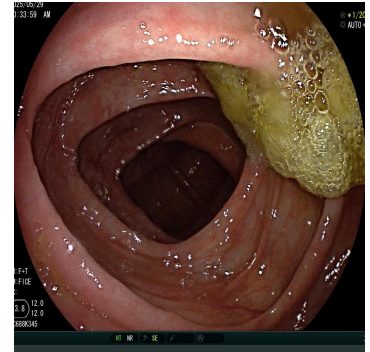

[2]



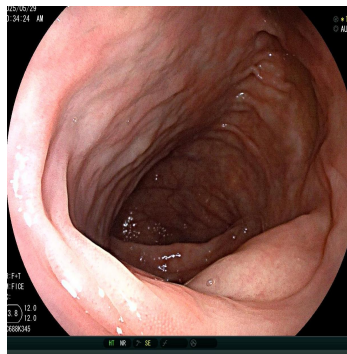

[3]



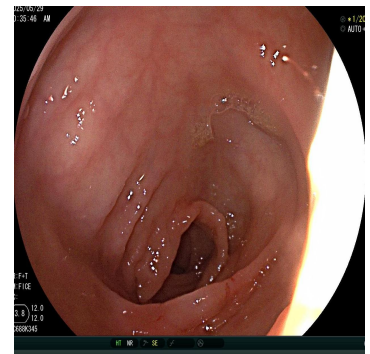

[4]



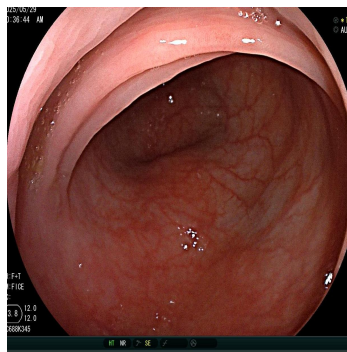

[5]



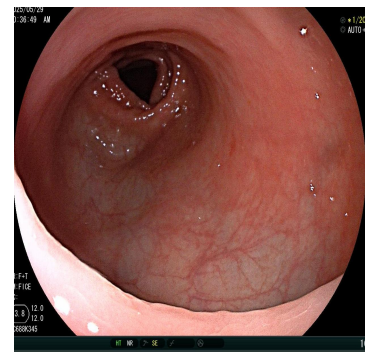

[6]



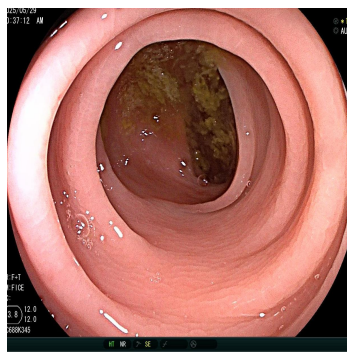

[7]



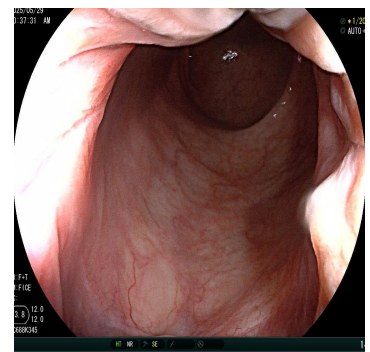

[8]

Signature \_\_\_\_\_ นพ.พัฒนา เป้าสาร

Reported by EndoCAPTURE