



โรงพยาบาลเฉลิมพระเกียรติสมเด็จพระเจ้า 100 ปี เมืองยาง  
222 ตำบล เมืองยาง อำเภอ เมืองยาง นครราชสีมา 30270

HN : 000017349

Name : นางรุจิ โตนิ

Gender : หญิง

Operation Date : 30-05-2568 (11:12:44)

## โครงการคัดกรองมะเร็งลำไส้ (Colonoscopy Screening) Screening Report (Colonoscopy)

### ENDOSCOPIST

นพ.ณัฐพงษ์ ศิริสูงเนิน

### ASSISTANTS

N/A

### ATTENDENT

PATIENT IN: 11:12:44

OPERATION TIME : 11:12:44 - 11:22:04 ( 9 Minutes )

WITHDRAWAL TIME :

INSERTION TIME :

PLACE : Station02

ENDOSCOPE USED : medica SN 00000 [medica]

BRIEF HISTORY :

INDICATION : Constipation

Fit Positive

ANESTHESIA : IV sedation

MEDICATION : N/A

BOWEL PREPARATION : Excellent

TECHNIQUE : None

FINDINGS:

|                      |                              |
|----------------------|------------------------------|
| Anal canal:          | Normal                       |
| Rectum:              | Normal                       |
| Sigmoid Colon:       | Multiple small diverticulums |
| Descending Colon:    | Normal                       |
| Splenic flexure:     | Normal                       |
| Transverse Colon:    | Normal                       |
| Hepatic flexure:     | Normal                       |
| Ascending Colon:     | Normal                       |
| Appendiceal Orifice: | Normal                       |
| Cecum:               | Normal                       |
| Terminal ileum:      | N/A                          |

POST-DIAGNOSTIC

Multiple small diverticulosis at sigmoid colon  
PROCEDURE

4523 Colonoscopy

COMPLICATION : None Complication

ESTIMATED BLOOD LOSS : N/A

BLOOD TRANSFUSION : N/A

PLAN : N/A



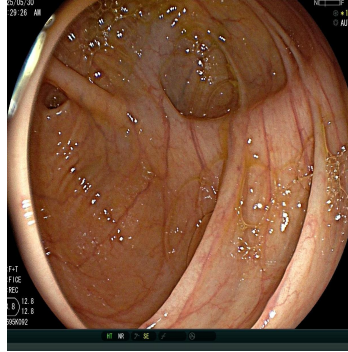

[1]



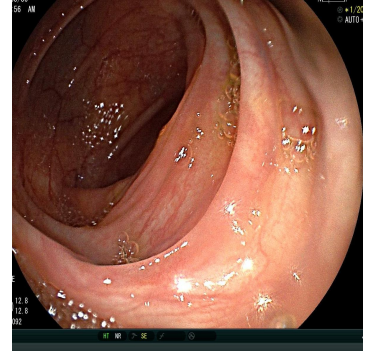

[2]



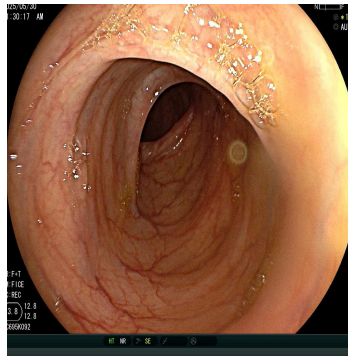

[3]



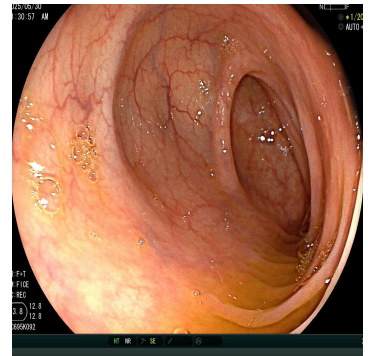

[4]



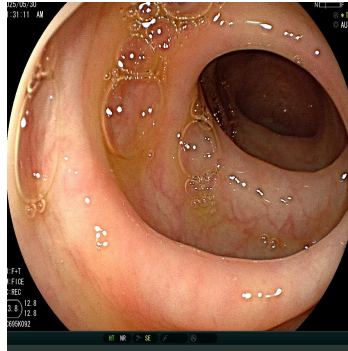

[5]



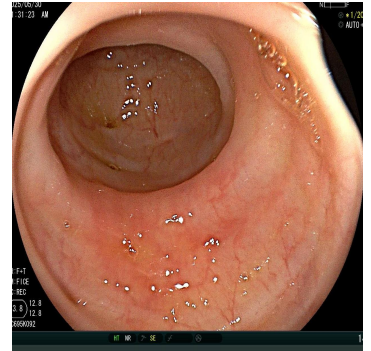

[6]



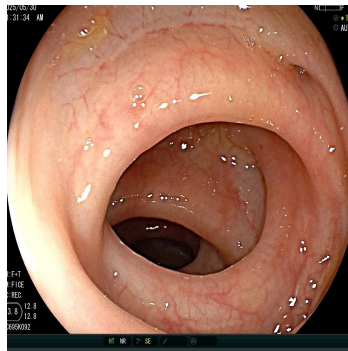

[7]



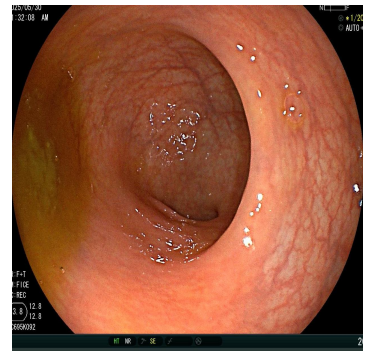

[8]

Signature \_\_\_\_\_ นพ.ณัฐพงษ์ ศิริสูงเนิน

Reported by EndoCAPTURE