

Image not found or type unknown

HN : 000024158

Name : นายบุญธรรม พลทองมาก

Gender : ชาย

Age : 56 ปี

Operation Date : 30-05-2568 (11:40:22)

โครงการคัดกรองมะเร็งลำไส้ (Colonoscopy Screening)

Screening Report (Colonoscopy)

ENDOSCOPIST

นพ.วัชรพงษ์ พิณพาท

ASSISTANTS

2 wk for patho

ATTENDENT

PATIENT IN: 11:40:22

OPERATION TIME : 11:40:22 - 11:58:18 (17 Minutes)

WITHDRAWAL TIME :

INSERTION TIME :

PLACE :

ENDOSCOPE USED : medica SN 00000 [medica]

BRIEF HISTORY :

INDICATION : CRC screening

ANESTHESIA : IV sedation

MEDICATION : N/A

BOWEL PREPARATION : Excellent

TECHNIQUE : None

FINDINGS:

Anal canal:

Normal

Rectum:

Pedunculated polyp at 20 cm from AV

Sigmoid Colon:

Normal

Descending Colon:

Normal

Splenic flexure:

Normal

Transverse Colon:

Normal

Hepatic flexure:

Normal

Ascending Colon:

Normal

Appendiceal Orifice:

Normal

Cecum:

Normal

Terminal ileum:

N/A

POST-DIAGNOSTIC

K621 Rectal polyp

PROCEDURE

4542 Polypectomy

COMPLICATION : No Immediate Complication

ESTIMATED BLOOD LOSS : N/A

BLOOD TRANSFUSION : N/A

PLAN : N/A



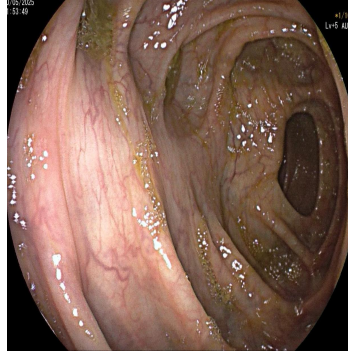

[1]



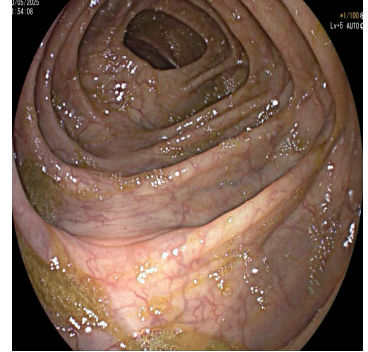

[2]



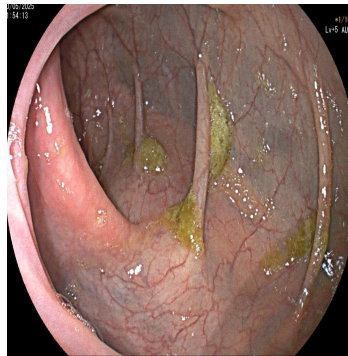

[3]



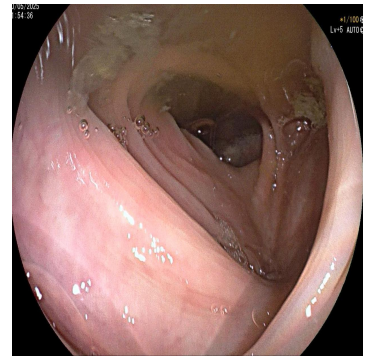

[4]



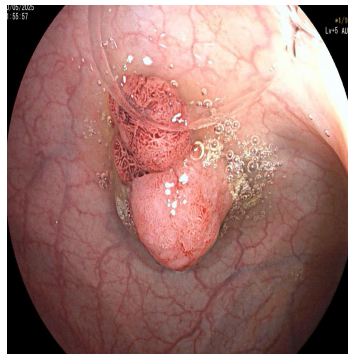

[5]Rectum



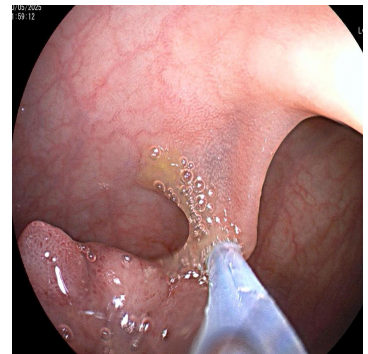

[6]



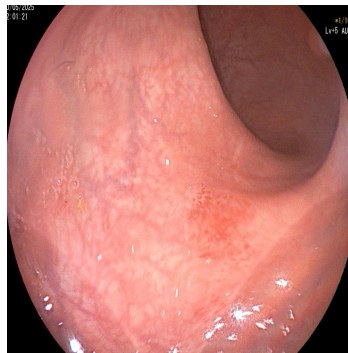

[7]



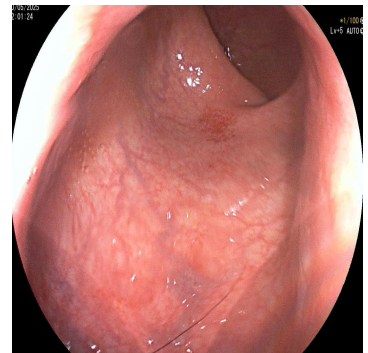

[8]

Signature

[Signature]

นพ.วัชรพงษ์ พิณพาท

Reported by EndoCAPTURE