



โครงการคัดกรองมะเร็งลำไส้ (Colonoscopy Screening)
Screening Report (Colonoscopy)

ENDOSCOPIST

พ.พ.พัชร สอหรินทร์

ASSISTANTS

N/A

ATTENDENT

PATIENT IN: 08:55:15

OPERATION TIME : 08:55:15 - 09:04:55 (9 Minutes)

WITHDRAWAL TIME :

INSERTION TIME :

PLACE :

ENDOSCOPE USED : medica SN 00000 [medica]

BRIEF HISTORY :

INDICATION : Fit Positive

ANESTHESIA : N/A

MEDICATION : N/A

BOWEL PREPARATION : None

TECHNIQUE : None

FINDINGS:

Anal canal:	Normal
Rectum:	Normal
Sigmoid Colon:	Normal
Descending Colon:	Normal
Splenic flexure:	Normal
Transverse Colon:	Normal
Hepatic flexure:	Normal
Ascending Colon:	Normal
Appendiceal Orifice:	Normal
Cecum:	Normal
Terminal ileum:	Normal

POST-DIAGNOSTIC

Normal Colonoscopy

PROCEDURE

COMPLICATION : No Immediate Complication

ESTIMATED BLOOD LOSS : N/A

BLOOD TRANSFUSION : N/A

PLAN : N/A

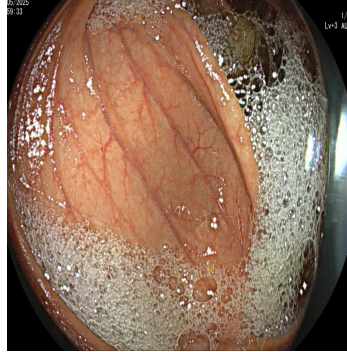

[1]

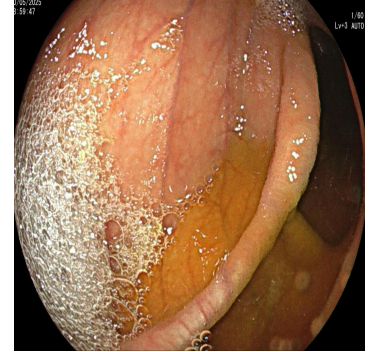

[2]

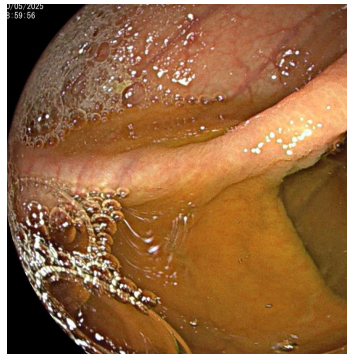

[3]

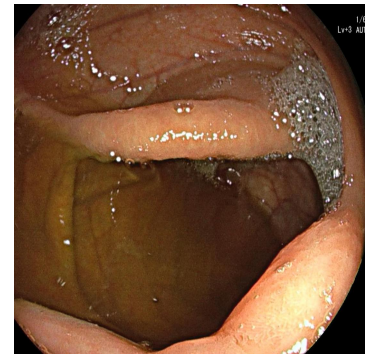

[4]

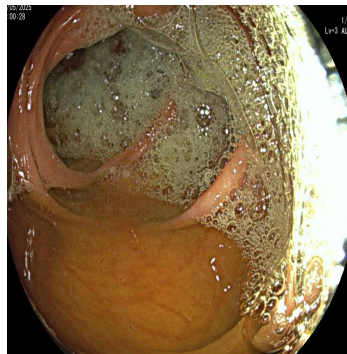

[5]

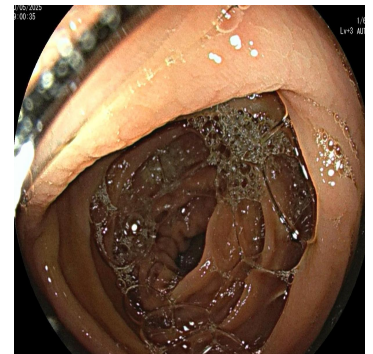

[6]

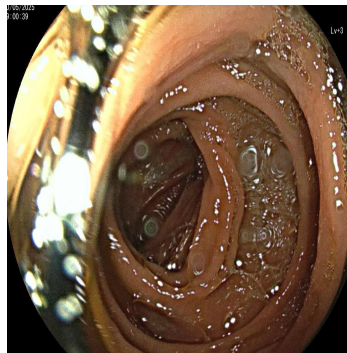

[7]

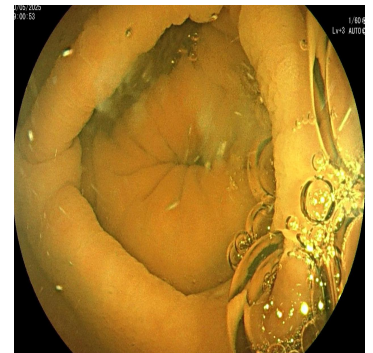

[8]

Signature

พ.พ.พัชร สอหรินทร์

Reported by EndoCAPTURE



โครงการคัดกรองมะเร็งลำไส้ (Colonoscopy Screening)
Screening Report (Colonoscopy)

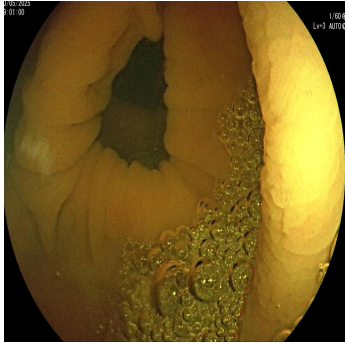

[9]

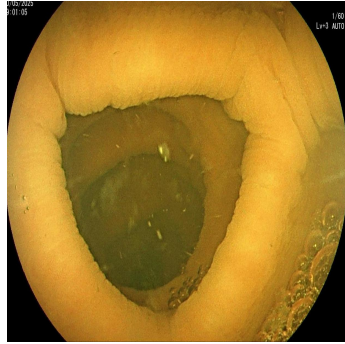

[10]

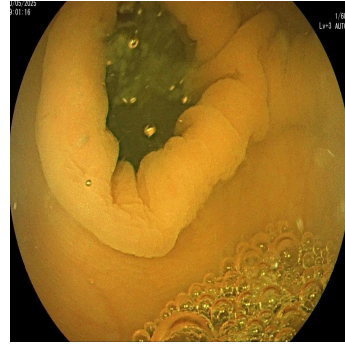

[11]

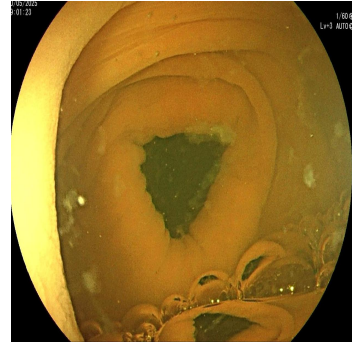

[12]

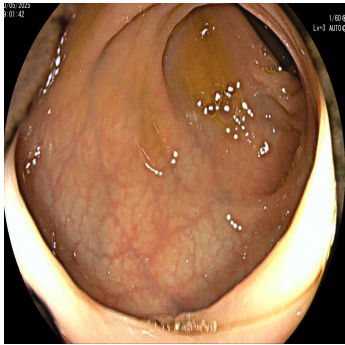

[13]

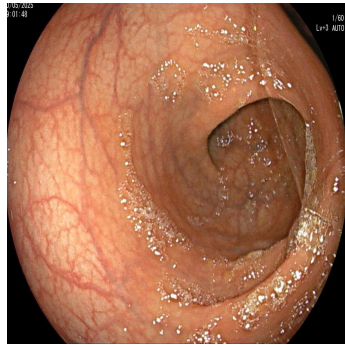

[14]

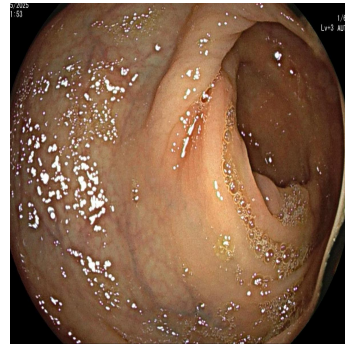

[15]

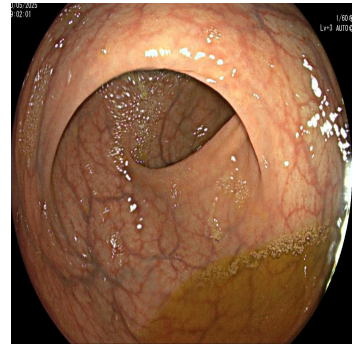

[16]

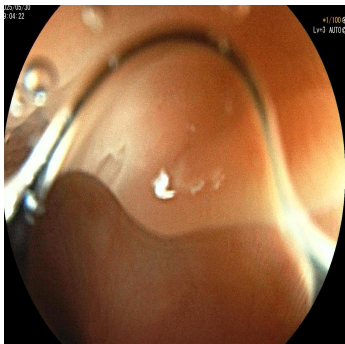

[17]

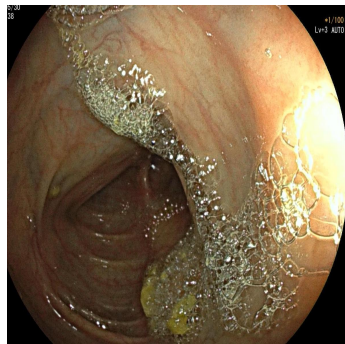

[18]

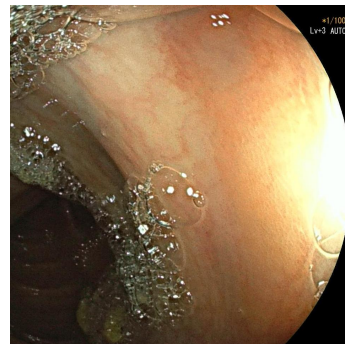

[19]

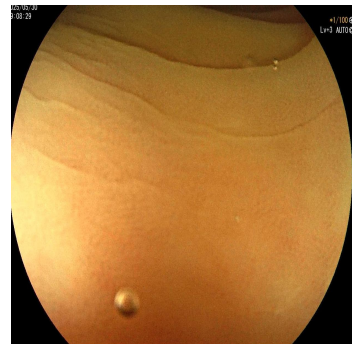

[20]

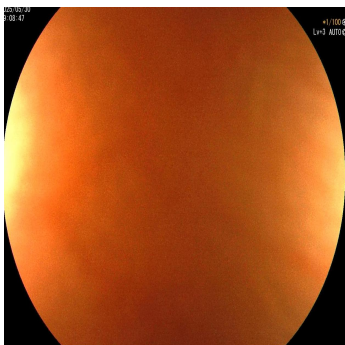

[21]

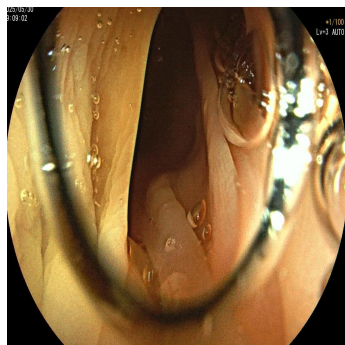

[22]

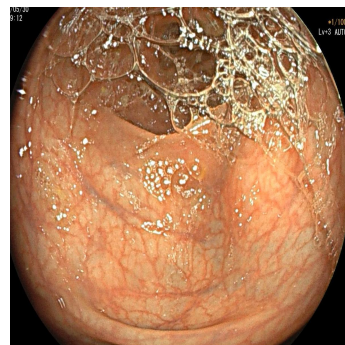

[23]

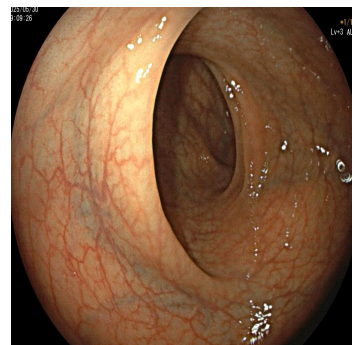

[24]



โรงพยาบาลเฉลิมพระเกียรติสมเด็จพระเจ้า 100 ปี เมืองยาง
222 ตำบล เมืองยาง อำเภอ เมืองยาง นครราชสีมา 30270

HN : 000032120

Name : นางพิลาวัลย์ อุดมแก้ว

Gender : หญิง

Age : 56 ปี

Operation Date : 30-05-2568 (08:55:15)

โครงการคัดกรองมะเร็งลำไส้ (Colonoscopy Screening)
Screening Report (Colonoscopy)

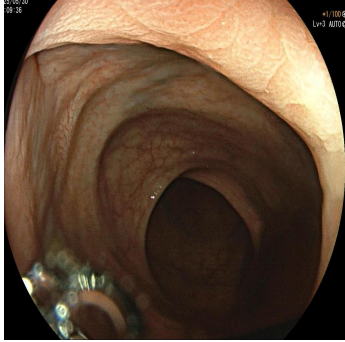

[25]

Signature

พ.พิจร สอหริณธ์

Reported by EndoCAPTURE