



โครงการคัดกรองมะเร็งลำไส้ (Colonoscopy Screening)
Screening Report (Colonoscopy)

ENDOSCOPIST

พ.พ.พัชร ฮอห์นรินทร์

ASSISTANTS

N/A

ATTENDENT

PATIENT IN: -
OPERATION TIME: -
WITHDRAWAL TIME: -
INSERTION TIME: -
PLACE:
ENDOSCOPE USED:
BRIEF HISTORY:
INDICATION: CRC screening
ANESTHESIA: IV sedation
MEDICATION: N/A
BOWEL PREPARATION: Good
TECHNIQUE: None
FINDINGS:

Anal canal:	Normal
Rectum:	Normal
Sigmoid Colon:	Normal
Descending Colon:	Normal
Splenic flexure:	Normal
Transverse Colon:	Normal
Hepatic flexure:	Normal
Ascending Colon:	Normal
Appendiceal Orifice:	Normal
Cecum:	Normal
Terminal ileum:	Normal

POST-DIAGNOSTIC
Normal Colonoscopy
PROCEDURE
4523 Colonoscopy

COMPLICATION: None Complication
ESTIMATED BLOOD LOSS: N/A
BLOOD TRANSFUSION: N/A
PLAN: N/A

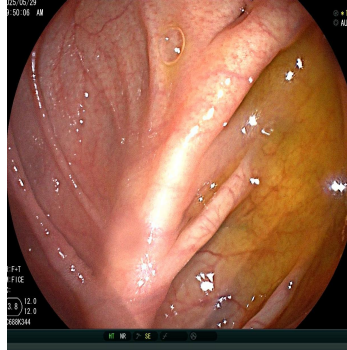

[1]

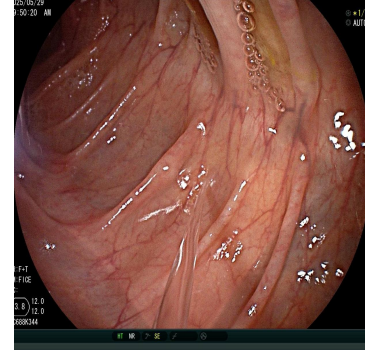

[2]

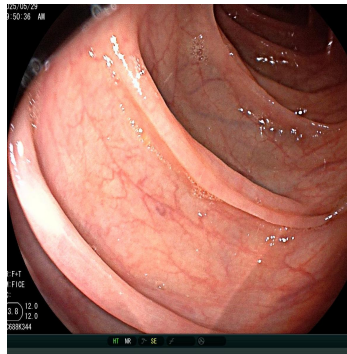

[3]

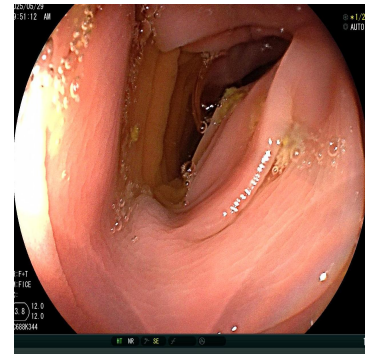

[4]

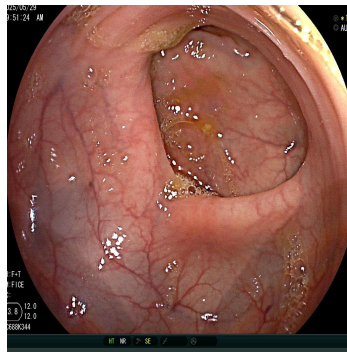

[5]

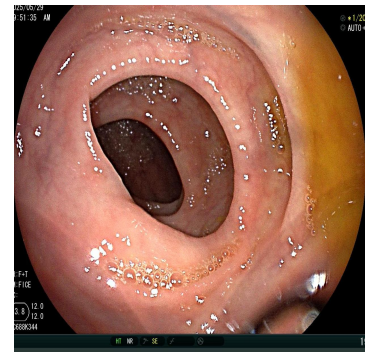

[6]

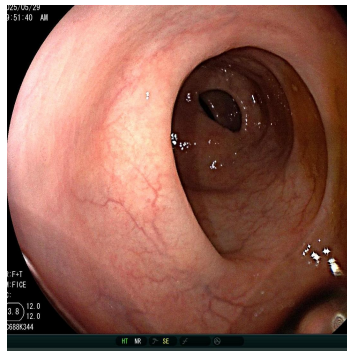

[7]

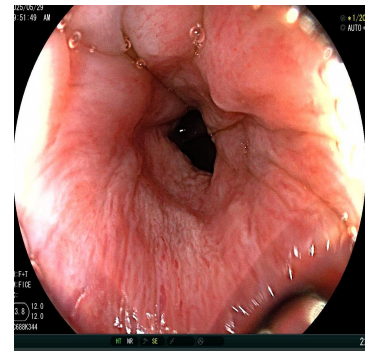

[8]