



โรงพยาบาลวชิรรมารมี

HN : 0000596

AN :

1 หมู่ที่ 13 ตำบล บ้านนา อำเภอลำลูกกา จังหวัดปทุมธานี  
พ.ร.บ. 66140

Name : นายพาทอง โตเมศ  
Age : 01-01-1964 ( 61 ปี )

Gender: Male  
Location :

โครงการคัดกรองมะเร็งลำไส้  
(Colonoscopy Screening)

Operation Date : 27-03-2568 13:57:25  
Treatment Coverage :

Screening Report (Colonoscopy)

ENDOSCOPIST

ASSISTANTS

ATTENDENT

นพ.ร.วิน ชาญมนต์ธี

N/A

PATIENT IN: 13:57:25

OPERATION TIME : 13:57:25 - 14:08:15 ( 10 Minutes )

WITHDRAWAL TIME : - 14:08:15 (848 Minutes)

INSERTION TIME : 13:57:25 - 00000000 ( 837 Minutes )

PLACE : Station02

ENDOSCOPE USED : medica SN 00000 [medica]

BRIEF HISTORY : FIT test positive

INDICATION : CRC screening

ANESTHESIA : IV sedation

MEDICATION : N/A

PRE-DIAGNOSTIC : FIT test positive

BOWEL PREPARATION : Fair

TECHNIQUE : None

FINDINGS:

|                      |        |
|----------------------|--------|
| Anal canal:          | Normal |
| Rectum:              | Normal |
| Sigmoid Colon:       | Normal |
| Descending Colon:    | Normal |
| Splenic flexure:     | Normal |
| Transverse Colon:    | Normal |
| Hepatic flexure:     | Normal |
| Ascending Colon:     | Normal |
| Appendiceal Orifice: | Normal |
| Cecum:               | Normal |
| Terminal ileum:      | Normal |

POST-DIAGNOSTIC

Normal Colonoscopy

PROCEDURE

None Other Procedure

COMPLICATION : None Complication

ESTIMATED BLOOD LOSS : N/A

BLOOD TRANSFUSION : N/A

PLAN : N/A



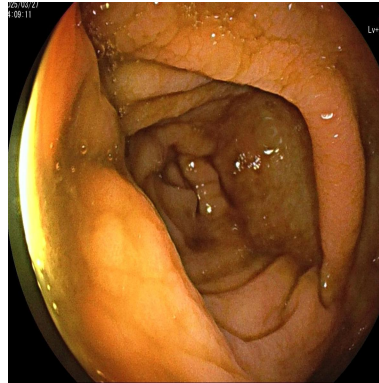

[1]Cecum



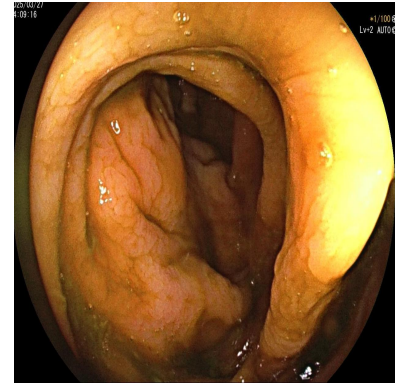

[2]Transverse Colon



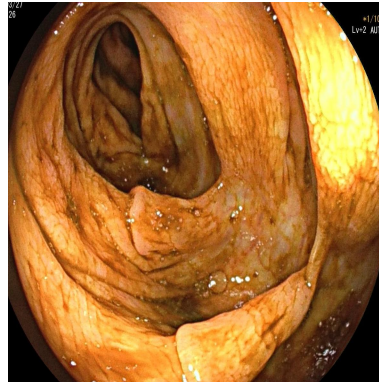

[3]Transverse Colon



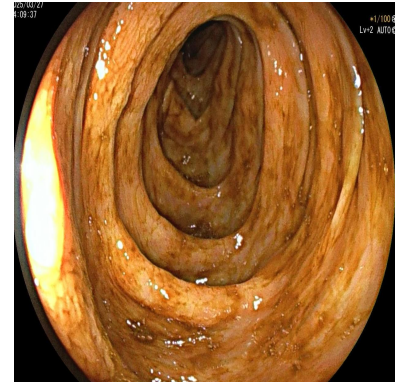

[4]Transverse Colon



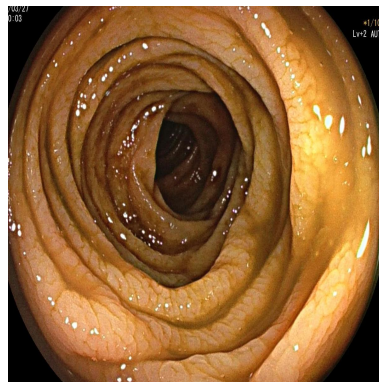

[5]Descending Colon



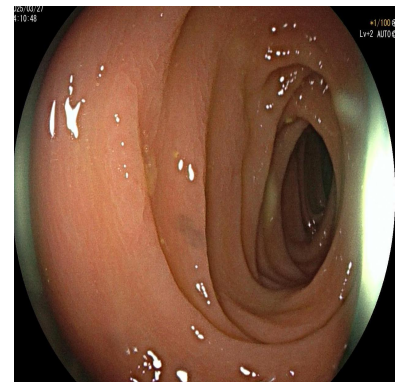

[6]Sigmoid Colon



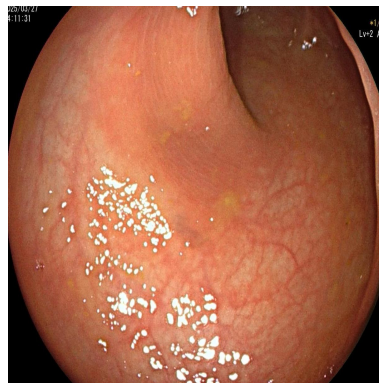

[7]Rectum



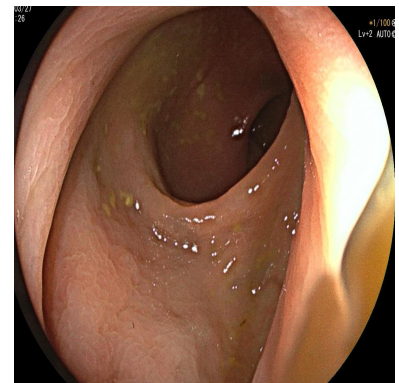

[8]Rectum

Signature

ร.วิน

นพ.ร.วิน ชาญมนต์ธี

Reported by EndoCAPTURE