



โรงพยาบาลวชิรสารมี

HN : 0001104

AN :

1 หมู่ที่ 13 ตำบล บ้านนา อำเภอลำลูกเกด  
พิจิตร 66140

Name : นางจำเนียรสุข นาคเกิด

Gender: Female

Age : 01-01-1973 ( 52 ปี )

Location :

โครงการคัดกรองมะเร็งลำไส้

Operation Date : 27-03-2568 14:11:30

(Colonoscopy Screening)

Treatment Coverage :

Screening Report (Colonoscopy)

#### ENDOSCOPIST

นพ.ร.วิน ชาญมนตรี

#### ASSISTANTS

N/A

#### ATTENDENT

PATIENT IN: 14:11:30

OPERATION TIME : 14:11:30 - 14:52:28 ( 40 Minutes )

WITHDRAWAL TIME : - 14:52:28 (892 Minutes)

INSERTION TIME : 14:11:30 - 00000000 ( 851 Minutes )

PLACE : Station02

ENDOSCOPE USED : medica SN 00000 [medica]

BRIEF HISTORY : FIT test positive

INDICATION : CRC screening

ANESTHESIA : IV sedation

MEDICATION : Propofol 120 mg.

Diazepam 1 mg.

Fentanyl 50 mcg.

PRE-DIAGNOSTIC : FIT test positive

BOWEL PREPARATION : Good

TECHNIQUE : None

#### FINDINGS:

|                      |        |
|----------------------|--------|
| Anal canal:          | Normal |
| Rectum:              | Normal |
| Sigmoid Colon:       | Normal |
| Descending Colon:    | Normal |
| Splenic flexure:     | Normal |
| Transverse Colon:    | Normal |
| Hepatic flexure:     | Normal |
| Ascending Colon:     | Normal |
| Appendiceal Orifice: | Normal |
| Cecum:               | Normal |
| Terminal ileum:      | Normal |

#### POST-DIAGNOSTIC

Normal Colonoscopy

#### PROCEDURE

4523 Colonoscopy

COMPLICATION : None Complication

ESTIMATED BLOOD LOSS : N/A

BLOOD TRANSFUSION : N/A

PLAN : N/A



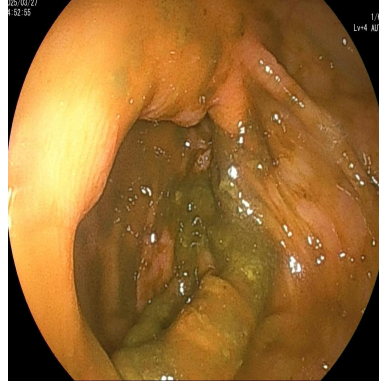

[1]Cecum



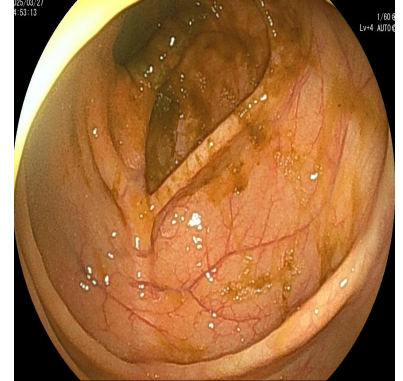

[2]Ascending Colon



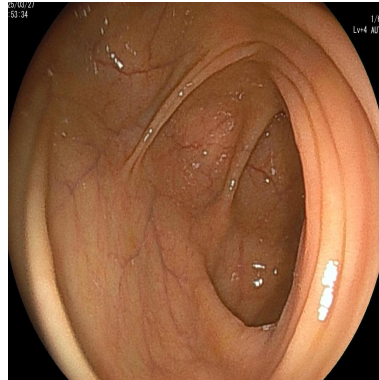

[3]Transverse Colon



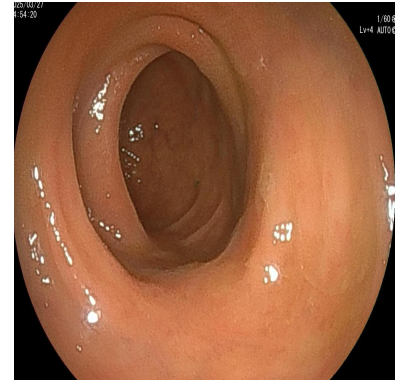

[4]Descending Colon



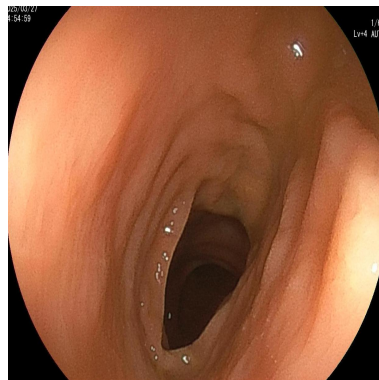

[5]Descending Colon



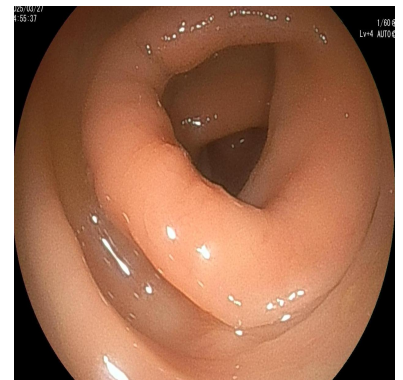

[6]Sigmoid Colon



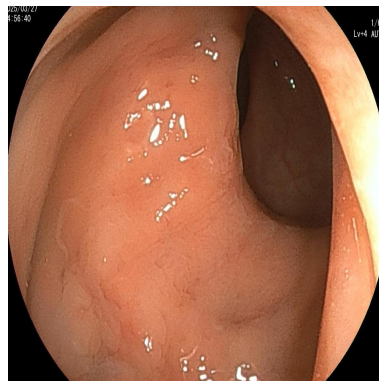

[7]Rectum



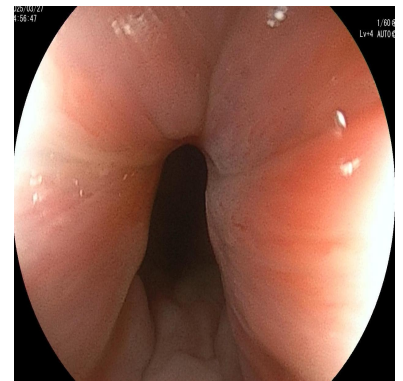

[8]Anal canal

Signature

ร.วิน

นพ.ร.วิน ชาญมนตรี

Reported by EndoCAPTURE