



โรงพยาบาลวชิรรมารมี

HN : 0001989

AN :

1 หมู่ที่ 13 ตำบล บ้านนา อำเภอลำลูกกา จังหวัดปทุมธานี
พิจิตร 66140

Name : นายเทพ อันอินทร์
Age : 01-01-1970 (55 ปี)

Gender: Male
Location :

โครงการคัดกรองมะเร็งลำไส้
(Colonoscopy Screening)

Operation Date : 27-03-2568 14:40:02
Treatment Coverage :

Screening Report (Colonoscopy)

ENDOSCOPIST

ASSISTANTS

ATTENDENT

พญ.อิชฎาพร พานเทียน

N/A

PATIENT IN: 14:40:02

OPERATION TIME : 14:40:02 - 15:10:49 (30 Minutes)

WITHDRAWAL TIME : - 15:10:49 (910 Minutes)

INSERTION TIME : 14:40:02 - 00000000 (880 Minutes)

PLACE : Station 1

ENDOSCOPE USED : medica SN 00000 [medica]

BRIEF HISTORY : FIT test +

INDICATION : CRC screening

ANESTHESIA : IV sedation

MEDICATION : Propofol 40 mg.
Dormicum 1.5 mg.
Fentanyl 25 mcg.

PRE-DIAGNOSTIC : FIT test +

BOWEL PREPARATION : Good swiff

TECHNIQUE : CO2 Sufflation

FINDINGS:

Anal canal:

Normal

Rectum:

Polyp 0.8 cm >
Polypectomy

Sigmoid Colon:

Normal

Descending Colon:

Normal

Splenic flexure:

Polyp 0.5 cm >
polypectomy

Transverse Colon:

Normal

Hepatic flexure:

Normal

Ascending Colon:

Normal

Appendiceal Orifice:

Normal

Cecum:

Normal

Terminal ileum:

Normal

POST-DIAGNOSTIC

K635 Colonic polyp

PROCEDURE

4523 Colonoscopy

4542 Polypectomy

Adrenalin injection 2 ml.

COMPLICATION : No Immediate Complication

ESTIMATED BLOOD LOSS : N/A

BLOOD TRANSFUSION : N/A

PLAN : N/A



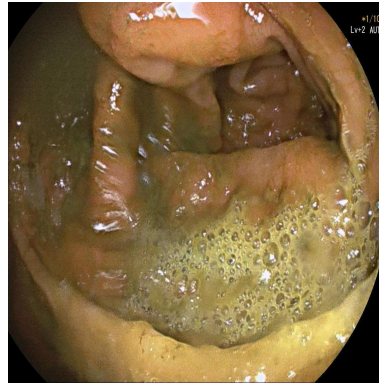

[1]Cecum



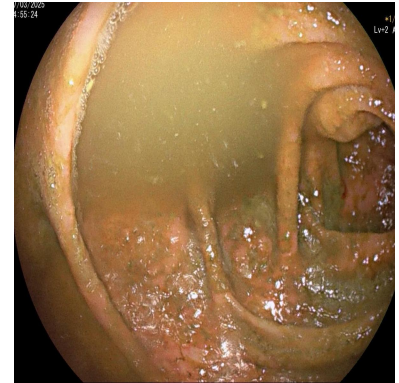

[2]Ascending Colon



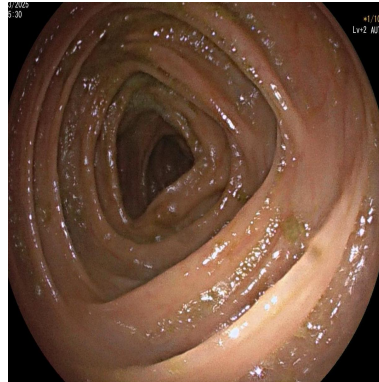

[3]Transverse Colon



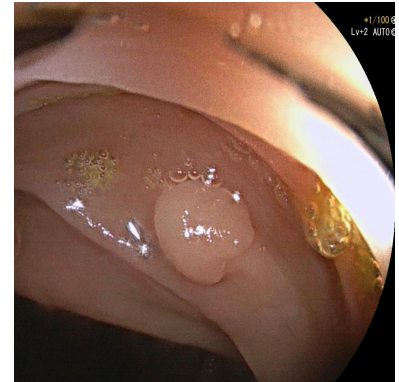

[4]Splenic flexure



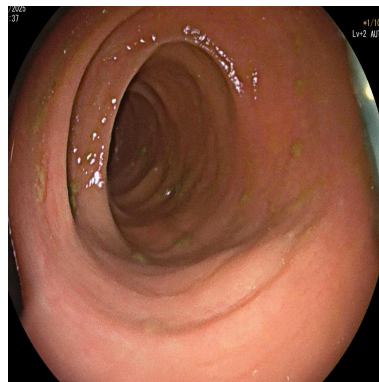

[5]Descending Colon



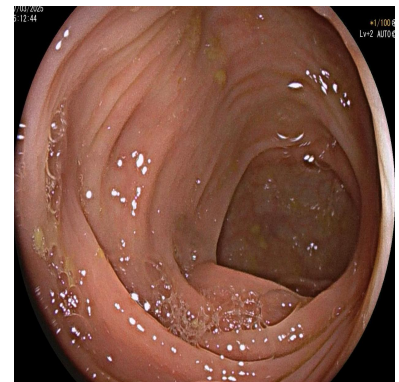

[6]Sigmoid Colon



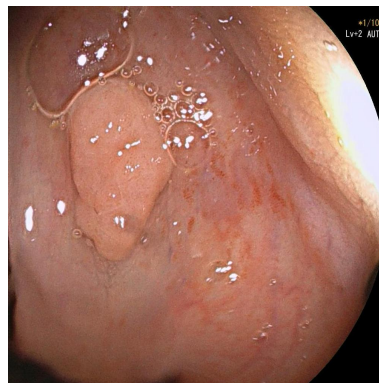

[7]Rectum



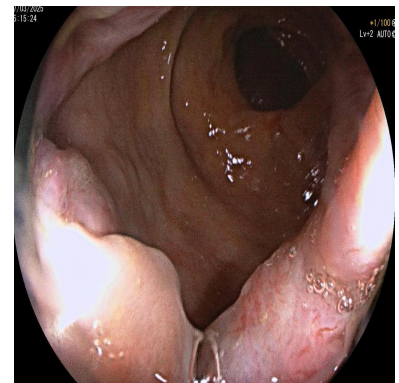

[8]Anal canal

Signature

พญ.อิชฎาพร พานเทียน

Reported by EndoCAPTURE