



โรงพยาบาลวชิรารมี

HN : 0002864

AN :

1 หมู่ที่ 13 ตำบล บ้านนา อำเภอลำลูกกา จังหวัดปทุมธานี
พ.จ.ร. 66140

Name : นางฉม จันทร์
Age : 01-01-1951 (74 ปี)

Gender: Female
Location :

โครงการคัดกรองมะเร็งลำไส้
(Colonoscopy Screening)

Operation Date : 27-03-2568 08:38:10
Treatment Coverage :

Screening Report (Colonoscopy)

ENDOSCOPIST

ASSISTANTS

ATTENDENT

นพ.ประทีป จันทรสิงห์

N/A

PATIENT IN: 08:38:10

OPERATION TIME : 08:38:10 - 09:06:06 (27 Minutes)

WITHDRAWAL TIME : - 09:06:06 (546 Minutes)

INSERTION TIME : 08:38:10 - 00000000 (518 Minutes)

PLACE : Station02

ENDOSCOPE USED : medica SN 00000 [medica]

BRIEF HISTORY : กินไม่ได้

INDICATION : Fit Positive

ANESTHESIA : IV sedation

MEDICATION : Propofol 80 mg.

Dormicum 1 mg.

Fentanyl 25 mcg.

PRE-DIAGNOSTIC :

BOWEL PREPARATION : Excellent

TECHNIQUE : None

FINDINGS:

Anal canal:	Normal
Rectum:	Normal
Sigmoid Colon:	large polyp 2 cm with multiple diverticulum
Descending Colon:	Normal
Splenic flexure:	Normal
Transverse Colon:	Normal
Hepatic flexure:	Normal
Ascending Colon:	Normal
Appendiceal Orifice:	Normal
Cecum:	Normal
Terminal ileum:	Normal

POST-DIAGNOSTIC

C180 CA Cecum

PROCEDURE

4542 Polypectomy

4523 Colonoscopy

SPECIMEN : polyp 1 Bottle

COMPLICATION : No Immediate Complication

ESTIMATED BLOOD LOSS : N/A

BLOOD TRANSFUSION : N/A

PLAN : N/A



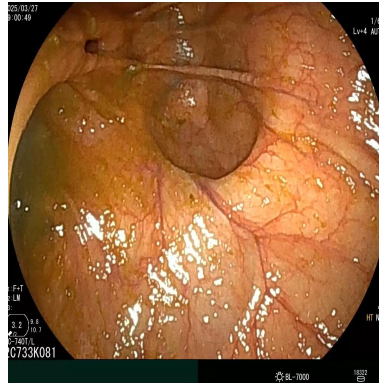

[1]



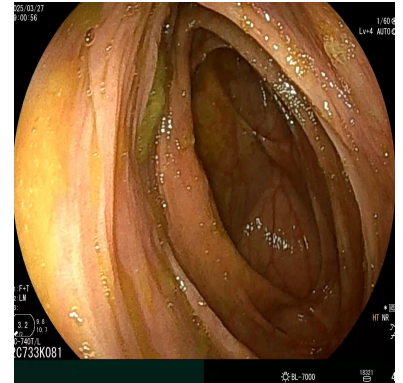

[2]



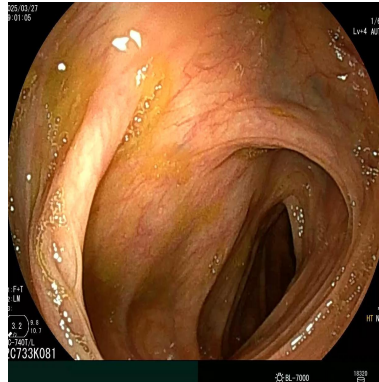

[3]



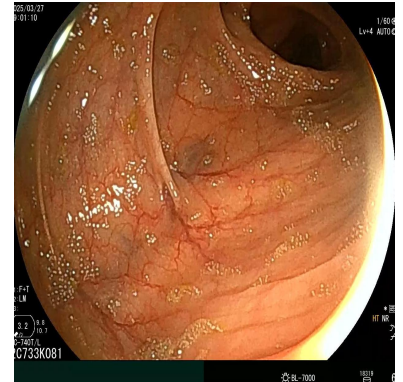

[4]



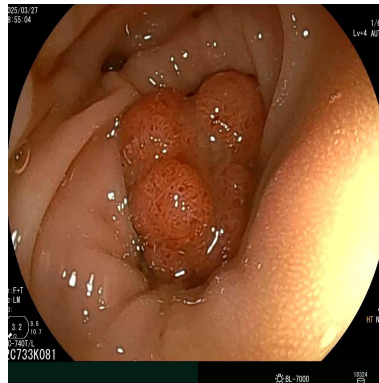

[5] Sigmoid Colon



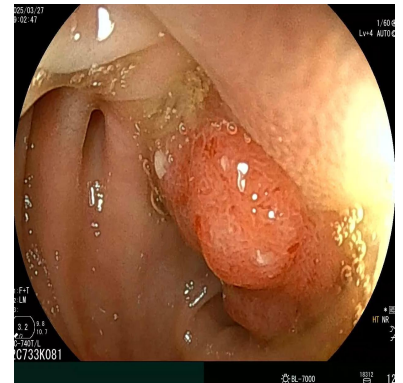

[6]



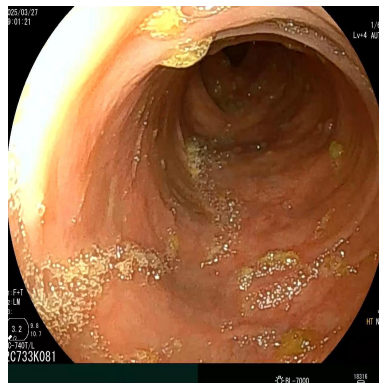

[7]



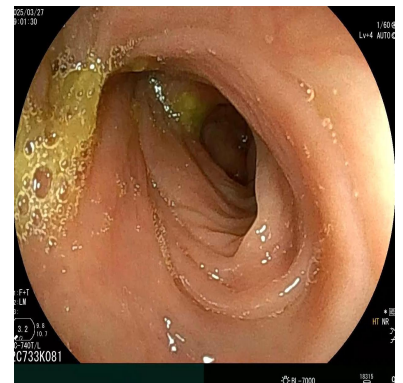

[8]

Signature _____ นพ.ประทีป จันทรสิงห์

Reported by EndoCAPTURE