



โรงพยาบาลวชิรรมารมี

HN : 0003580

AN :

1 หมู่ที่ 13 ตำบล บ้านนา อำเภอสว่างแดนดิน
พิจิตร 66140

Name : นายประมวน นาคราช

Gender: Male

Age : 01-01-1961 (64 ปี)

Location :

โครงการคัดกรองมะเร็งลำไส้

Operation Date : 27-03-2568 13:44:38

(Colonoscopy Screening)

Treatment Coverage :

Screening Report (Colonoscopy)

ENDOSCOPIST

นพ.ปวีร ทองอาจรณ์

ASSISTANTS

N/A

ATTENDENT

PATIENT IN: 13:44:38

OPERATION TIME : 13:44:38 - 13:54:03 (9 Minutes)

WITHDRAWAL TIME : - 13:54:03 (834 Minutes)

INSERTION TIME : 13:44:38 - 00000000 (824 Minutes)

PLACE : Station02

ENDOSCOPE USED : medica SN 00000 [medica]

BRIEF HISTORY : Fit Positive

INDICATION : Fit Positive

ANESTHESIA : IV sedation

MEDICATION : Propofol 50 mg.
Dormicum 1 mg.
Fentanyl 50 mcg.

PRE-DIAGNOSTIC : Fit Positive

BOWEL PREPARATION : Poor

TECHNIQUE : None

FINDINGS:

Anal canal:	Normal
Rectum:	Normal
Sigmoid Colon:	Normal
Descending Colon:	Normal
Splenic flexure:	Normal
Transverse Colon:	Normal
Hepatic flexure:	Normal
Ascending Colon:	Normal
Appendiceal Orifice:	Normal
Cecum:	Normal
Terminal ileum:	Normal

POST-DIAGNOSTIC

Normal Colonoscopy

PROCEDURE

4523 Colonoscopy

COMPLICATION : No Immediate Complication

ESTIMATED BLOOD LOSS : N/A

BLOOD TRANSFUSION : N/A

PLAN : N/A



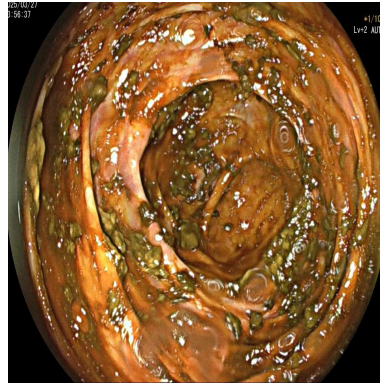

[1]



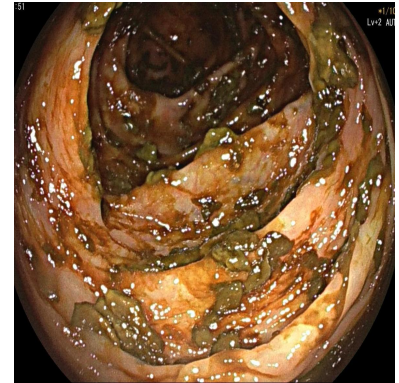

[2]



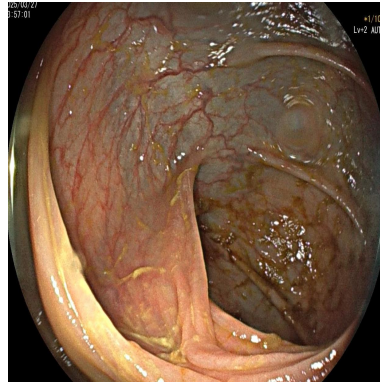

[3]



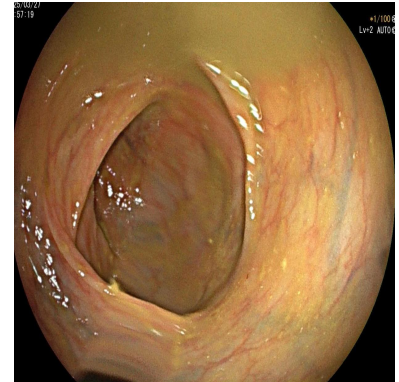

[4]



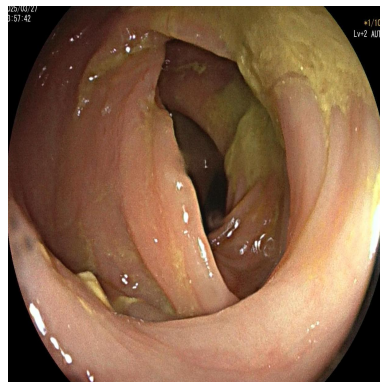

[5]



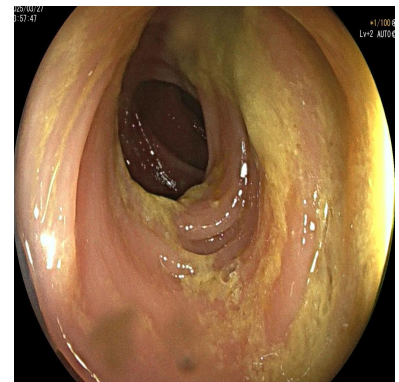

[6]



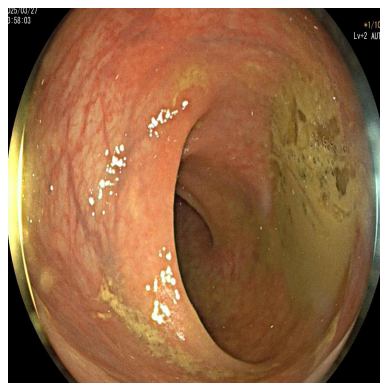

[7]



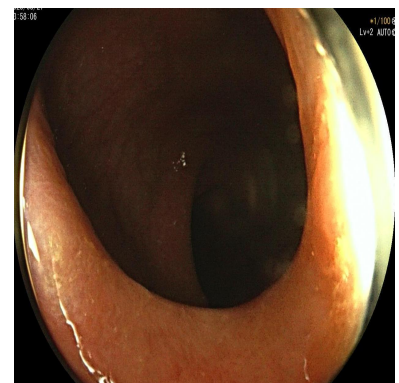

[8]

Signature

✓

นพ.ปวีร ทองอาจรณ์

Reported by EndoCAPTURE