



โรงพยาบาลวชิรารมี

HN : 0006254

AN :

1 หมู่ที่ 13 ตำบล บ้านนา อำเภอลำลูกกา จังหวัดปทุมธานี
พ.ศ. 66140

Name : นางเรียม ชื่นชม
Age : 01-01-1965 (60 ปี)

Gender: Female
Location :

โครงการคัดกรองมะเร็งลำไส้
(Colonoscopy Screening)

Operation Date : 27-03-2568 11:01:00
Treatment Coverage :

Screening Report (Colonoscopy)

ENDOSCOPIST

นพ.ธิตวัฒน์ เพชรภักดิ์

ASSISTANTS

N/A

ATTENDENT

PATIENT IN: 11:01:00

OPERATION TIME : 11:01:00 - 11:10:05 (9 Minutes)

WITHDRAWAL TIME : - 11:10:05 (670 Minutes)

INSERTION TIME : 11:01:00 - 00000000 (661 Minutes)

PLACE : Station 1

ENDOSCOPE USED : medica SN 00000 [medica]

BRIEF HISTORY :

INDICATION : CRC screening

ANESTHESIA : IV sedation

MEDICATION : Propofol 70 mg.
Dormicum 1 mg.
Fentanyl 25 mcg.

BOWEL PREPARATION : Fair

TECHNIQUE : None

FINDINGS:

Anal canal:	Normal
Rectum:	Normal
Sigmoid Colon:	Normal
Descending Colon:	few diverticulosis
Splenic flexure:	Normal
Transverse Colon:	Normal
Hepatic flexure:	Normal
Ascending Colon:	Normal
Appendiceal Orifice:	Normal
Cecum:	Normal
Terminal ileum:	Normal

POST-DIAGNOSTIC

K573 Diverticulitis/Diverticulosis/Diverticulum
PROCEDURE

4523 Colonoscopy

COMPLICATION : None Complication

ESTIMATED BLOOD LOSS : N/A

BLOOD TRANSFUSION : N/A

PLAN : N/A



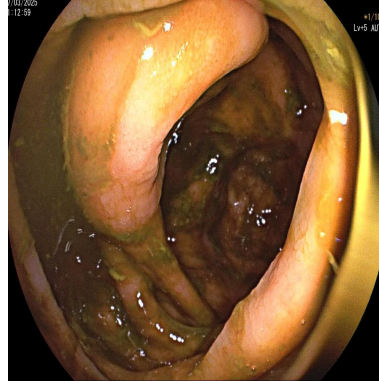

[1]Cecum



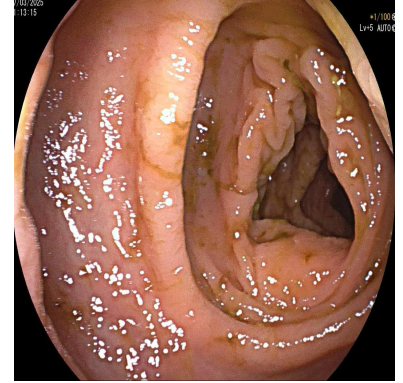

[2]Ascending Colon



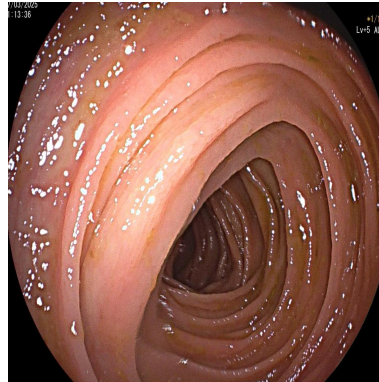

[3]Transverse Colon



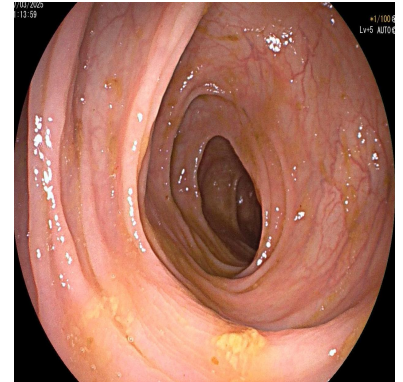

[4]Descending Colon



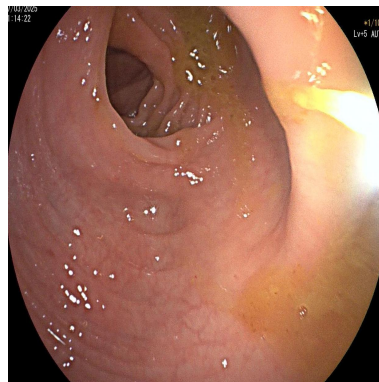

[5]Sigmoid Colon



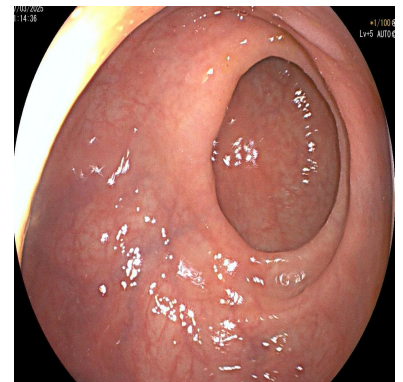

[6]Rectum



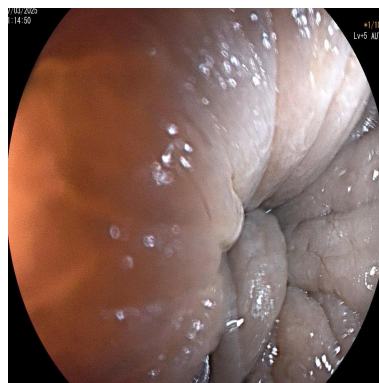

[7]Anal canal

Signature

นพ.ธิตวัฒน์ เพชรภักดิ์

นพ.ธิตวัฒน์ เพชรภักดิ์

Reported by EndoCAPTURE