



โรงพยาบาลวชิรารมี

HN : 0006254

AN :

1 หมู่ที่ 13 ตำบล บ้านนา อำเภอลำลูกกา จังหวัดปทุมธานี  
พิกัด 66140

Name : นางเรียม ชื่นชม  
Age : 01-01-1965 ( 60 ปี )

Gender: Female  
Location :

โครงการคัดกรองมะเร็งลำไส้  
(Colonoscopy Screening)

Operation Date : 27-03-2568 11:01:00  
Treatment Coverage :

Screening Report (Colonoscopy)

ENDOSCOPIST

นพ.ธิตวัฒน์ เพชรภักดิ์

ASSISTANTS

N/A

ATTENDENT

PATIENT IN: 11:01:00

OPERATION TIME : 11:01:00 - 11:10:05 ( 9 Minutes )

WITHDRAWAL TIME : - 11:10:05 (670 Minutes)

INSERTION TIME : 11:01:00 - 00000000 ( 661 Minutes )

PLACE : Station 1

ENDOSCOPE USED : medica SN 00000 [medica]

BRIEF HISTORY :

INDICATION : CRC screening

ANESTHESIA : IV sedation

MEDICATION : Propofol 70 mg.  
Dormicum 1 mg.  
Fentanyl 25 mcg.

BOWEL PREPARATION : Fair

TECHNIQUE : None

FINDINGS:

|                      |                    |
|----------------------|--------------------|
| Anal canal:          | Normal             |
| Rectum:              | Normal             |
| Sigmoid Colon:       | Normal             |
| Descending Colon:    | few diverticulosis |
| Splenic flexure:     | Normal             |
| Transverse Colon:    | Normal             |
| Hepatic flexure:     | Normal             |
| Ascending Colon:     | Normal             |
| Appendiceal Orifice: | Normal             |
| Cecum:               | Normal             |
| Terminal ileum:      | Normal             |

POST-DIAGNOSTIC

K573 Diverticulitis/Diverticulosis/Diverticulum  
PROCEDURE

4523 Colonoscopy

COMPLICATION : None Complication

ESTIMATED BLOOD LOSS : N/A

BLOOD TRANSFUSION : N/A

PLAN : N/A



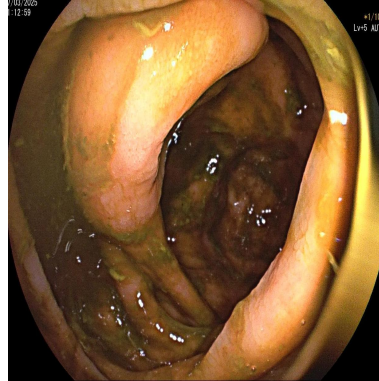

[1]Cecum



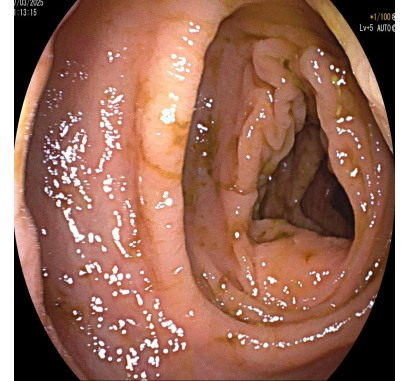

[2]Ascending Colon



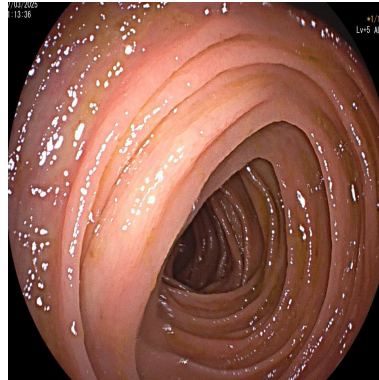

[3]Transverse Colon



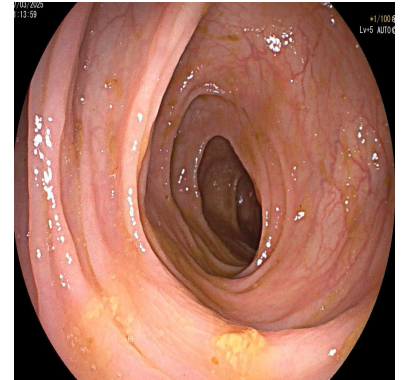

[4]Descending Colon



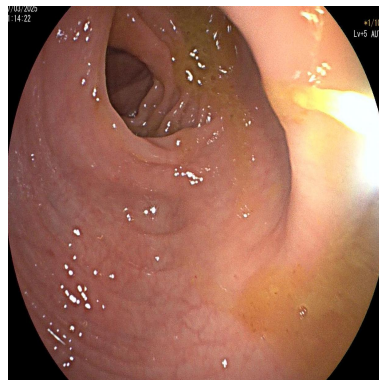

[5]Sigmoid Colon



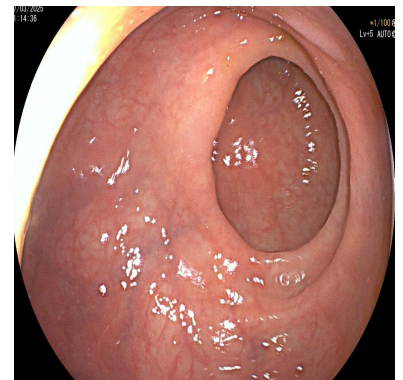

[6]Rectum



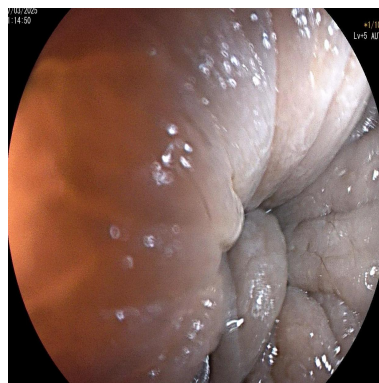

[7]Anal canal

Signature

นพ.ธิตวัฒน์ เพชรภักดิ์

นพ.ธิตวัฒน์ เพชรภักดิ์

Reported by EndoCAPTURE