



โรงพยาบาลวชิรสารมี

HN : 0006564

AN :

1 หมู่ที่ 13 ตำบล บ้านนา อำเภอลำลูกกา จังหวัดปทุมธานี 11140

Name : นางสาวพิไลวรรณ ทองทา

Gender: Female

Age : 01-01-1974 (51 ปี)

Location :

โครงการคัดกรองมะเร็งลำไส้

Operation Date : 27-03-2568 14:28:33

(Colonoscopy Screening)

Treatment Coverage :

Screening Report (Colonoscopy)

ENDOSCOPIST

ASSISTANTS

ATTENDENT

พญ.อิชฎาพร พานเทียน

N/A

PATIENT IN: 14:28:33

OPERATION TIME : 14:28:33 - 14:37:09 (8 Minutes)

WITHDRAWAL TIME : - 14:37:09 (877 Minutes)

INSERTION TIME : 14:28:33 - 00000000 (868 Minutes)

PLACE : Station 1

ENDOSCOPE USED : medica SN 00000 [medica]

BRIEF HISTORY : FIT test +

INDICATION : CRC screening

ANESTHESIA : IV sedation

MEDICATION : Propofol 30 mg.

Dormicum 1.5 mg.

Fentanyl 25 mcg.

PRE-DIAGNOSTIC : FIT test +

BOWEL PREPARATION : Good swiff

TECHNIQUE : CO2 Sufflation

FINDINGS:

Anal canal:	Normal
Rectum:	Normal
Sigmoid Colon:	Normal
Descending Colon:	Normal
Splenic flexure:	Normal
Transverse Colon:	Normal
Hepatic flexure:	Normal
Ascending Colon:	Normal
Appendiceal Orifice:	Normal
Cecum:	few diverticulum
Terminal ileum:	Normal

POST-DIAGNOSTIC

cecal diverticulum

PROCEDURE

4523 Colonoscopy

COMPLICATION : No Immediate Complication

ESTIMATED BLOOD LOSS : N/A

BLOOD TRANSFUSION : N/A

PLAN : N/A



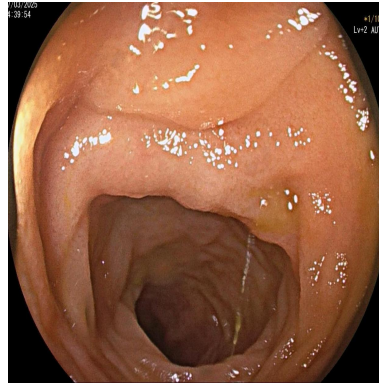

[1]Terminal ileum



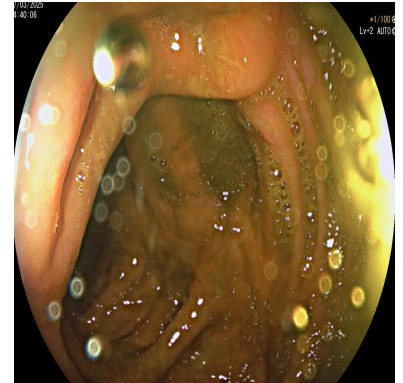

[2]Cecum



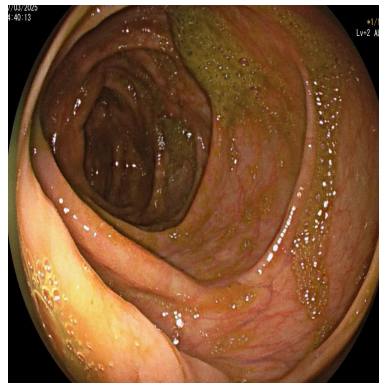

[3]Ascending Colon



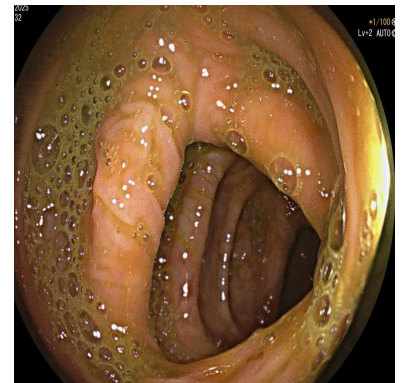

[4]Transverse Colon



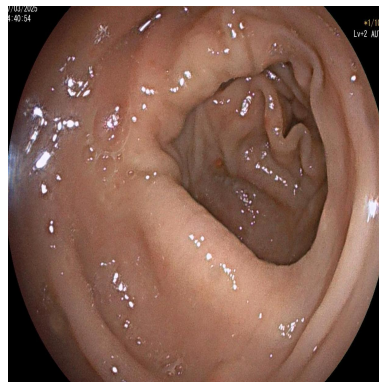

[5]Descending Colon



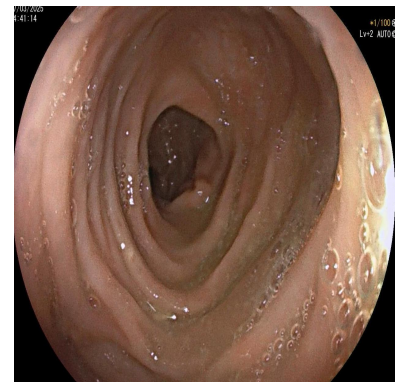

[6]Sigmoid Colon



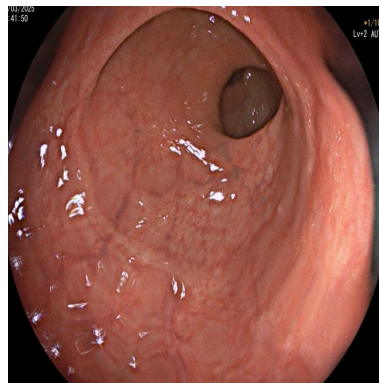

[7]Rectum



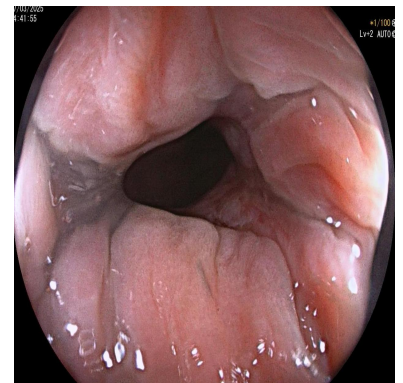

[8]Anal canal

Signature

พญ.อิชฎาพร พานเทียน

Reported by EndoCAPTURE