



โรงพยาบาลวชิรสารมี

HN : 0006887

AN :

1 หมู่ที่ 13 ตำบล บ้านนา อำเภอลำลูกกา จังหวัดปทุมธานี
พิกัด 66140

Name : นางสุพรรณ นรพัฒน์
Age : 01-01-1956 (69 ปี)

Gender: Female
Location :

โครงการคัดกรองมะเร็งลำไส้
(Colonoscopy Screening)

Operation Date : 27-03-2568 11:35:47
Treatment Coverage :

Screening Report (Colonoscopy)

ENDOSCOPIST

นพ.ปวีร์ ทองอาจรณ์

ASSISTANTS

N/A

ATTENDENT

PATIENT IN: 11:35:47

OPERATION TIME : 11:35:47 - 11:48:18 (12 Minutes)

WITHDRAWAL TIME : - 11:48:18 (708 Minutes)

INSERTION TIME : 11:35:47 - 00000000 (695 Minutes)

PLACE :

ENDOSCOPE USED : medica SN 00000 [medica]

BRIEF HISTORY : Fit Positive

INDICATION : Fit Positive

ANESTHESIA : IV sedation

MEDICATION : Propofol 120 mg.
Dormicum 1 mg.
Fentanyl 50 mcg.

PRE-DIAGNOSTIC : Fit Positive

BOWEL PREPARATION : Excellent

TECHNIQUE : None

FINDINGS:

Anal canal:	Normal
Rectum:	Normal
Sigmoid Colon:	Normal
Descending Colon:	Normal
Splenic flexure:	Normal
Transverse Colon:	Normal
Hepatic flexure:	Normal
Ascending Colon:	Normal
Appendiceal Orifice:	Normal
Cecum:	Normal
Terminal ileum:	Normal

POST-DIAGNOSTIC

Normal Colonoscopy

PROCEDURE

4523 Colonoscopy

COMPLICATION : No Immediate Complication

ESTIMATED BLOOD LOSS : N/A

BLOOD TRANSFUSION : N/A

PLAN : N/A



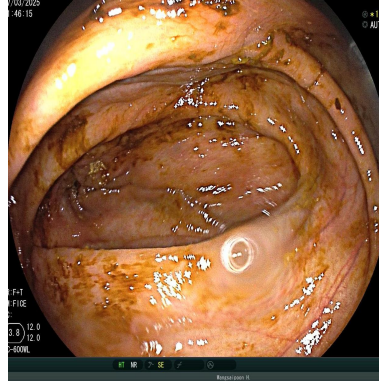

[1]



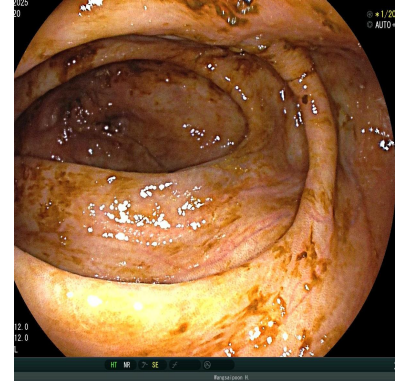

[2]



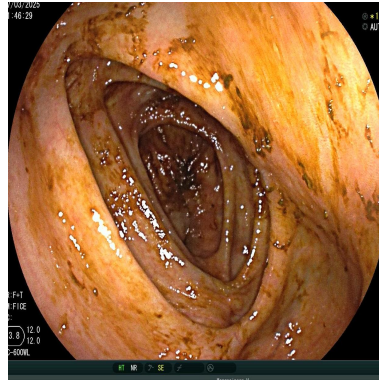

[3]



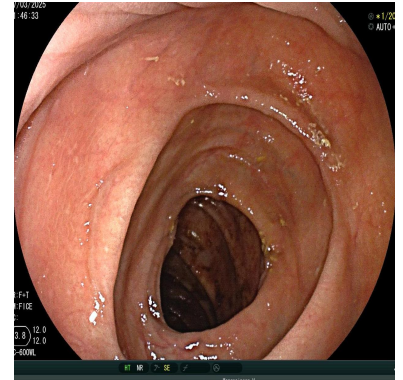

[4]



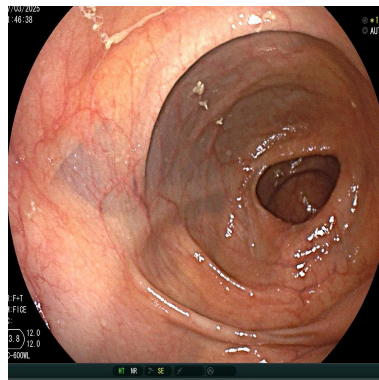

[5]



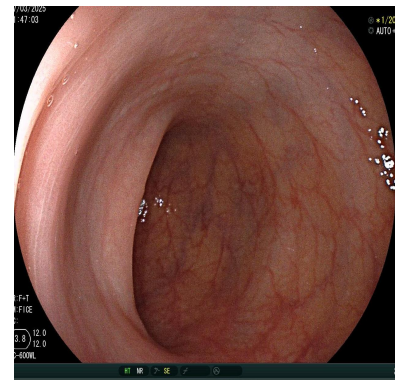

[6]



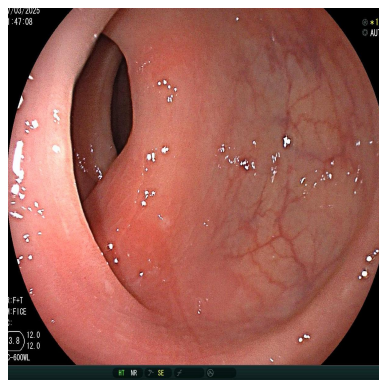

[7]



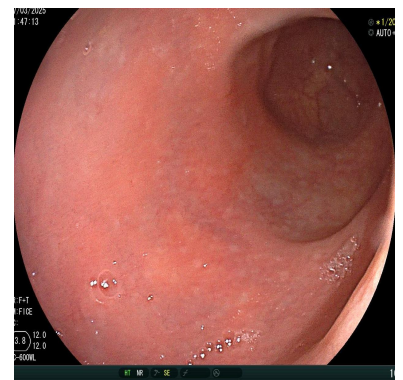

[8]

Signature _____ นพ.ปวีร์ ทองอาจรณ์

Reported by EndoCAPTURE