



โรงพยาบาลวชิรรมย์

HN : 0007392

AN :

1 หมู่ที่ 13 ตำบล บ้านนา อำเภอลำทะเมนชัย
พิจิตร 66140

Name : นางมาลีจันทร์ พันธสวัสดิ์

Age : 01-01-1959 (66 ปี)

Gender: Female

Location :

โครงการคัดกรองมะเร็งลำไส้

(Colonoscopy Screening)

Operation Date : 27-03-2568 11:11:17

Treatment Coverage :

Screening Report (Colonoscopy)

ENDOSCOPIST

นพ.ระวีณ ชาญมนต์

ASSISTANTS

N/A

ATTENDENT

PATIENT IN: 11:11:17

OPERATION TIME : 11:11:17 - 11:30:56 (19 Minutes)

WITHDRAWAL TIME : - 11:30:56 (690 Minutes)

INSERTION TIME : 11:11:17 - 00000000 (671 Minutes)

PLACE :

ENDOSCOPE USED : medica SN 00000 [medica]

BRIEF HISTORY : FIT test positive

INDICATION : CRC screening

ANESTHESIA : IV sedation

MEDICATION : Propofol 70 mg.

Dormicum 1 mg.

Fentanyl 50 mcg.

PRE-DIAGNOSTIC : FIT test positive

BOWEL PREPARATION : Fair

TECHNIQUE : None

FINDINGS:

Anal canal:

Normal

Rectum:

Normal

Sigmoid Colon:

Sessile polyp 4mm at 20 cm from AV --> hot snare polypectomy

Descending Colon:

Normal

Splenic flexure:

Normal

Transverse Colon:

Normal

Hepatic flexure:

Normal

Ascending Colon:

Normal

Appendiceal Orifice:

Normal

Cecum:

Normal

Terminal ileum:

Normal

POST-DIAGNOSTIC

K635 Colonic polyp

PROCEDURE

4523 Colonoscopy

4542 Polypectomy

COMPLICATION : None Complication

ESTIMATED BLOOD LOSS : N/A

BLOOD TRANSFUSION : N/A

PLAN : N/A



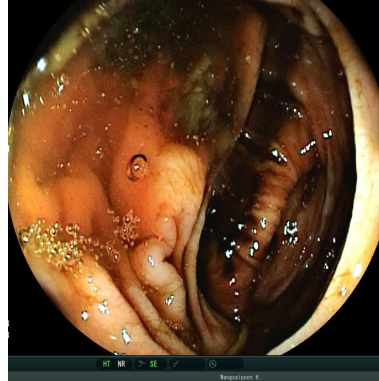

[1]



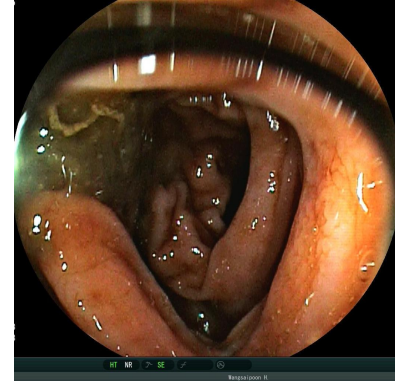

[2]



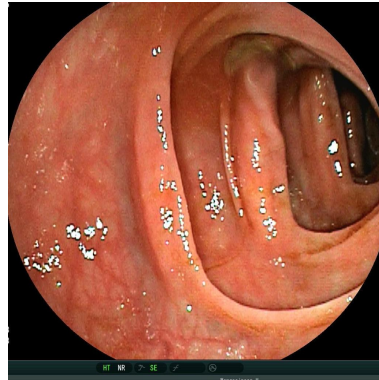

[3]



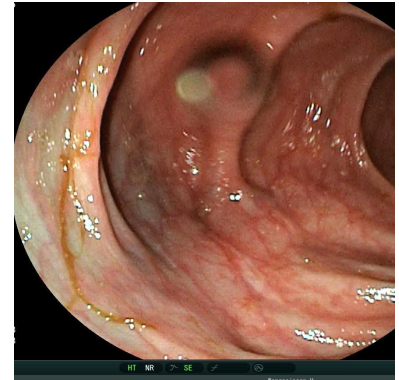

[4]



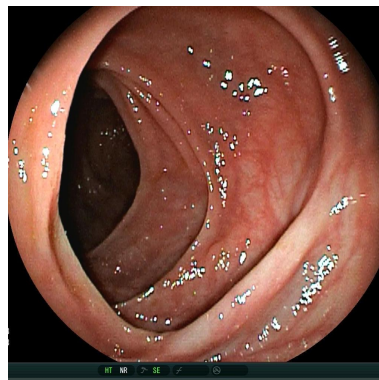

[5]



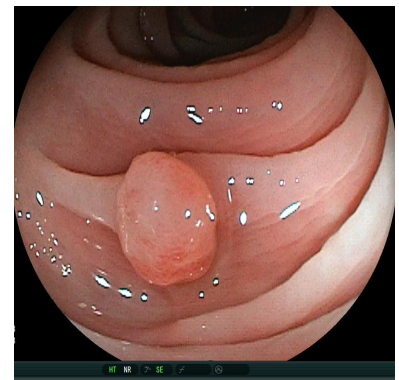

[6]



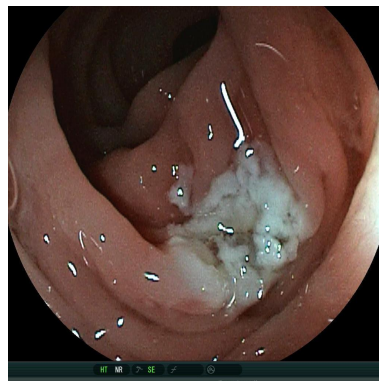

[7]



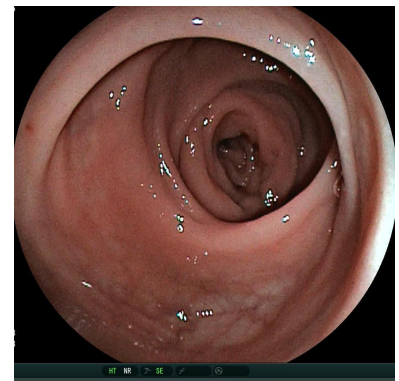

[8]

Signature

ระวีณ

นพ.ระวีณ ชาญมนต์

Reported by EndoCAPTURE