



โรงพยาบาลวชิรสารมี

HN : 0007435

AN :

1 หมู่ที่ 13 ตำบล บ้านนา อำเภอสรรคบุรี
พิจิตร 66140

Name : นายอุดม โตปราณ

Gender: Male

Age : 01-01-1952 (73 ปี)

Location :

โครงการคัดกรองมะเร็งลำไส้

Operation Date : 27-03-2568 11:10:51

(Colonoscopy Screening)

Treatment Coverage :

Screening Report (Colonoscopy)

ENDOSCOPIST

นพ.ประทีป จันทรสิงห์

ASSISTANTS

N/A

ATTENDENT

PATIENT IN: 11:10:51

OPERATION TIME : 11:10:51 - 11:24:29 (13 Minutes)

WITHDRAWAL TIME : - 11:24:29 (684 Minutes)

INSERTION TIME : 11:10:51 - 00000000 (670 Minutes)

PLACE : Station02

ENDOSCOPE USED : medica SN 00000 [medica]

BRIEF HISTORY :

INDICATION :

ANESTHESIA : IV sedation

MEDICATION : Propofol 40 mg.

Dormicum 1.5 mg.

Fentanyl 25 mcg.

BOWEL PREPARATION : Good swift

TECHNIQUE : None

FINDINGS:

Anal canal:	Normal
Rectum:	Normal
Sigmoid Colon:	Normal
Descending Colon:	Normal
Splenic flexure:	Normal
Transverse Colon:	Normal
Hepatic flexure:	Normal
Ascending Colon:	Normal
Appendiceal Orifice:	Normal
Cecum:	Normal
Terminal ileum:	Normal

POST-DIAGNOSTIC
PROCEDURE

4523 Colonoscopy

COMPLICATION : None Complication

ESTIMATED BLOOD LOSS : N/A

BLOOD TRANSFUSION : N/A

PLAN : N/A



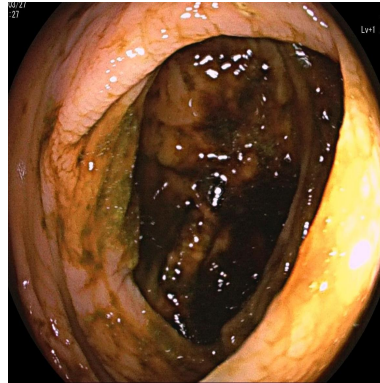

[1]



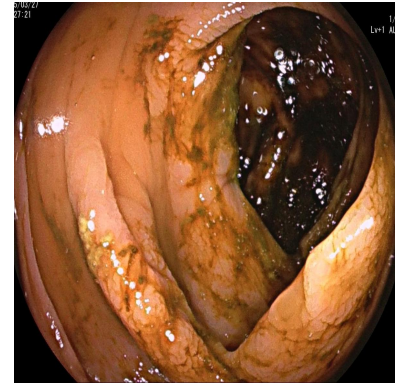

[2]



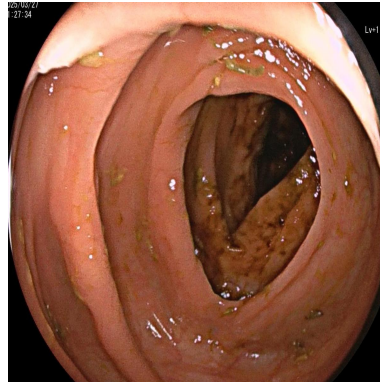

[3]



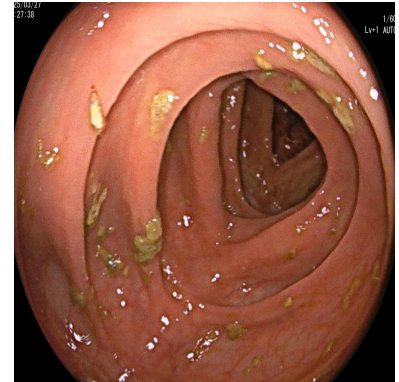

[4]



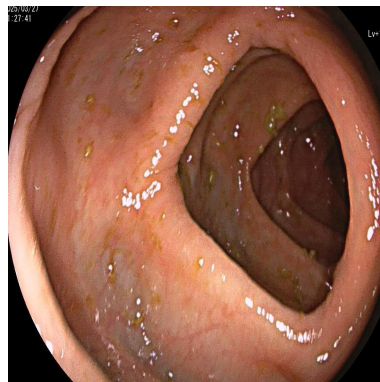

[5]



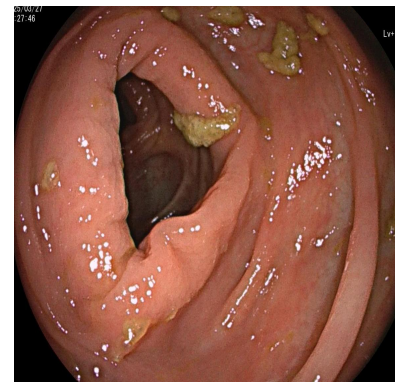

[6]



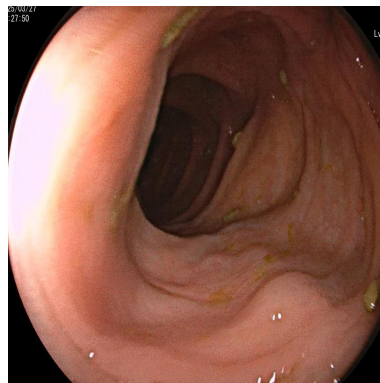

[7]



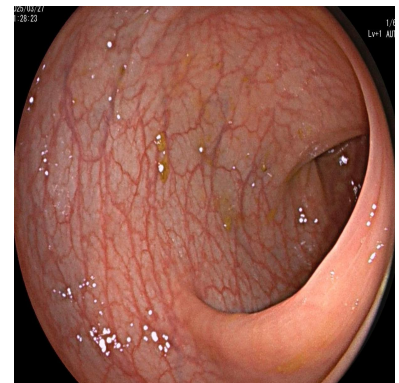

[8]

Signature _____ นพ.ประทีป จันทรสิงห์

Reported by EndoCAPTURE