



โรงพยาบาลวชิรสารมี

HN : 0008885

AN :

1 หมู่ที่ 13 ตำบล บ้านนา อำเภอลำลูกกา จังหวัดปทุมธานี
พิกัด 66140

Name : นางณณิ เทพนาถิน

Gender: Female

Age : 01-01-1963 (62 ปี)

Location :

โครงการคัดกรองมะเร็งลำไส้

Operation Date : 27-03-2568 13:19:55

(Colonoscopy Screening)

Treatment Coverage :

Screening Report (Colonoscopy)

ENDOSCOPIST

นพ.ร.วิน ชาญมนตรี

ASSISTANTS

N/A

ATTENDENT

PATIENT IN: 13:19:55

OPERATION TIME : 13:19:55 - 13:42:49 (22 Minutes)

WITHDRAWAL TIME : - 13:42:49 (822 Minutes)

INSERTION TIME : 13:19:55 - 00000000 (799 Minutes)

PLACE : Station 1

ENDOSCOPE USED : medica SN 00000 [medica]

BRIEF HISTORY : FIT test positive

INDICATION : CRC screening

ANESTHESIA : IV sedation

MEDICATION : Propofol 90 mg.

Diazepam 1.5 mg.

Fentanyl 25 mcg.

PRE-DIAGNOSTIC : FIT test positive

BOWEL PREPARATION : Good

TECHNIQUE : None

FINDINGS:

Anal canal: Normal

Rectum: Normal

Sigmoid Colon: Normal

Descending Colon: Normal

Splenic flexure: Normal

Transverse Colon: Sessile polyp 5 mm at 75 cm from AV --> cold snare polypectomy was done

Hepatic flexure: Normal

Ascending Colon: Normal

Appendiceal Orifice: Normal

Cecum: Normal

Terminal ileum: Normal

POST-DIAGNOSTIC

K635 Colonic polyp

PROCEDURE

4523 Colonoscopy

4542 Polypectomy

COMPLICATION : None Complication

ESTIMATED BLOOD LOSS : N/A

BLOOD TRANSFUSION : N/A

PLAN : N/A



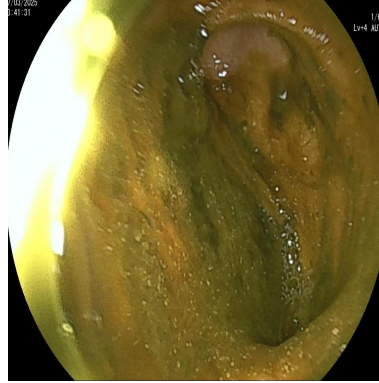

[1]Cecum



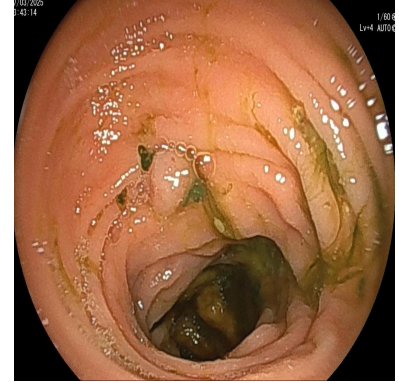

[2]Transverse Colon



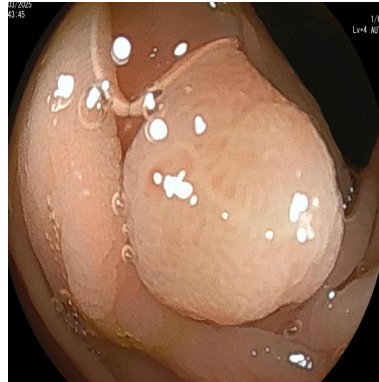

[3]Transverse Colon



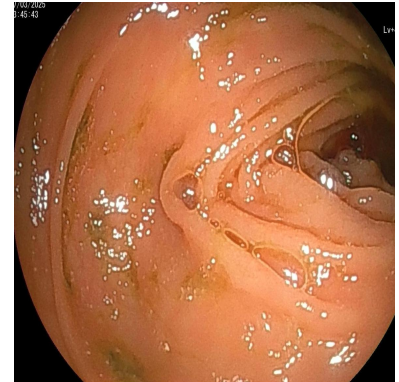

[4]Transverse Colon



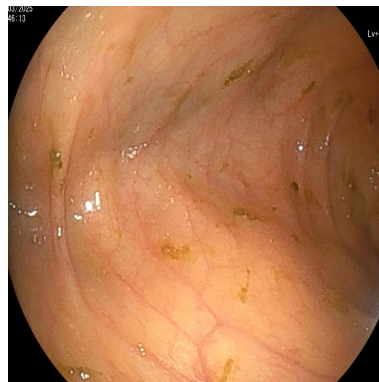

[5]Descending Colon



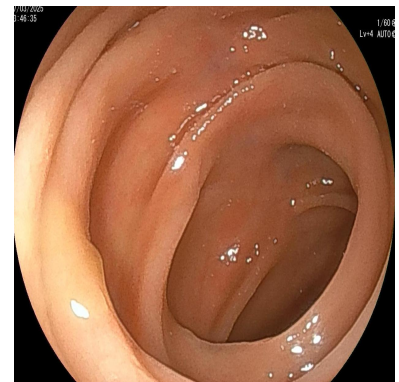

[6]Descending Colon



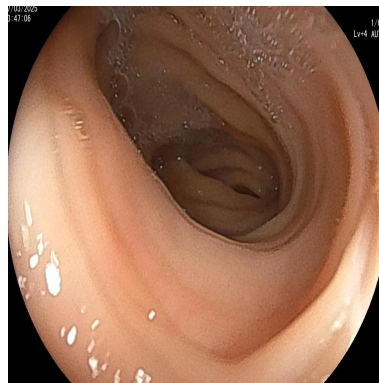

[7]Sigmoid Colon



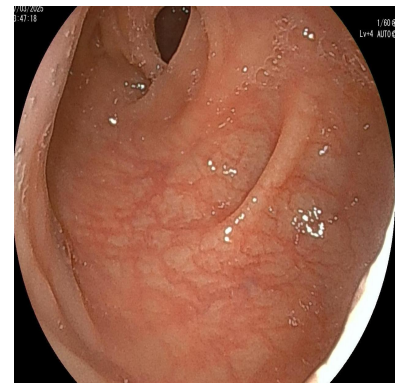

[8]Rectum

Signature

ร.วิน

นพ.ร.วิน ชาญมนตรี

Reported by EndoCAPTURE