



โรงพยาบาลวชิรรมารมี

HN : 0011411

AN :

1 หมู่ที่ 13 ตำบล บ้านนา อำเภอมะนัง
พัชร 66140

Name : นายสมศักดิ์ พยับ
Age : 01-01-1963 (62 ปี)

Gender: Male
Location :

โครงการคัดกรองมะเร็งลำไส้
(Colonoscopy Screening)

Operation Date : 27-03-2568 10:07:57
Treatment Coverage :

Screening Report (Colonoscopy)

ENDOSCOPIST

นพ.ปวีร ทองธารณ์

ASSISTANTS

N/A

ATTENDENT

PATIENT IN: 10:07:57

OPERATION TIME : 10:07:57 - 10:15:36 (7 Minutes)

WITHDRAWAL TIME : - 10:15:36 (615 Minutes)

INSERTION TIME : 10:07:57 - 00000000 (607 Minutes)

PLACE : Station02

ENDOSCOPE USED : medica SN 00000 [medica]

BRIEF HISTORY : fit tesFit Positive

INDICATION : Fit Positive

ANESTHESIA : IV sedation

MEDICATION : Propofol 50 mg.
Dormicum 1 mg.
Fentanyl 50 mcg.

PRE-DIAGNOSTIC : Fit Positive

BOWEL PREPARATION : Fair

TECHNIQUE : None

FINDINGS:

Anal canal:	internal hemorrhoid
Rectum:	Normal
Sigmoid Colon:	Normal
Descending Colon:	Normal
Splenic flexure:	Normal
Transverse Colon:	Normal
Hepatic flexure:	Normal
Ascending Colon:	Normal
Appendiceal Orifice:	Normal
Cecum:	Normal
Terminal ileum:	Normal

POST-DIAGNOSTIC

I842 Internal hemorrhoids without complication

PROCEDURE

4523 Colonoscopy

COMPLICATION : No Immediate Complication

ESTIMATED BLOOD LOSS : N/A

BLOOD TRANSFUSION : N/A

PLAN : N/A



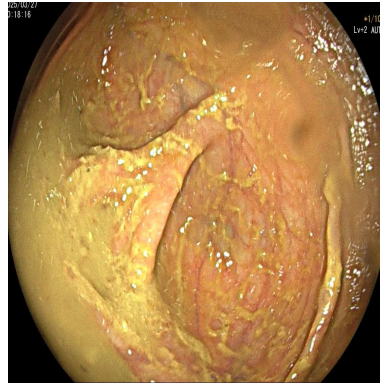

[1]



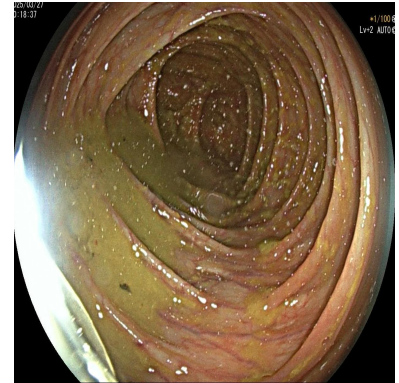

[2]



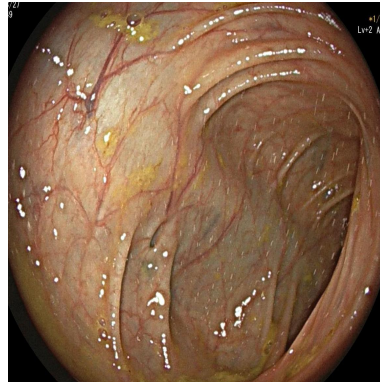

[3]



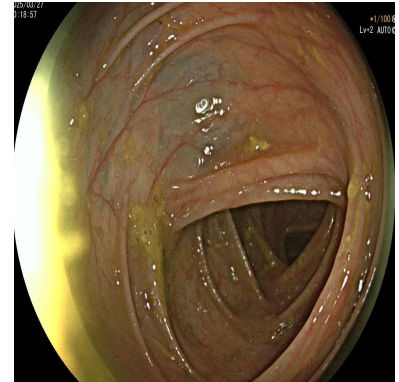

[4]



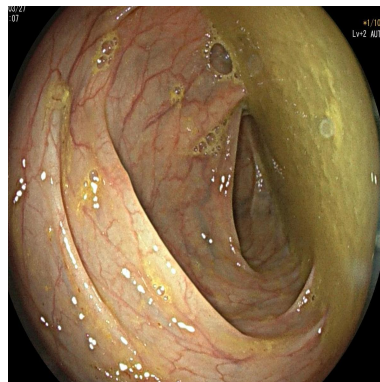

[5]



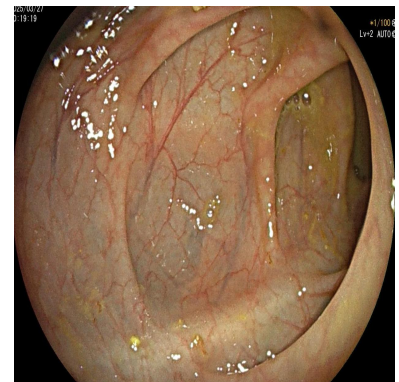

[6]



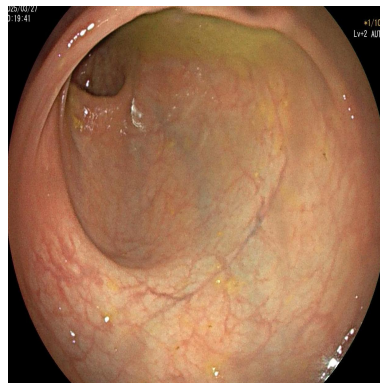

[7]



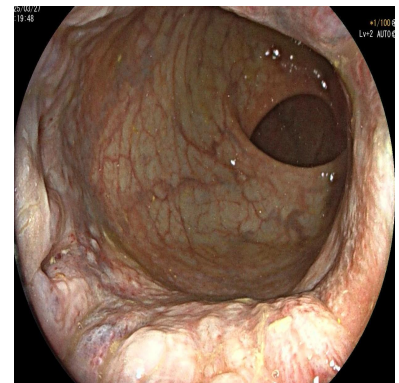

[8]

Signature _____ นพ.ปวีร ทองธารณ์

Reported by EndoCAPTURE