โรงพยาบาลวชิรบารมี

1 หมู่ที่ 13 ตำบล บ้านนา อำเภอวชิรบารมี พิจิตร 66140

โครงการคัดกรองมะเร็งลำไส้ (Colonoscopy Screening)

Screening Report (Colonoscopy)

HN : 0012993

Name : นางจินดา แสนชิต

Age : 01-01-1966 ( 59 ปี )

Operation Date : 27-03-2568 11:51:53

Treatment Coverage :

AN :

Gender: Female

Location :

**ENDOSCOPIST**
นพ.ปวีร ทองอาภรณ์

**ASSISTANTS**
N/A

**ATTENDENT**

**PATIENT IN:** 11:51:53
**OPERATION TIME :** 11:51:53 - 12:02:21 ( 10 Minutes )
**WITHDRAWAL TIME :** - 12:02:21 (722 Minutes)
**INSERTION TIME :** 11:51:53 - 00000000 ( 711 Minutes )
**PLACE :**
**ENDOSCOPE USED :** medica SN 00000 [medica]
**BRIEF HISTORY :** Fit Positive
**INDICATION :** Fit Positive
**ANESTHESIA :** IV sedation
**MEDICATION :** Propofol 90 mg.
Dormicum 1 mg.
Fentanyl 25 mcg.
**PRE-DIAGNOSTIC :** Fit Positive
**BOWEL PREPARATION :** Good
**TECHNIQUE :** None
**FINDINGS:**

| | |
|---|---|
| Anal canal: | **internal hemorrhoids** |
| Rectum: | **Normal** |
| Sigmoid Colon: | **Normal** |
| Descending Colon: | **Normal** |
| Splenic flexure: | **Normal** |
| Transverse Colon: | **Normal** |
| Hepatic flexure: | **Normal** |
| Ascending Colon: | **Normal** |
| Appendiceal Orifice: | **Normal** |
| Cecum: | **Normal** |
| Terminal ileum: | **Normal** |

**POST-DIAGNOSTIC**
I842 Internal hemorrhoids without complication
**PROCEDURE**
4523 Colonoscopy

**COMPLICATION :** No Immediate Complication
**ESTIMATED BLOOD LOSS :** N/A
**BLOOD TRANSFUSION :** N/A
**PLAN :** N/A

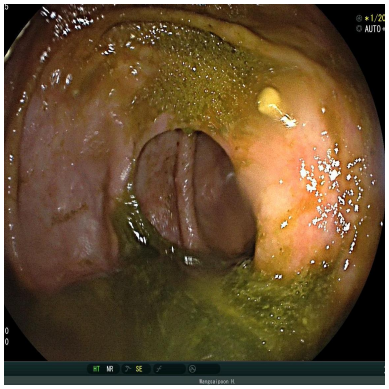
[1]

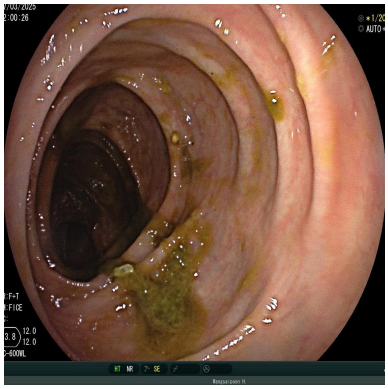
[2]

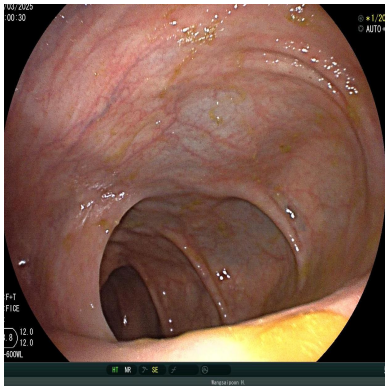
[3]

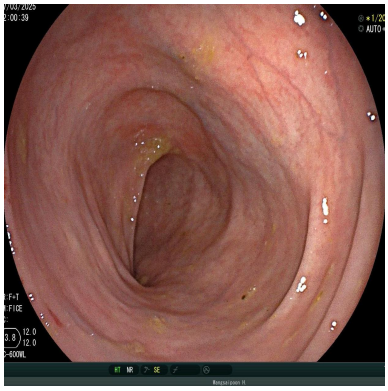
[4]

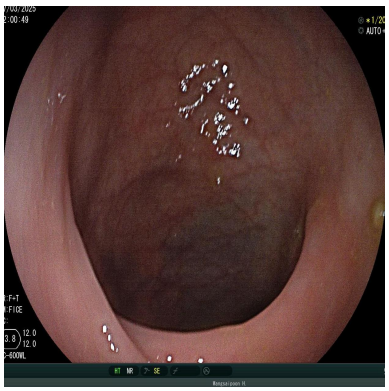
[5]

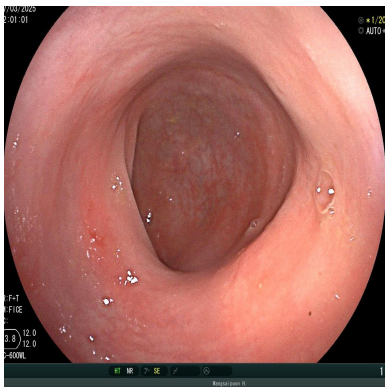
[6]

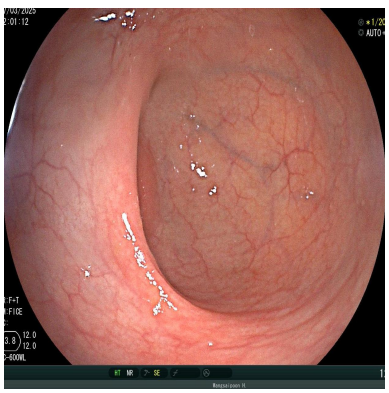
[7]

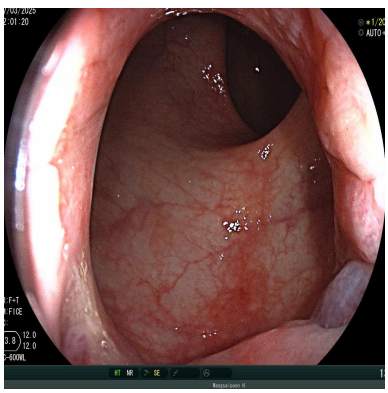
[8]

**Signature** นพ.ปวีร ทองอาภรณ์ **Reported by EndoCAPTURE**