โรงพยาบาลวชิรบารมี

1 หมู่ที่ 13 ตำบล บ้านนา อำเภอวชิรบารมี พิจิตร 66140

โครงการคัดกรองมะเร็งลำไส้ (Colonoscopy Screening)

Screening Report (Colonoscopy)

HN : 0012993

Name : นางจินดา แสนชิต

Age : 01-01-1966 (59 ปี)

Operation Date : 27-03-2568 11:51:53

Treatment Coverage :

AN :

Gender: Female

Location :

ENDOSCOPIST
นพ.ปวีร ทองอาภรณ์

ASSISTANTS
N/A

ATTENDENT

PATIENT IN: 11:51:53
OPERATION TIME : 11:51:53 - 12:02:21 (10 Minutes)
WITHDRAWAL TIME : - 12:02:21 (722 Minutes)
INSERTION TIME : 11:51:53 - 00000000 (711 Minutes)
PLACE :
ENDOSCOPE USED : medica SN 00000 [medica]
BRIEF HISTORY : Fit Positive
INDICATION : Fit Positive
ANESTHESIA : IV sedation
MEDICATION : Propofol 90 mg.
Dormicum 1 mg.
Fentanyl 25 mcg.
PRE-DIAGNOSTIC : Fit Positive
BOWEL PREPARATION : Good
TECHNIQUE : None
FINDINGS:

Anal canal:	**internal hemorrhoids**
Rectum:	**Normal**
Sigmoid Colon:	**Normal**
Descending Colon:	**Normal**
Splenic flexure:	**Normal**
Transverse Colon:	**Normal**
Hepatic flexure:	**Normal**
Ascending Colon:	**Normal**
Appendiceal Orifice:	**Normal**
Cecum:	**Normal**
Terminal ileum:	**Normal**

POST-DIAGNOSTIC
I842 Internal hemorrhoids without complication
PROCEDURE
4523 Colonoscopy

COMPLICATION : No Immediate Complication
ESTIMATED BLOOD LOSS : N/A
BLOOD TRANSFUSION : N/A
PLAN : N/A

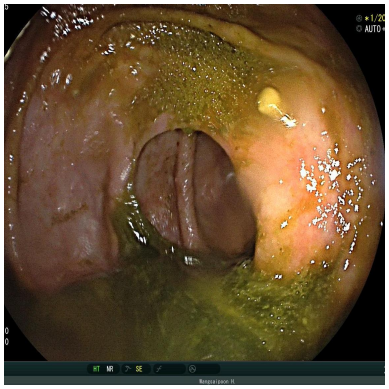
[1]

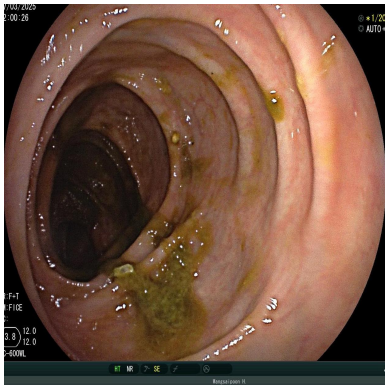
[2]

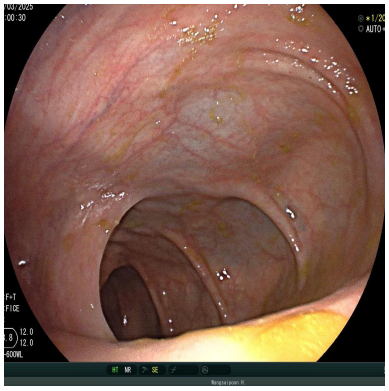
[3]

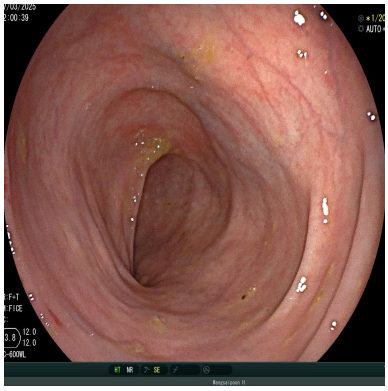
[4]

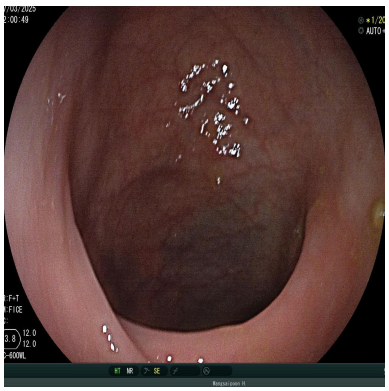
[5]

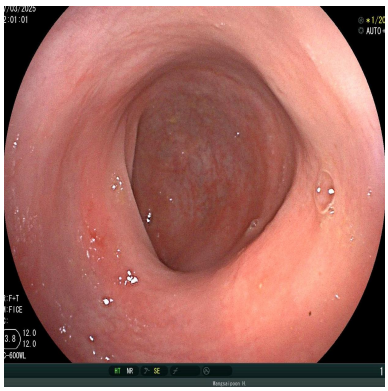
[6]

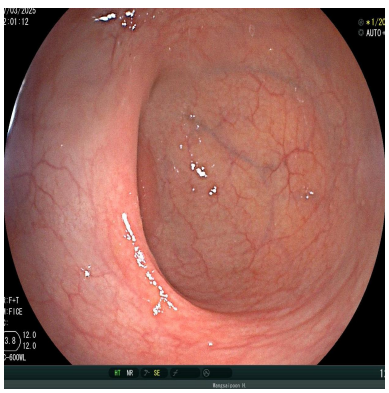
[7]

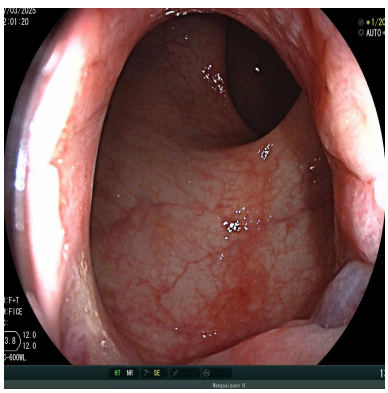
[8]

Signature นพ.ปวีร ทองอาภรณ์ **Reported by EndoCAPTURE**