



โรงพยาบาลวชิรารมี

HN : 0015113

AN :

1 หมู่ที่ 13 ตำบล บ้านนา อำเภอลำลูกกา
พิจิตร 66140

Name : นางสาวไพลิน สิงห์ลอ

Gender: Female

Age : 01-01-1966 (59 ปี)

Location :

โครงการคัดกรองมะเร็งลำไส้

Operation Date : 27-03-2568 11:55:43

(Colonoscopy Screening)

Treatment Coverage :

Screening Report (Colonoscopy)

ENDOSCOPIST

พญ.อิชฎาพร พานเทียน

ASSISTANTS

N/A

ATTENDENT

PATIENT IN: 11:55:43

OPERATION TIME : 11:55:43 - 12:27:02 (31 Minutes)

WITHDRAWAL TIME : - 12:27:02 (747 Minutes)

INSERTION TIME : 11:55:43 - 00000000 (715 Minutes)

PLACE : Station02

ENDOSCOPE USED : medica SN 00000 [medica]

BRIEF HISTORY : FIT test +

INDICATION : CRC screening

ANESTHESIA : IV sedation

MEDICATION : Propofol 50 mg.

Dormicum 1 mg.

Fentanyl 50 mcg.

PRE-DIAGNOSTIC : FIT test +

BOWEL PREPARATION : Good swiff

TECHNIQUE : CO2 Sufflation

FINDINGS:

Anal canal:

Normal

Rectum:

difficult pass scope to sigmoid > mucosal abrasion > Clipping X1

Sigmoid Colon:

Normal

Descending Colon:

Normal

Splenic flexure:

Normal

Transverse Colon:

Normal

Hepatic flexure:

Normal

Ascending Colon:

Few diverticulum

Appendiceal Orifice:

Normal

Cecum:

Few diverticulum

Terminal ileum:

Normal

POST-DIAGNOSTIC

Rt side diverticulosis

PROCEDURE

4523 Colonoscopy

Hemoclip 1 pcs.

COMPLICATION : No Immediate Complication

ESTIMATED BLOOD LOSS : N/A

BLOOD TRANSFUSION : N/A

PLAN : N/A



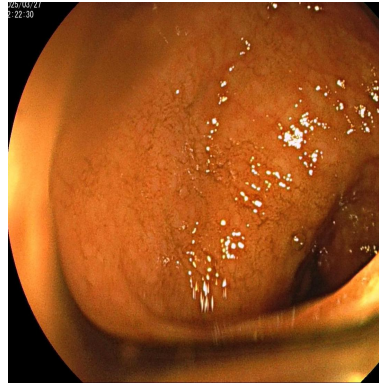

[1]Terminal ileum



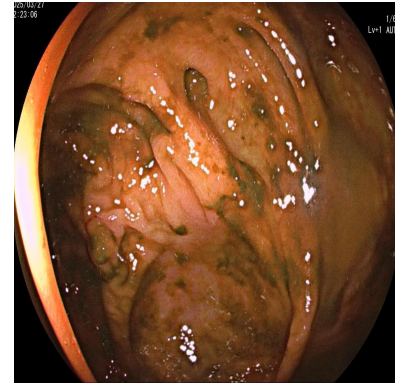

[2]Cecum



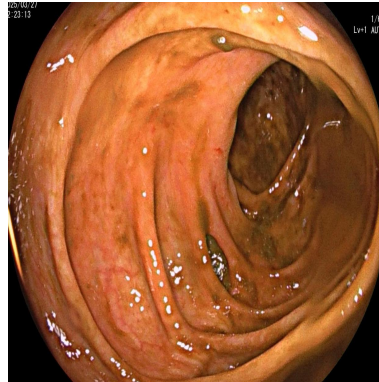

[3]Ascending Colon



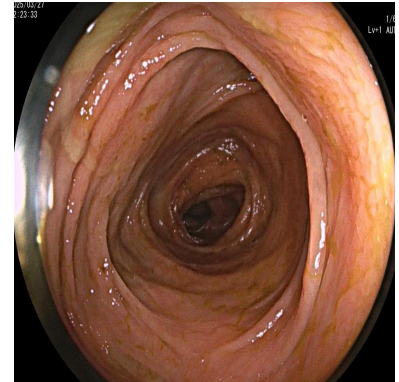

[4]Transverse Colon



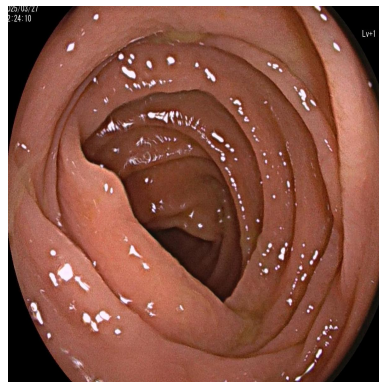

[5]Descending Colon



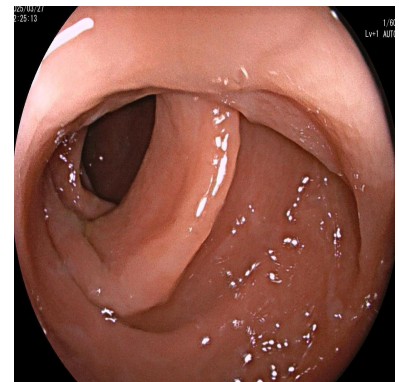

[6]Sigmoid Colon



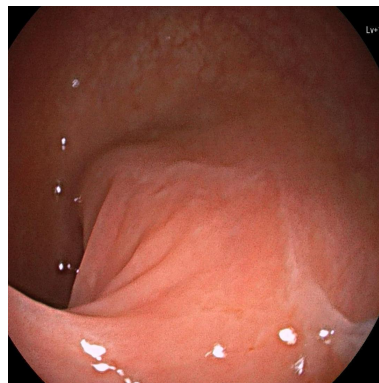

[7]Rectum



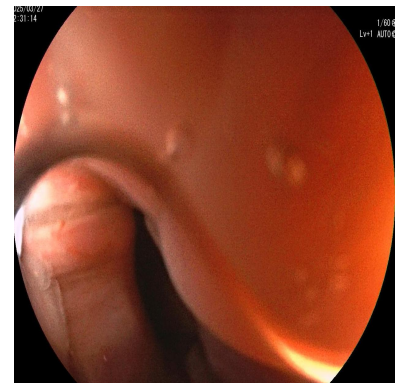

[8]Anal canal

Signature

พญ.อิชฎาพร พานเทียน

Reported by EndoCAPTURE