



โรงพยาบาลวชิรารมี

HN : 0017200

AN :

1 หมู่ที่ 13 ตำบล บ้านนา อำเภอลำลูกกา จังหวัดปทุมธานี
พิกัด 66140

Name : นางวาง วงศ์ตระกูล

Gender: Female

Age : 01-01-1972 (53 ปี)

Location :

โครงการคัดกรองมะเร็งลำไส้

Operation Date : 27-03-2568 11:23:49

(Colonoscopy Screening)

Treatment Coverage :

Screening Report (Colonoscopy)

ENDOSCOPIST

นพ.ธิตวัฒน์ เพชรภักดิ์

ASSISTANTS

N/A

ATTENDENT

PATIENT IN: 11:23:49

OPERATION TIME : 11:23:49 - 11:36:08 (12 Minutes)

WITHDRAWAL TIME : - 11:36:08 (696 Minutes)

INSERTION TIME : 11:23:49 - 00000000 (683 Minutes)

PLACE : Station 1

ENDOSCOPE USED : medica SN 00000 [medica]

BRIEF HISTORY :

INDICATION : CRC screening

ANESTHESIA : IV sedation

MEDICATION : Propofol 70 mg.
Dormicum 1.5 mg.
Fentanyl 25 mcg.

BOWEL PREPARATION : Good

TECHNIQUE : None

FINDINGS:

Anal canal:

Normal

Rectum:

Normal

Sigmoid Colon:

Normal

Descending Colon:

Normal

Splenic flexure:

Normal

Transverse Colon:

Normal

Hepatic flexure:

Normal

Ascending Colon:

Normal

Appendiceal Orifice:

Normal

Cecum:

Normal

Terminal ileum:

Normal

POST-DIAGNOSTIC

Normal Colonoscopy

PROCEDURE

4523 Colonoscopy

COMPLICATION : None Complication

ESTIMATED BLOOD LOSS : N/A

BLOOD TRANSFUSION : N/A

PLAN : N/A



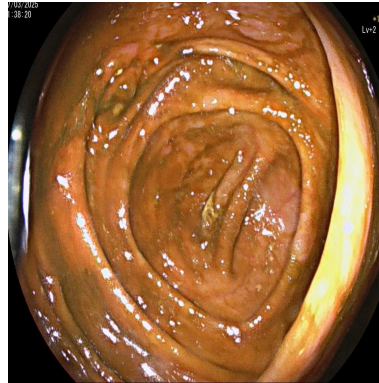

[1]Cecum



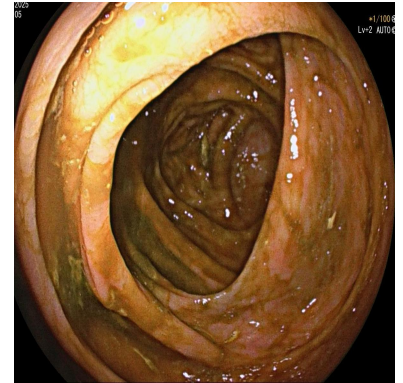

[2]Ascending Colon



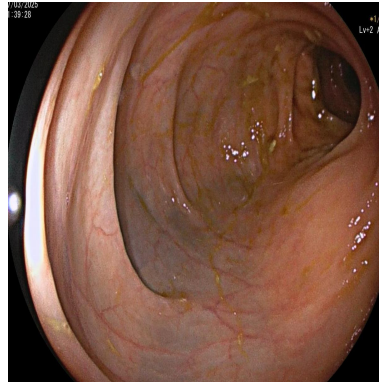

[3]Hepatic flexure



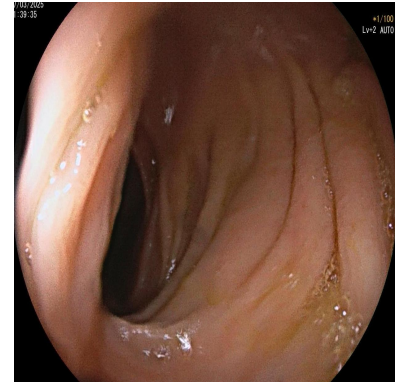

[4]Transverse Colon



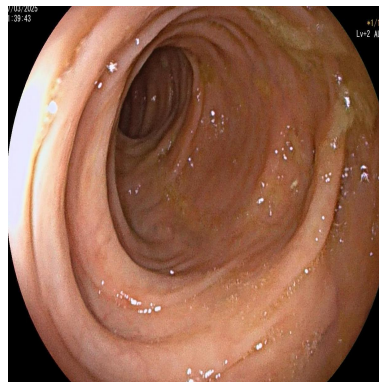

[5]Descending Colon



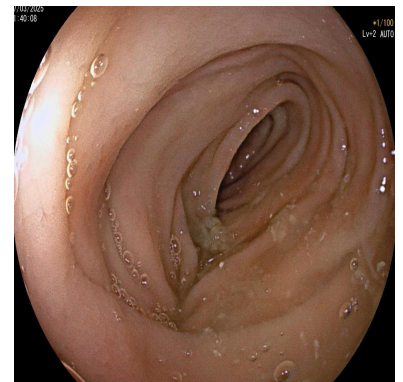

[6]Sigmoid Colon



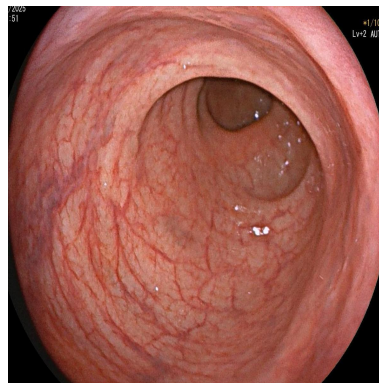

[7]Rectum



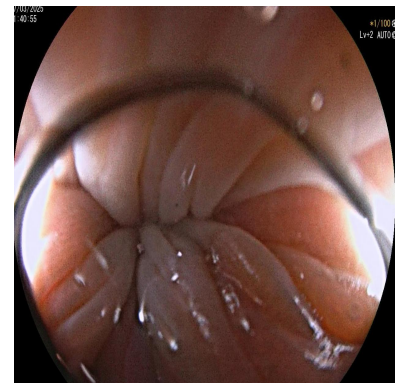

[8]Anal canal

Signature

นพ.ธิตวัฒน์ เพชรภักดิ์

นพ.ธิตวัฒน์ เพชรภักดิ์

Reported by EndoCAPTURE