



โรงพยาบาลวชิรรมารมี

HN : 0018276

AN :

1 หมู่ที่ 13 ตำบล บ้านนา อำเภอลำลูกกา จังหวัดปทุมธานี  
พิจิตร 66140

Name : นายกิตติ แดงอ่อน  
Age : 01-01-1966 ( 59 ปี )

Gender: Male  
Location :

โครงการคัดกรองมะเร็งลำไส้  
(Colonoscopy Screening)

Operation Date : 27-03-2568 12:41:25  
Treatment Coverage :

Screening Report (Colonoscopy)

ENDOSCOPIST

นพ.ประทีป จันทรสิงห์

ASSISTANTS

N/A

ATTENDENT

PATIENT IN: 12:41:25

OPERATION TIME : 12:41:25 - 12:48:23 ( 6 Minutes )

WITHDRAWAL TIME : - 12:48:23 (768 Minutes)

INSERTION TIME : 12:41:25 - 00000000 ( 761 Minutes )

PLACE : Station 1

ENDOSCOPE USED : medica SN 00000 [medica]

BRIEF HISTORY :

INDICATION :

ANESTHESIA : IV sedation

MEDICATION : N/A

BOWEL PREPARATION : Good swiff

TECHNIQUE : None

FINDINGS:

Anal canal: Normal

Rectum: Normal

Sigmoid Colon: Normal

Descending Colon: Normal

Splenic flexure: multiple diverticulum

Transverse Colon: multiple diverticulum

Hepatic flexure: multiple diverticulum

Ascending Colon: multiple diverticulum

Appendiceal Orifice: multiple diverticulum

Cecum: Normal

Terminal ileum: Normal

POST-DIAGNOSTIC

K573 Diverticulitis/Diverticulosis/Diverticulum

PROCEDURE

4523 Colonoscopy

COMPLICATION : None Complication

ESTIMATED BLOOD LOSS : N/A

BLOOD TRANSFUSION : N/A

PLAN : N/A



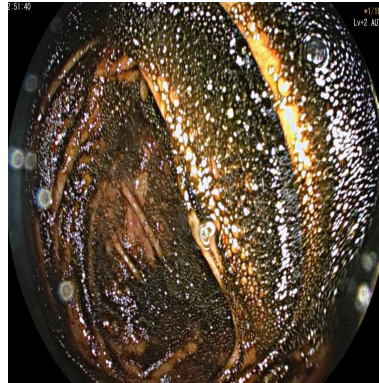

[1]



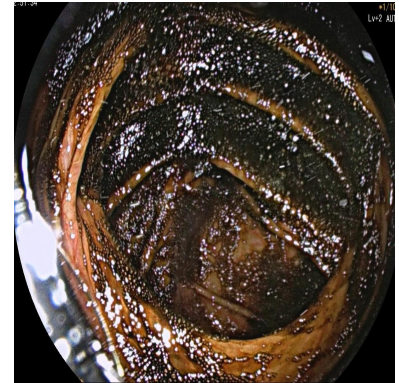

[2]



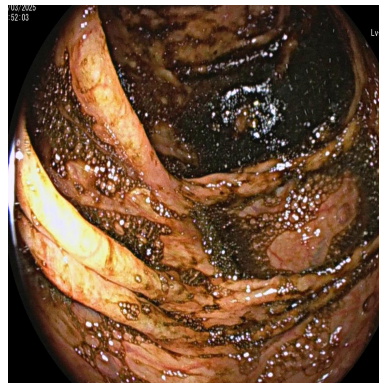

[3]



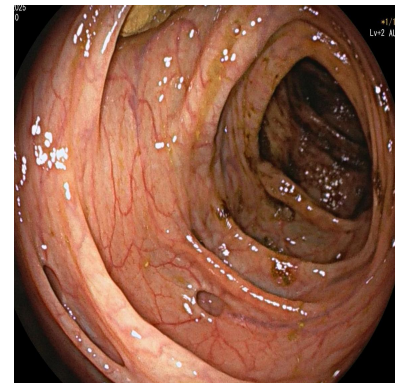

[4]



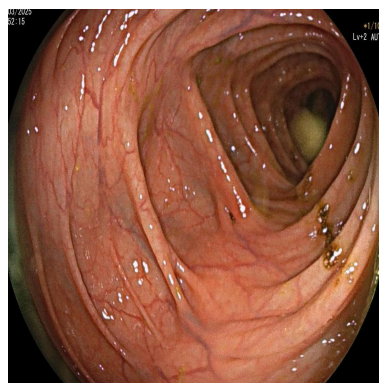

[5]



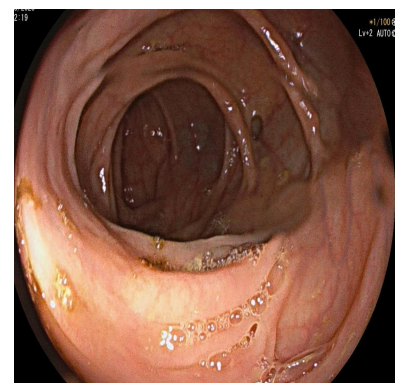

[6]



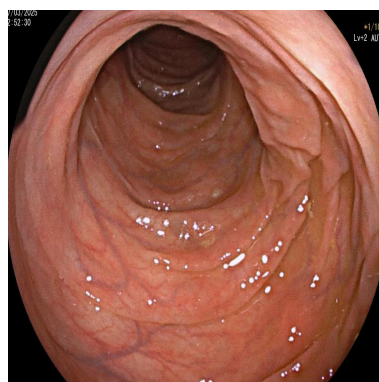

[7]



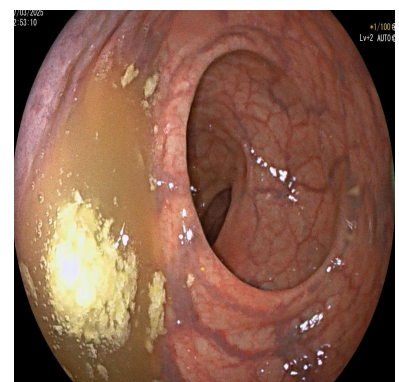

[8]

Signature

Sh Sh

นพ.ประทีป จันทรสิงห์

Reported by EndoCAPTURE