



โรงพยาบาลวชิรสารมี

HN : 0023001

AN :

1 หมู่ที่ 13 ตำบล บ้านนา อำเภอลำลูกกา จังหวัดปทุมธานี 11140

Name : นางสาวเพียร พันธ์

Gender: Female

Age : 01-01-1969 ( 56 ปี )

Location :

โครงการคัดกรองมะเร็งลำไส้

Operation Date : 27-03-2568 15:17:36

(Colonoscopy Screening)

Treatment Coverage :

Screening Report (Colonoscopy)

#### ENDOSCOPIST

นพ.ธิตวัฒน์ เพชร

#### ASSISTANTS

N/A

#### ATTENDENT

PATIENT IN: 15:17:36

OPERATION TIME : 15:17:36 - 15:36:40 ( 19 Minutes )

WITHDRAWAL TIME : - 15:36:40 (936 Minutes)

INSERTION TIME : 15:17:36 - 00000000 ( 917 Minutes )

PLACE :

ENDOSCOPE USED : medica SN 00000 [medica]

BRIEF HISTORY :

INDICATION : CRC screening

ANESTHESIA : IV sedation

MEDICATION : Dormicum

Propofol

Fentanyl

BOWEL PREPARATION : Good

TECHNIQUE : None

FINDINGS:

Anal canal:

Normal

Rectum:

Normal

Sigmoid Colon:

Normal

Descending Colon:

Normal

Splenic flexure:

Normal

Transverse Colon:

Normal

Hepatic flexure:

Normal

Ascending Colon:

few diverticulosis

Appendiceal Orifice:

Normal

Cecum:

Normal

Terminal ileum:

Normal

POST-DIAGNOSTIC

K573 Diverticulitis/Diverticulosis/Diverticulum

PROCEDURE

4523 Colonoscopy

COMPLICATION : None Complication

ESTIMATED BLOOD LOSS : N/A

BLOOD TRANSFUSION : N/A

PLAN : N/A



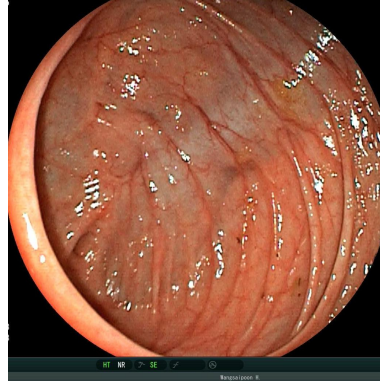

[1]Cecum



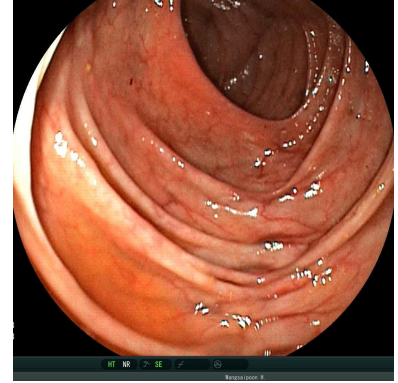

[2]Ascending Colon



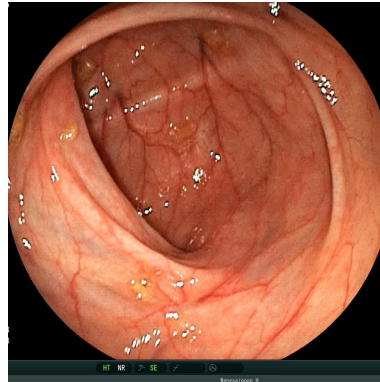

[3]Transverse Colon



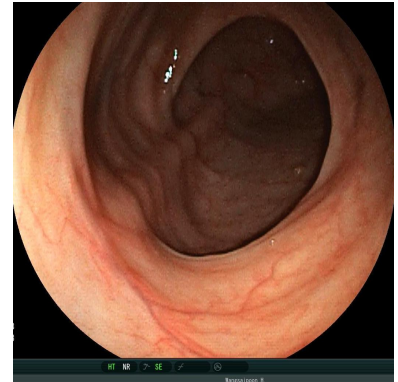

[4]Descending Colon



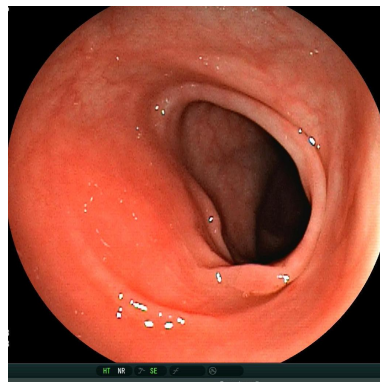

[5]Sigmoid Colon



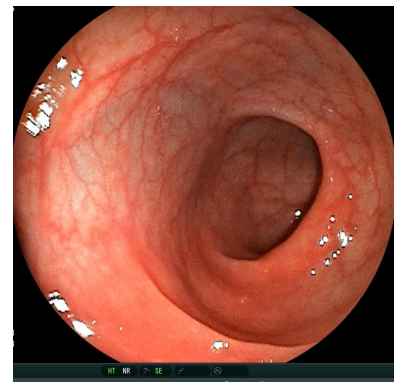

[6]Rectum



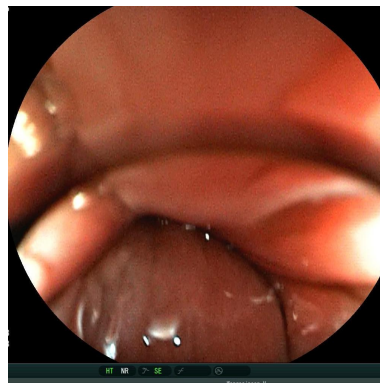

[7]Anal canal

Signature

นพ.ธิตวัฒน์ เพชร

นพ.ธิตวัฒน์ เพชร

Reported by EndoCAPTURE