



โรงพยาบาลวชิรสารนิ

HN : 0023001

AN :

1 หมู่ที่ 13 ตำบล บ้านนา อำเภอลำลูกกา
พิจิตร 66140

Name : นางสาวเพียร พันธ์

Age : 01-01-1969 (56 ปี)

Gender: Female

Location :

โครงการคัดกรองมะเร็งลำไส้

(Colonoscopy Screening)

Operation Date : 27-03-2568 15:17:36

Treatment Coverage :

Screening Report (Colonoscopy)

ENDOSCOPIST

นพ.ธิตวัฒน์ เพชร

ASSISTANTS

N/A

ATTENDENT

PATIENT IN: 15:17:36

OPERATION TIME : 15:17:36 - 15:36:40 (19 Minutes)

WITHDRAWAL TIME : - 15:36:40 (936 Minutes)

INSERTION TIME : 15:17:36 - 00000000 (917 Minutes)

PLACE :

ENDOSCOPE USED : medica SN 00000 [medica]

BRIEF HISTORY :

INDICATION : CRC screening

ANESTHESIA : IV sedation

MEDICATION : Dormicum

Propofol

Fentanyl

BOWEL PREPARATION : Good

TECHNIQUE : None

FINDINGS:

Anal canal: Normal

Rectum: Normal

Sigmoid Colon: Normal

Descending Colon: Normal

Splenic flexure: Normal

Transverse Colon: Normal

Hepatic flexure: Normal

Ascending Colon: few diverticulosis

Appendiceal Orifice: Normal

Cecum: Normal

Terminal ileum: Normal

POST-DIAGNOSTIC

K573 Diverticulitis/Diverticulosis/Diverticulum

PROCEDURE

4523 Colonoscopy

COMPLICATION : None Complication

ESTIMATED BLOOD LOSS : N/A

BLOOD TRANSFUSION : N/A

PLAN : N/A



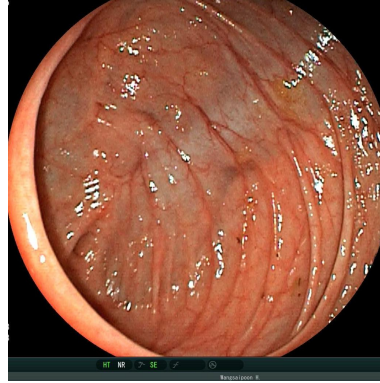

[1]Cecum



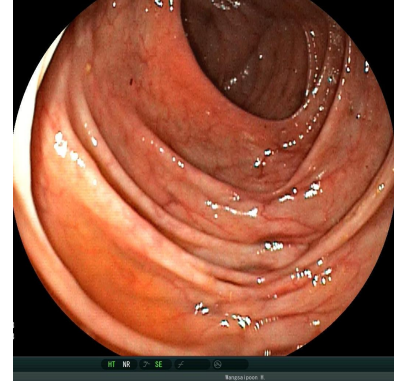

[2]Ascending Colon



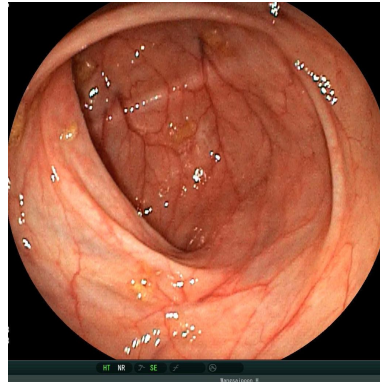

[3]Transverse Colon



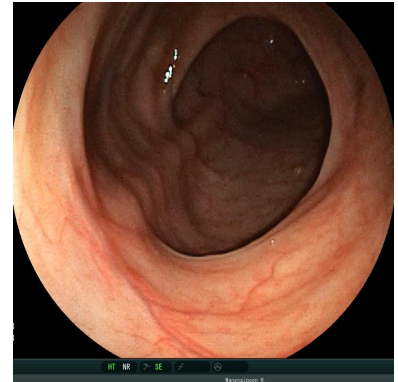

[4]Descending Colon



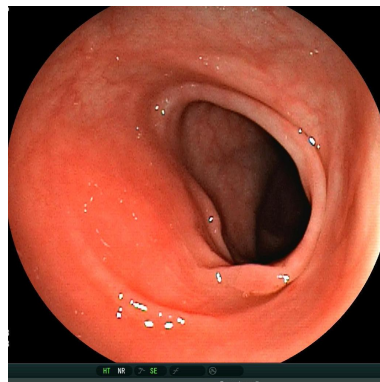

[5]Sigmoid Colon



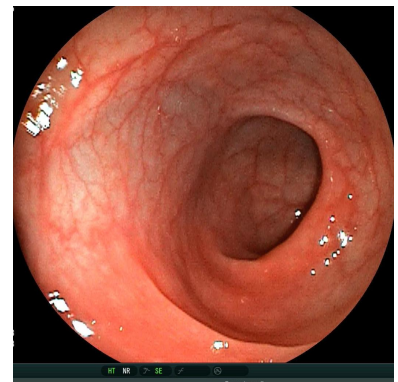

[6]Rectum



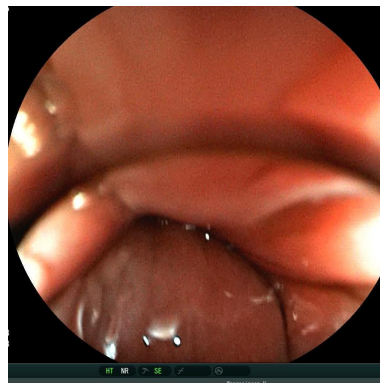

[7]Anal canal

Signature

นพ.ธิตวัฒน์ เพชร

นพ.ธิตวัฒน์ เพชร

Reported by EndoCAPTURE