



โรงพยาบาลวชิรสารมี

HN : 0024314

AN :

1 หมู่ที่ 13 ตำบล บ้านนา อำเภอลำลูกกา จังหวัดปทุมธานี 11140

Name : นางลำยอง ข้องชัย

Gender: Female

Age : 01-01-1955 (70 ปี)

Location :

โครงการคัดกรองมะเร็งลำไส้

Operation Date : 27-03-2568 14:55:37

(Colonoscopy Screening)

Treatment Coverage :

Screening Report (Colonoscopy)

ENDOSCOPIST

นพ.ร.วิน ชาญมนตรี

ASSISTANTS

N/A

ATTENDENT

PATIENT IN: 14:55:37

OPERATION TIME : 14:55:37 - 15:10:05 (14 Minutes)

WITHDRAWAL TIME : - 15:10:05 (910 Minutes)

INSERTION TIME : 14:55:37 - 00000000 (895 Minutes)

PLACE : Station02

ENDOSCOPE USED : medica SN 00000 [medica]

BRIEF HISTORY : FIT test positive

INDICATION : CRC screening

ANESTHESIA : IV sedation

MEDICATION : N/A

PRE-DIAGNOSTIC : FIT test positive

BOWEL PREPARATION : Poor

TECHNIQUE : None

FINDINGS:

Anal canal:	Normal
Rectum:	Normal
Sigmoid Colon:	Normal
Descending Colon:	Normal
Splenic flexure:	N/A
Transverse Colon:	N/A
Hepatic flexure:	N/A
Ascending Colon:	N/A
Appendiceal Orifice:	N/A
Cecum:	N/A
Terminal ileum:	N/A

POST-DIAGNOSTIC

PROCEDURE

4523 Colonoscopy

COMPLICATION : None Complication

ESTIMATED BLOOD LOSS : N/A

BLOOD TRANSFUSION : N/A

PLAN : N/A



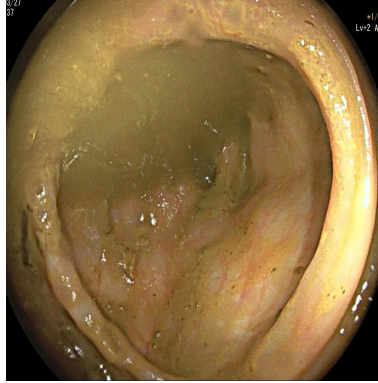

[1]Descending Colon



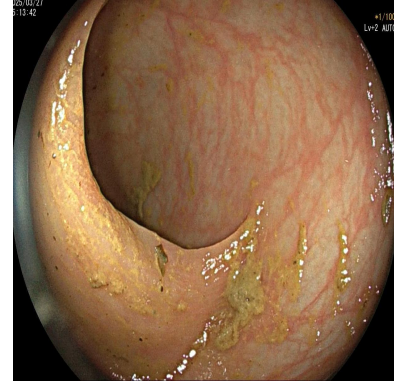

[2]Descending Colon



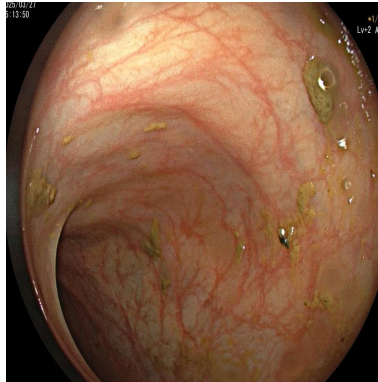

[3]Descending Colon



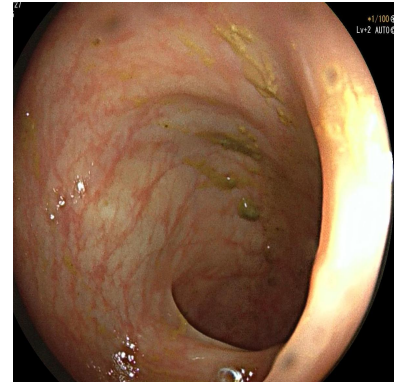

[4]Sigmoid Colon



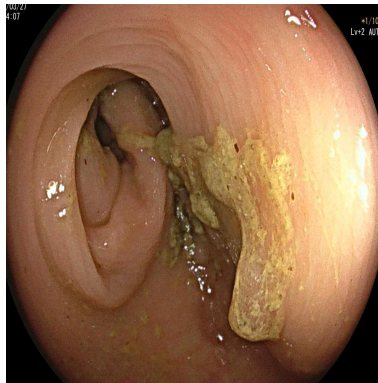

[5]Sigmoid Colon



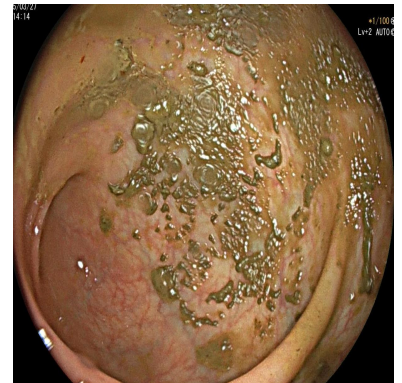

[6]Rectum



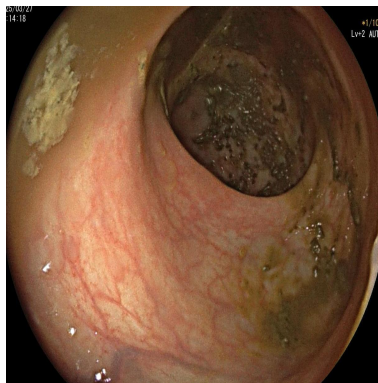

[7]Rectum

Signature

ร.วิน

นพ.ร.วิน ชาญมนตรี

Reported by EndoCAPTURE