



โรงพยาบาลวชิรรมารมี

HN : 0024995

AN :

1 หมู่ที่ 13 ตำบล บ้านนา อำเภอลำลูกกา จังหวัดปทุมธานี
พิจิตร 66140

Name : นายสมพงษ์ ผึ้งชู
Age : 01-01-1964 (61 ปี)

Gender: Male
Location :

โครงการคัดกรองมะเร็งลำไส้
(Colonoscopy Screening)

Operation Date : 27-03-2568 08:36:05
Treatment Coverage :

Screening Report (Colonoscopy)

ENDOSCOPIST

พญ.อิชฎาพร พานเทียน

ASSISTANTS

N/A

ATTENDENT

PATIENT IN: 08:36:05

OPERATION TIME : 08:36:05 - 09:22:33 (46 Minutes)

WITHDRAWAL TIME : - 09:22:33 (562 Minutes)

INSERTION TIME : 08:36:05 - 00000000 (516 Minutes)

PLACE : Station 1

ENDOSCOPE USED : medica SN 00000 [medica]

BRIEF HISTORY : FIT test +

INDICATION : CRC screening

ANESTHESIA : N/A

MEDICATION : Propofol 200 mg.
Dormicum 1.5 mg.
Pethidine 25 mg.

PRE-DIAGNOSTIC : FIT test +

BOWEL PREPARATION : Fair swift

TECHNIQUE : None

FINDINGS:

Anal canal:

Normal

Rectum:

upper rectum small
sessile polyp > hot snare
polypectomy

Sigmoid Colon:

Normal

Descending Colon:

Normal

Splenic flexure:

Normal

Transverse Colon:

Normal

Hepatic flexure:

Normal

Ascending Colon:

Normal

Appendiceal Orifice:

Normal

Cecum:

Normal

Terminal ileum:

N/A

POST-DIAGNOSTIC

upper rectal polyp

PROCEDURE

4542 Polypectomy

SPECIMEN : upper rectum polyp 1 Bottle

COMPLICATION : No Immediate Complication

ESTIMATED BLOOD LOSS : N/A

BLOOD TRANSFUSION : N/A

PLAN : N/A



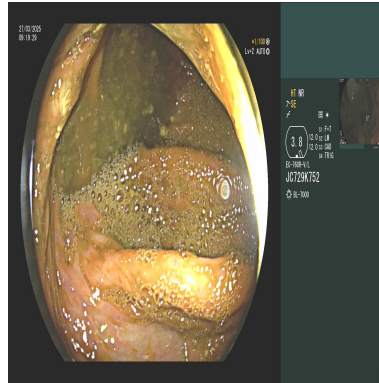

[1]Cecum



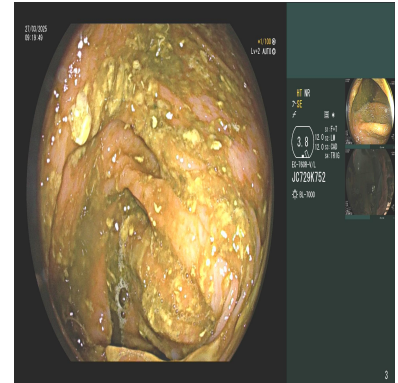

[2]Ascending Colon



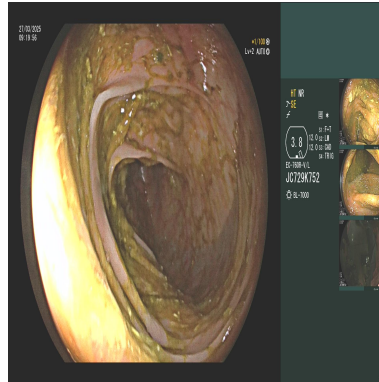

[3]Transverse Colon



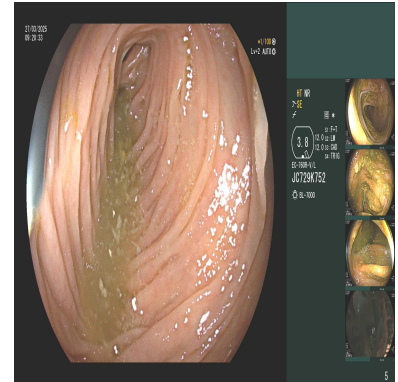

[4]Transverse Colon



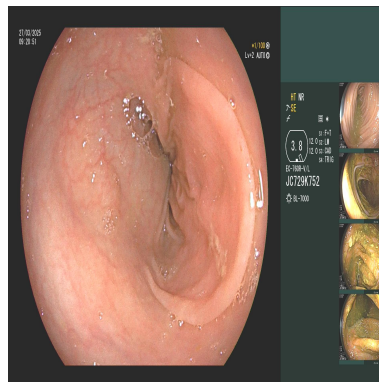

[5]Descending Colon



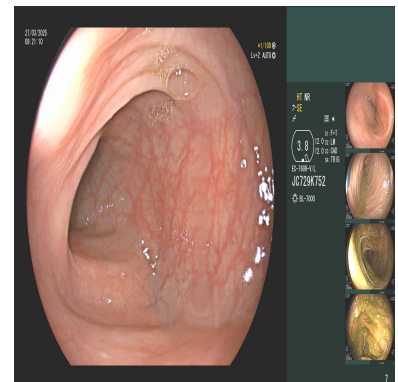

[6]Sigmoid Colon



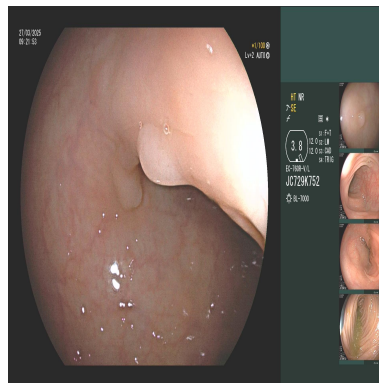

[7]Rectum



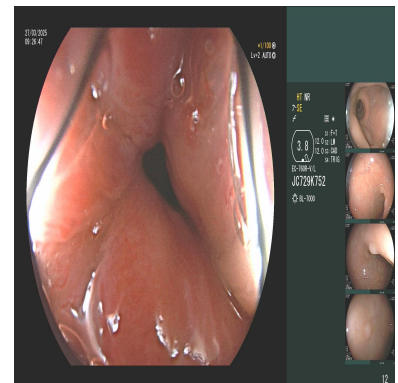

[8]Anal canal

Signature _____ พญ.อิชฎาพร พานเทียน

Reported by EndoCAPTURE