



โรงพยาบาลวชิรรมารมี

HN : 0024995

AN :

1 หมู่ที่ 13 ตำบล บ้านนา อำเภอสรรคบุรี  
พิจิตร 66140

Name : นายสมพงษ์ ผึ้งชู  
Age : 01-01-1964 ( 61 ปี )

Gender: Male  
Location :

โครงการคัดกรองมะเร็งลำไส้  
(Colonoscopy Screening)

Operation Date : 27-03-2568 08:36:05  
Treatment Coverage :

Screening Report (Colonoscopy)

ENDOSCOPIST

พญ.อิชฎาพร พานเทียน

ASSISTANTS

N/A

ATTENDENT

PATIENT IN: 08:36:05

OPERATION TIME : 08:36:05 - 09:22:33 ( 46 Minutes )

WITHDRAWAL TIME : - 09:22:33 (562 Minutes)

INSERTION TIME : 08:36:05 - 00000000 ( 516 Minutes )

PLACE : Station 1

ENDOSCOPE USED : medica SN 00000 [medica]

BRIEF HISTORY : FIT test +

INDICATION : CRC screening

ANESTHESIA : N/A

MEDICATION : Propofol 200 mg.  
Dormicum 1.5 mg.  
Pethidine 25 mg.

PRE-DIAGNOSTIC : FIT test +

BOWEL PREPARATION : Fair swift

TECHNIQUE : None

FINDINGS:

|                      |                                                          |
|----------------------|----------------------------------------------------------|
| Anal canal:          | Normal                                                   |
| Rectum:              | upper rectum small sessile polyp > hot snare polypectomy |
| Sigmoid Colon:       | Normal                                                   |
| Descending Colon:    | Normal                                                   |
| Splenic flexure:     | Normal                                                   |
| Transverse Colon:    | Normal                                                   |
| Hepatic flexure:     | Normal                                                   |
| Ascending Colon:     | Normal                                                   |
| Appendiceal Orifice: | Normal                                                   |
| Cecum:               | Normal                                                   |
| Terminal ileum:      | N/A                                                      |

POST-DIAGNOSTIC

upper rectal polyp

PROCEDURE

4542 Polypectomy

SPECIMEN : upper rectum polyp 1 Bottle

COMPLICATION : No Immediate Complication

ESTIMATED BLOOD LOSS : N/A

BLOOD TRANSFUSION : N/A

PLAN : N/A



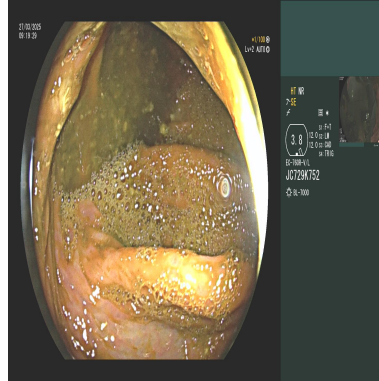

[1]Cecum



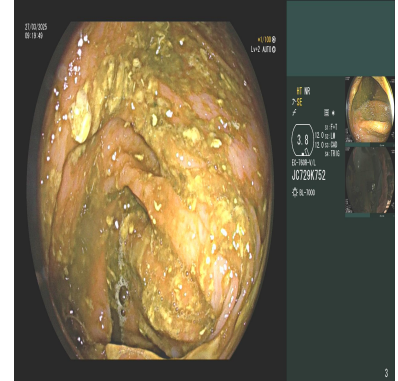

[2]Ascending Colon



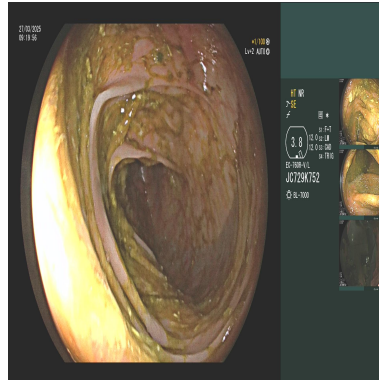

[3]Transverse Colon



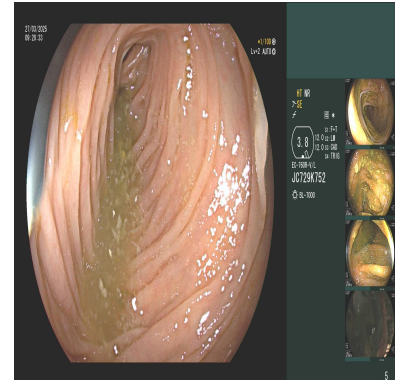

[4]Transverse Colon



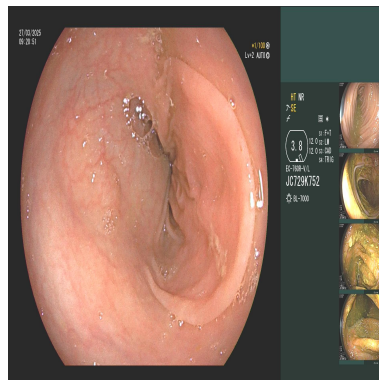

[5]Descending Colon



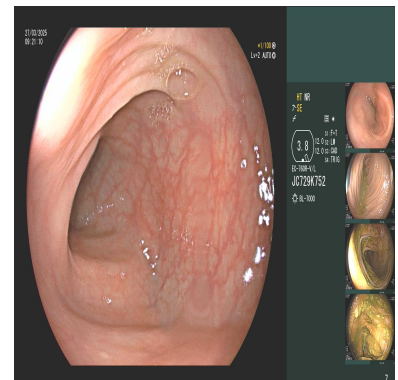

[6]Sigmoid Colon



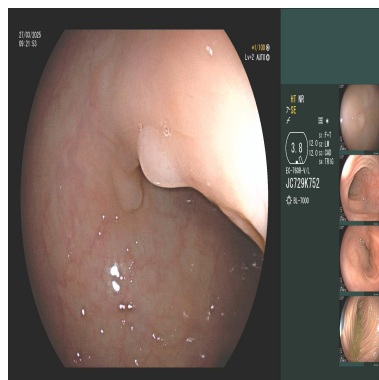

[7]Rectum



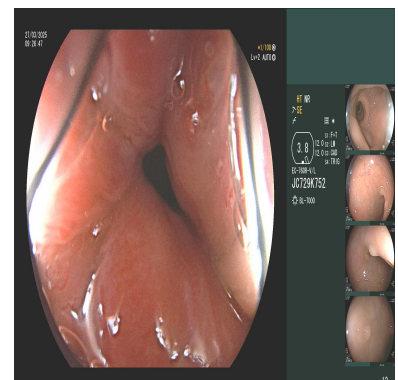

[8]Anal canal

Signature \_\_\_\_\_ พญ.อิชฎาพร พานเทียน

Reported by EndoCAPTURE