



โรงพยาบาลวชิรรมารมี

HN : 0025289

AN :

1 หมู่ที่ 13 ตำบล บ้านนา อำเภอลำลูกกา จังหวัดปทุมธานี
พ.จ.ร. 66140

Name : นายสมาน สร้อยทิพย์
Age : 01-01-1960 (65 ปี)

Gender: Male
Location :

โครงการคัดกรองมะเร็งลำไส้
(Colonoscopy Screening)

Operation Date : 27-03-2568 09:39:24
Treatment Coverage :

Screening Report (Colonoscopy)

ENDOSCOPIST

พญ.อิชฎาพร พานเทียน

ASSISTANTS

N/A

ATTENDENT

PATIENT IN: 09:39:24

OPERATION TIME : 09:39:24 - 10:01:44 (22 Minutes)

WITHDRAWAL TIME : - 10:01:44 (601 Minutes)

INSERTION TIME : 09:39:24 - 00000000 (579 Minutes)

PLACE : Station02

ENDOSCOPE USED : medica SN 00000 [medica]

BRIEF HISTORY : FIT test +

INDICATION : CRC screening

ANESTHESIA : IV sedation

MEDICATION : Propofol 80 mg.

Dormicum 1 mg.

Pethidine 25 mg.

PRE-DIAGNOSTIC : FIT test +

BOWEL PREPARATION : Good swiff

TECHNIQUE : None

FINDINGS:

Anal canal: Normal

Rectum: Normal

Sigmoid Colon: Polyp 0.6 cm >EMR

Descending Colon: Normal

Splenic flexure: Polyp 0.6 cm >EMR

Transverse Colon: Normal

Hepatic flexure: Normal

Ascending Colon: Polyp 0.5 cm >hot snare polypectomy

Appendiceal Orifice: Polyp 0.4 cm >hot snare polypectomy

Cecum: Normal

Terminal ileum: Normal

POST-DIAGNOSTIC

K635 Colonic polyp

PROCEDURE

4542 Polypectomy

4543 Adrenalin injection

4836 EMR

SPECIMEN : Colonic polyp 4 Bottle

COMPLICATION : No Immediate Complication

ESTIMATED BLOOD LOSS : N/A

BLOOD TRANSFUSION : N/A

PLAN : N/A



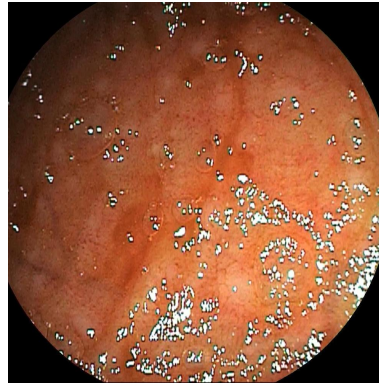

[1]Terminal ileum



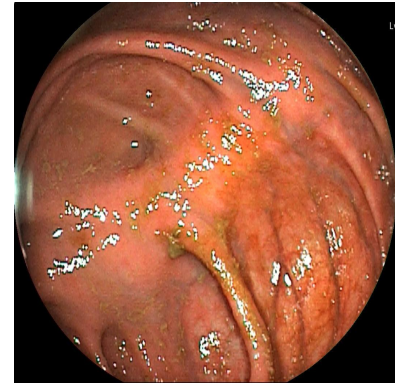

[2]Cecum



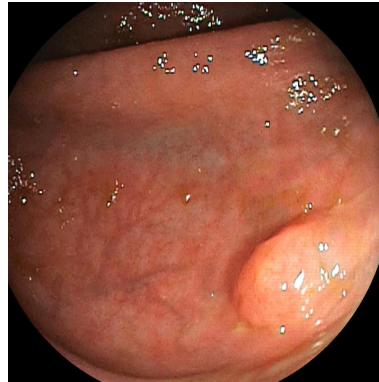

[3]Ascending Colon



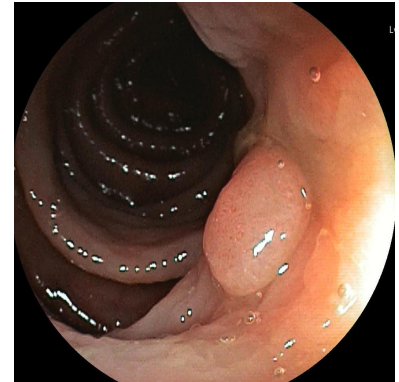

[4]Transverse Colon



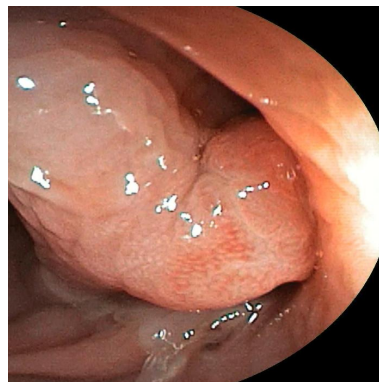

[5]Splenic flexure



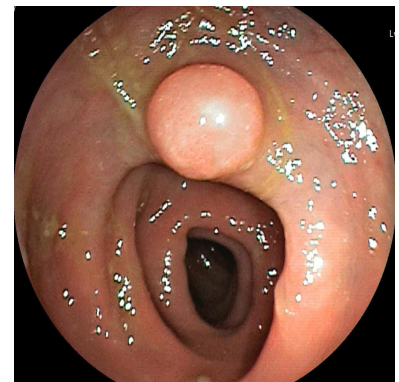

[6]Sigmoid Colon



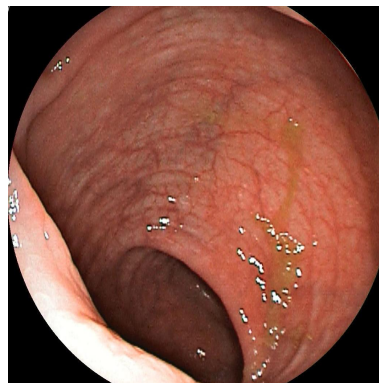

[7]Rectum



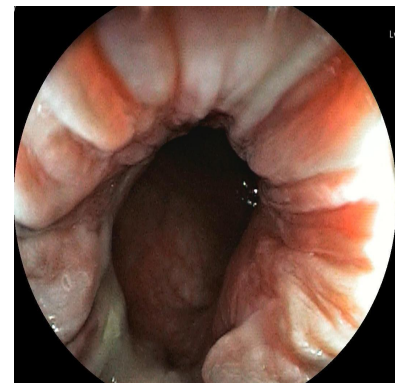

[8]Anal canal

Signature

พญ.อิชฎาพร พานเทียน

Reported by EndoCAPTURE